7/28/24, 2:56 PM Print Images

## Texas Institute of Orthopedic Surgery and Sports Med

Patient Sex:M

Patient DOB:04/09/1973









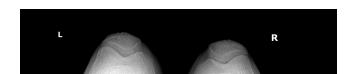

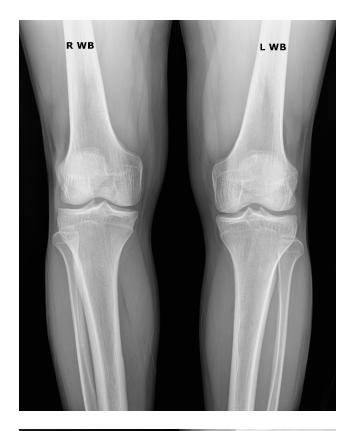

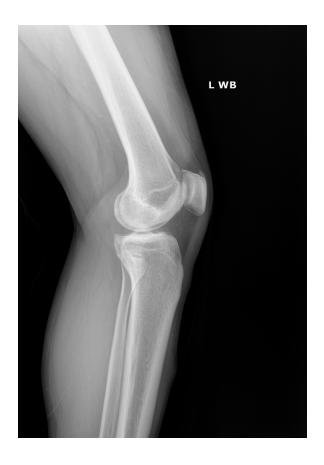

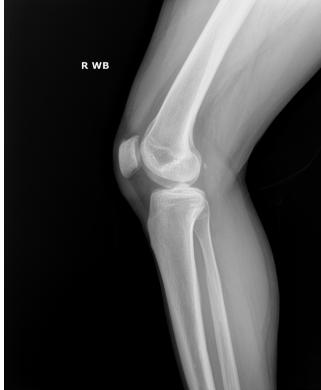

about:blank 1/1