Chest X-Ray Report

Generated on: 2025-02-26 10:32:55



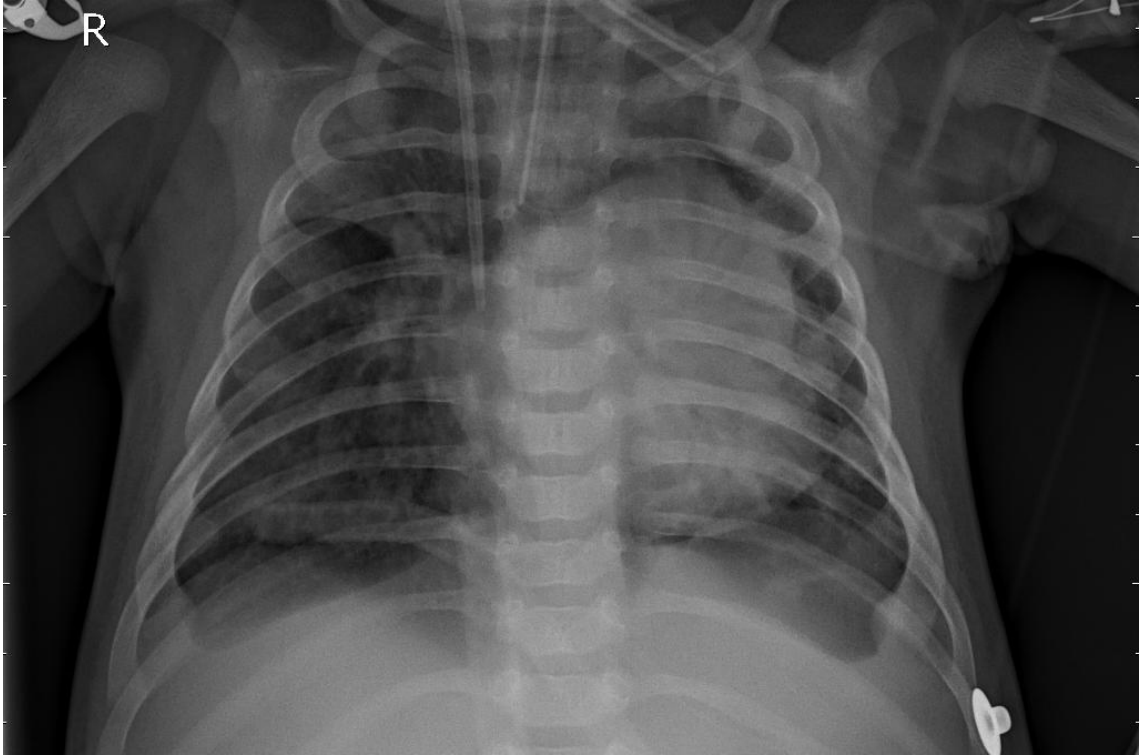

Findings:

Clear lung fields bilaterally. Normal cardiomediastinal silhouette. No acute osseous abnormalities.

Confidence Level: 57.1% (Low confidence - recommend radiologist review)

Primary Condition: Normal

Confidence Level: 57.1%