Chest X-Ray Report

Generated on: 2025-02-26 10:33:14



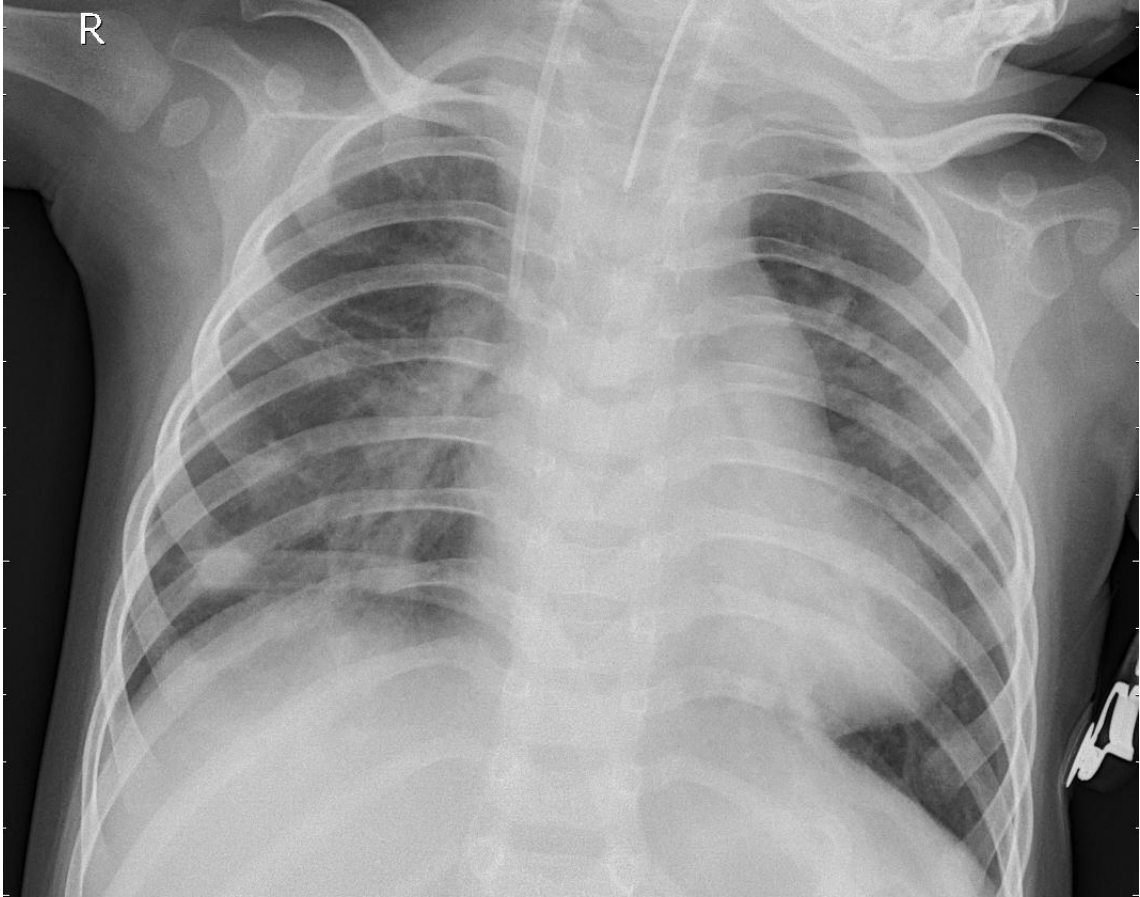

Findings:

Chest x-ray reveals moderate consolidation in the left upper lobe, consistent with pneumonia. Heart size is normal.

Small pleural effusion may be present.

RECOMMENDATIONS:

1. Clinical correlation with patient's symptoms.
2. Follow-up imaging after treatment to ensure resolution.

Confidence Level: 52.2% (Low confidence - recommend radiologist review)

Primary Condition: Pneumonia

Confidence Level: 52.2%