Chest X-Ray Report

Generated on: 2025-02-26 14:17:47



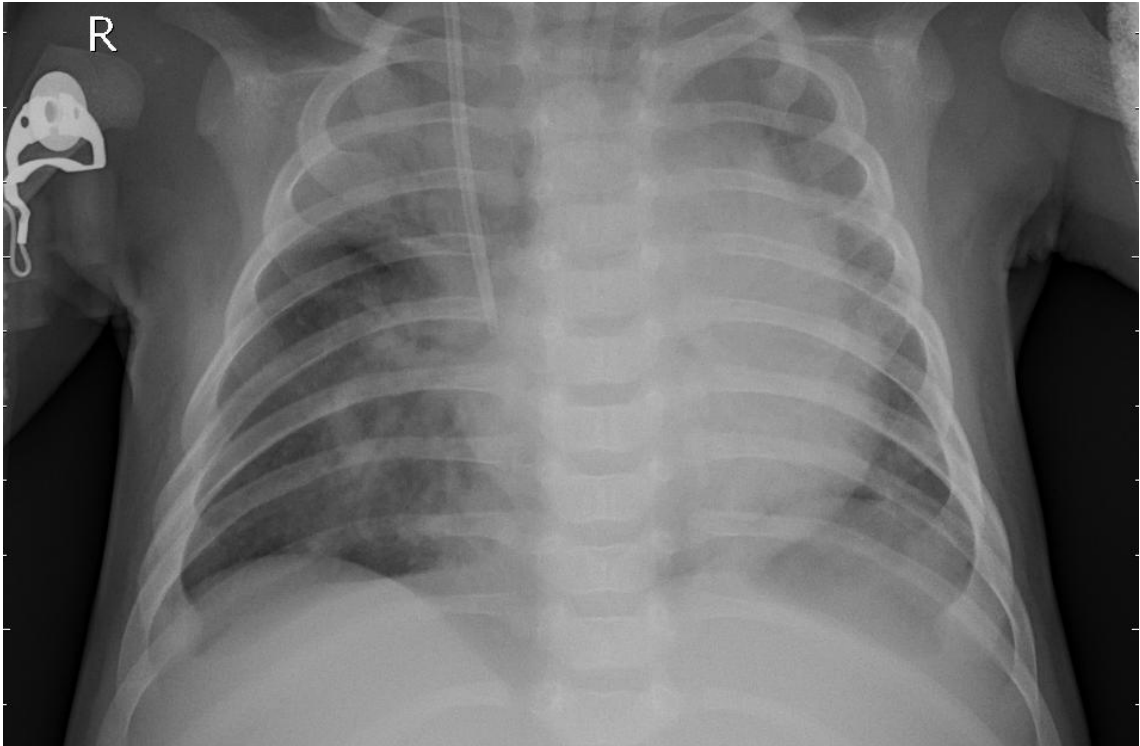

Findings:

Chest x-ray reveals moderate infiltrates in multiple lobes, consistent with pneumonia. Heart size is normal. Small pleural effusion may be present.

RECOMMENDATIONS:

1. Clinical correlation with patient's symptoms.
2. Follow-up imaging after treatment to ensure resolution.

Confidence Level: 56.2% (Low confidence - recommend radiologist review)

Primary Condition: Pneumonia

Confidence Level: 56.2%