# Chest X-Ray Report

Generated on: 2025-02-26 14:17:56



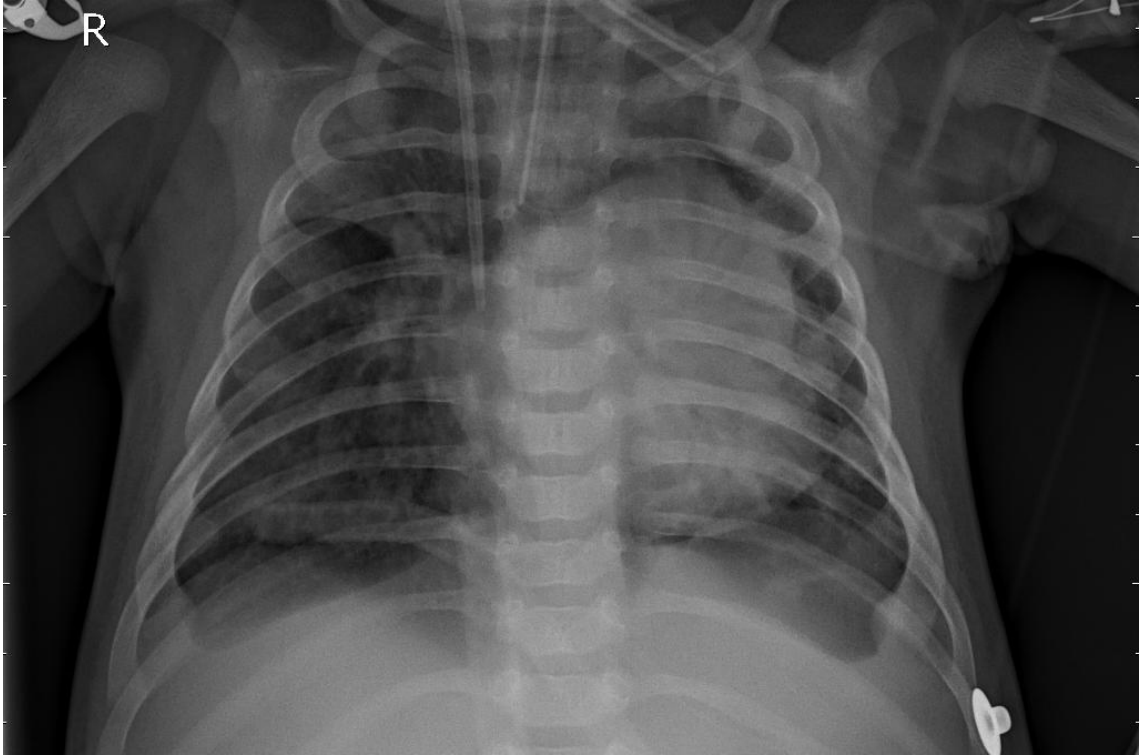

**Findings:**

Chest x-ray reveals significant patchy opacities in multiple lobes, consistent with pneumonia. Consider follow-up chest CT if clinically indicated. Monitor for pleural effusions.

**RECOMMENDATIONS:**

1. Clinical correlation with patient's symptoms.
2. Follow-up imaging after treatment to ensure resolution.
3. Consider chest CT for better characterization of the findings.

Confidence Level: 58.2% (Low confidence - recommend radiologist review)

**Primary Condition: Pneumonia**

**Confidence Level: 58.2%**