

Chest X-Ray Report

Patient Information:

Name:

ID:

Age:

Gender:

Exam Date:



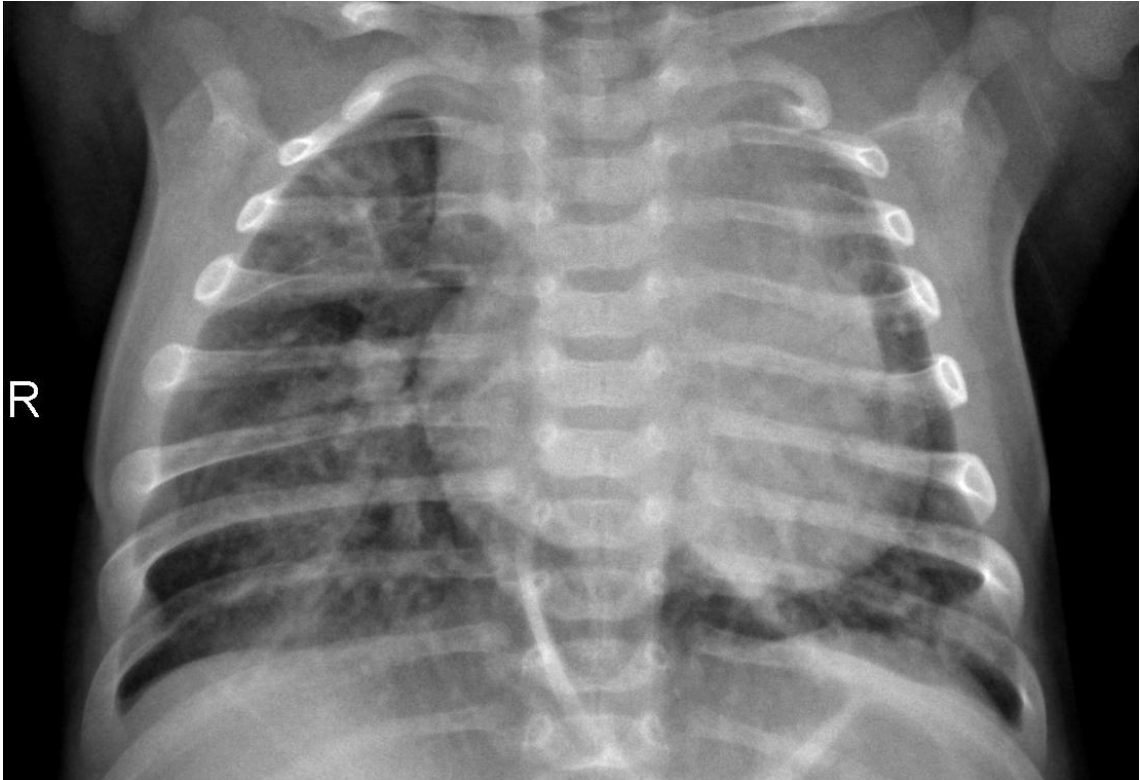

Findings:

Normal chest radiograph. Lungs are clear without focal consolidation. Cardiac silhouette is normal. Osseous structures are intact.

Confidence Level: 54.7% (Low confidence - recommend radiologist review)

Primary Condition: Normal

Confidence Level: 54.7%