

# Chest X-Ray Report

**Patient Information:**

Name: ganesha

ID: 1234

Age: 25

Gender: M

Exam Date: 2025-02-26

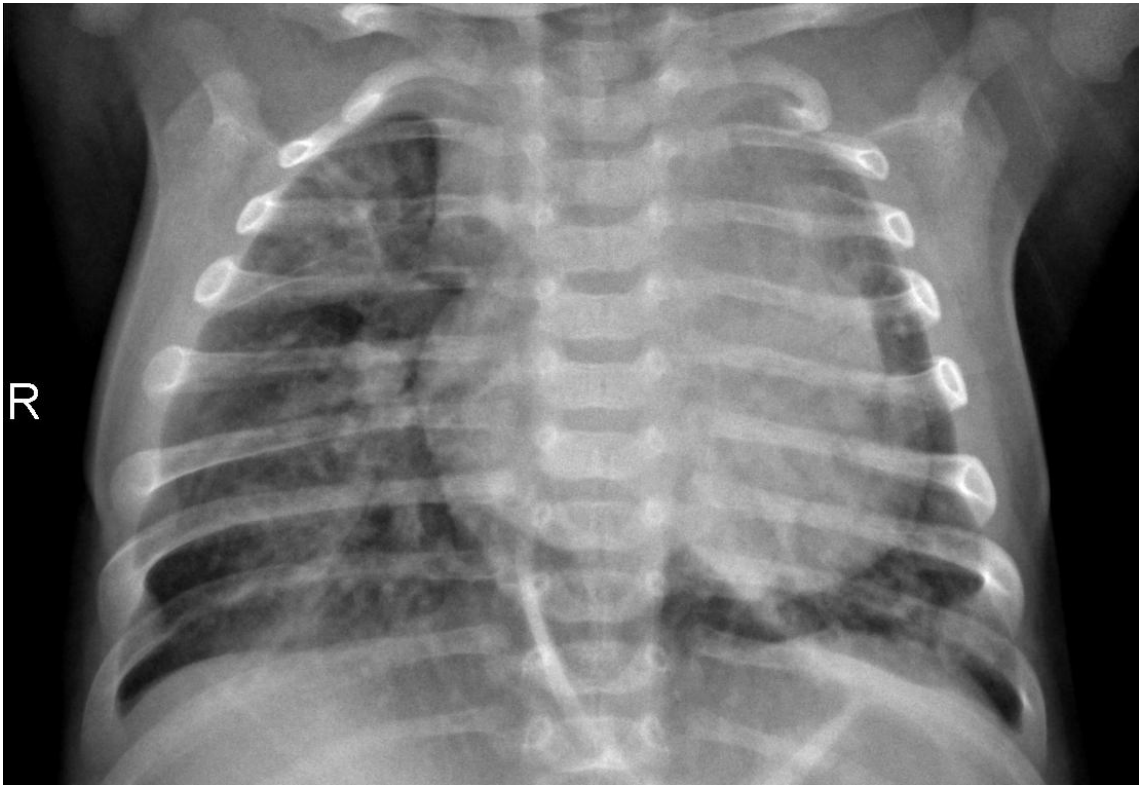

**Findings:**

Lungs are clear and well-expanded. Heart size and mediastinal contours are within normal limits. No pleural effusions or pneumothorax.

Confidence Level: 50.4% (Low confidence - recommend radiologist review)

**Primary Condition: Normal**

**Confidence Level: 50.4%**