

Chest X-Ray Report

Patient Information:

Name: Iaxmi

ID: 5545

Age: 26

Gender: M

Exam Date: 2025-02-26



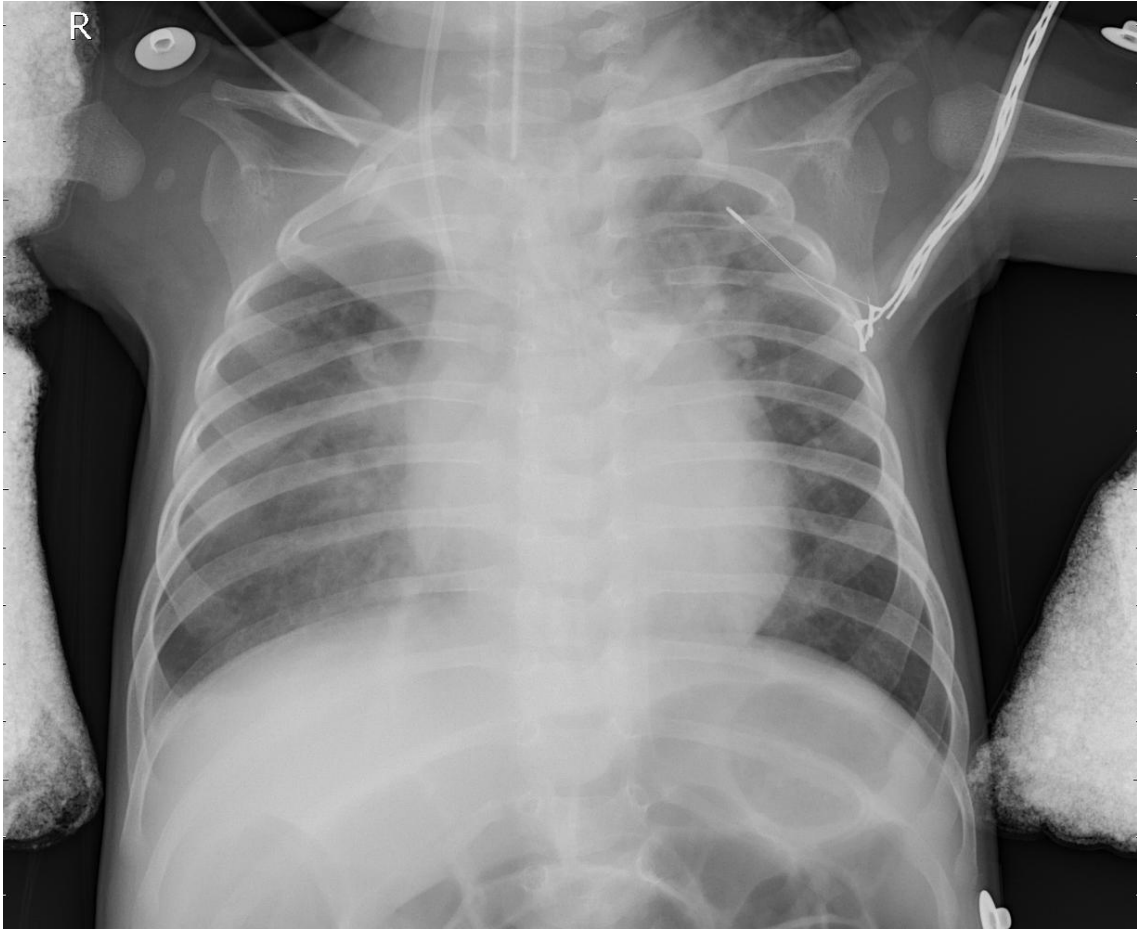

Findings:

Chest x-ray reveals moderate patchy opacities in multiple lobes, consistent with pneumonia. Heart size is normal. Small pleural effusion may be present.

RECOMMENDATIONS:

1. Clinical correlation with patient's symptoms.
2. Follow-up imaging after treatment to ensure resolution.

Confidence Level: 51.8% (Low confidence - recommend radiologist review)

Primary Condition: Pneumonia

Confidence Level: 51.8%