

Chest X-Ray Report

Patient Information:

Name: oman

ID: 5656

Age: 26

Gender: M

Exam Date: 2025-02-26



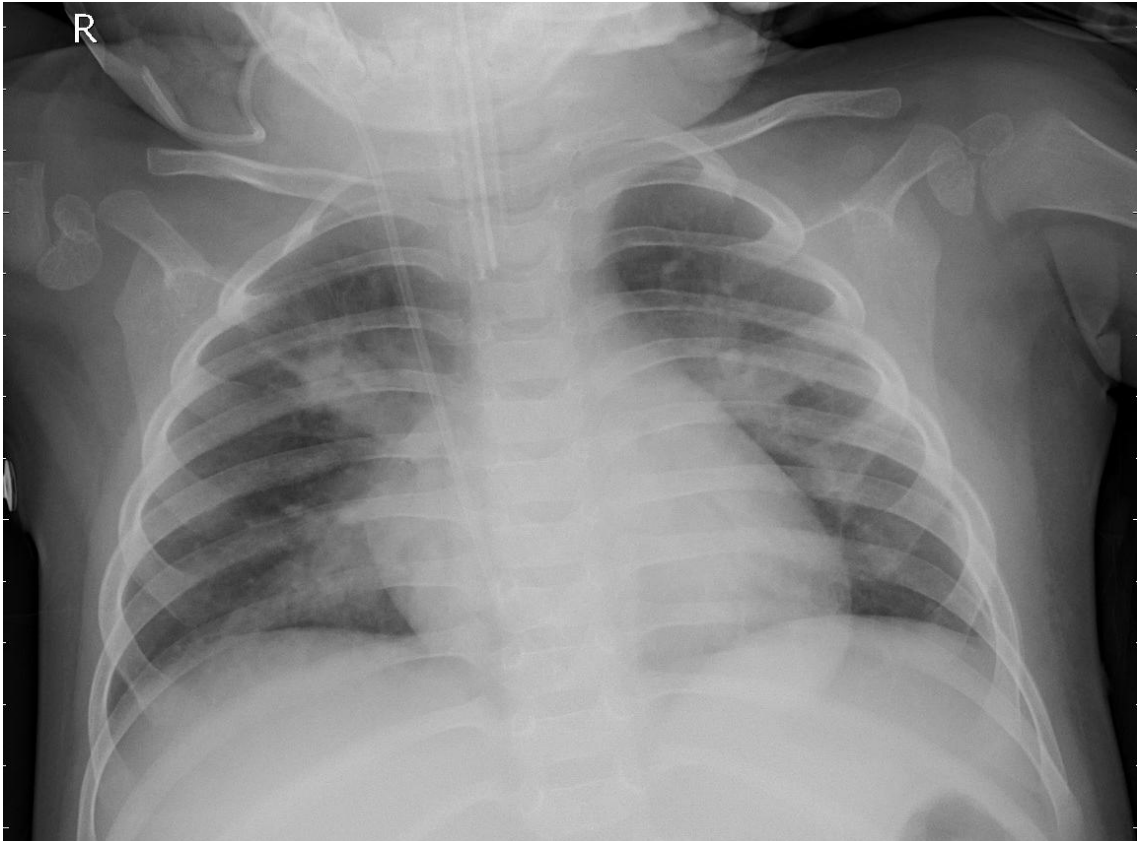

Findings:

Chest x-ray reveals mild infiltrates in both lower lobes, consistent with pneumonia. Heart size is normal. No pleural effusions.

RECOMMENDATIONS:

1. Clinical correlation with patient's symptoms.
2. Follow-up imaging after treatment to ensure resolution.

Confidence Level: 51.7% (Low confidence - recommend radiologist review)

Primary Condition: Pneumonia

Confidence Level: 51.7%