

## TEST INFORMATION

Slide Id:

SIG0093

Test Date/Time:

05-Feb-2025, 03:38 PM (IST)

Submitted by:

Chiduuu

Description:

Approved by:

manju

Approved At:

07-Feb-2025, 02:50 PM (IST)

## WBC differential count

Name	Result	Unit
WBC		
Neutrophils	53.7	%
• Band Forms	-	%
• Hypersegmented	-	%
• Neutrophils with Toxic Granules	-	%
Lymphocytes	31.5	%
• Reactive	-	%
• Large Granular Lymphocytes	-	%
Eosinophils	7.4	%
Monocytes	6.5	%
Basophils	-	%
Atypical Cells/Blasts	-	%
• Atypical Cells	-	%

Name	Result	Unit
• Lymphoid Blasts	-	%
• Myeloid Blasts	-	%
Immature Granulocytes	0.9	%
• Promyelocytes	-	%
• Myelocytes	-	%
• Metamyelocytes	0.9	%
Immature Eosinophils	-	%
Immature Basophils	-	%
Promonocytes	-	%
Prolymphocytes	-	%
Hairy Cells	-	%
Sezary Cells	-	%
Plasma Cells	-	%
Others	-	%
Non WBC		
NRBC	4.6	%
Smudge Cells	-	%

## RBC grade

Name	Grade
Size	
Microcytes	1
Macrocytes	1
Anisocytosis	2
Shape	
Ovalocytes	2
Elliptocytes	1
Teardrop Cells	1
Fragmented Cells	3
Target Cells	1
Echinocytes	1
Poikilocytosis	2
Color	
Hypochromic Cells	0
Polychromatic Cells	0

## Platelet

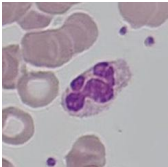
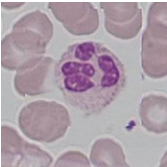
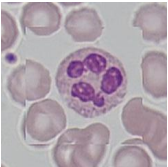
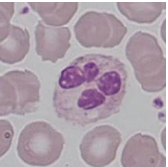
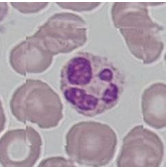
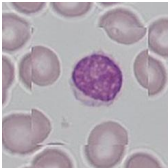
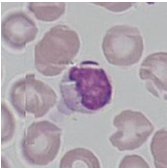
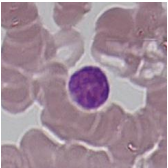
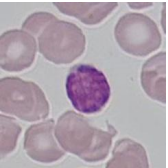
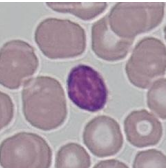
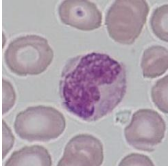
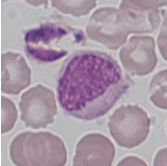
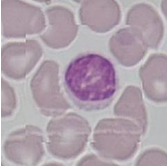
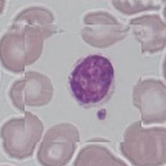

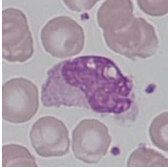
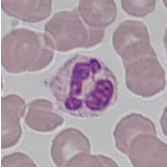
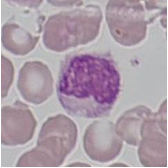
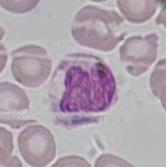
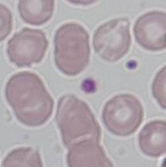
Name	Result
Platelet count (x 10 <sup>9</sup> /L)	120
Large Platelets	Detected
Platelet Clumps	Detected

Peripheral Smear Report

Name	Impression	Method
WBC Morphology	drtfyguhijo	Image Analysis
Hemoparasite	drtfyguhijo	Image Analysis
Impression	drtfyguhijo	Image Analysis

Supporting Images

White Blood Cells

Neutrophils					
Lymphocytes					
Eosinophils					
Monocytes					

----- End of the Report

-----