

TEST INFORMATION

Slide Id:

uurerd

Test Date/Time:

05-Feb-2025, 05:01 PM (IST)

Submitted by:

Chiduuu

Description:

Approved by:

manju

Approved At:

06-Feb-2025, 05:07 PM (IST)

WBC differential count

Name	Result	Unit
WBC		
Neutrophils	26.2	%
• Band Forms	-	%
• Hypersegmented	-	%
• Neutrophils with Toxic Granules	-	%
Lymphocytes	15.5	%
• Reactive	-	%
• Large Granular Lymphocytes	-	%
Eosinophils	3.6	%
Monocytes	29.8	%
Basophils	-	%
Atypical Cells/Blasts	25.0	%
• Atypical Cells	-	%

Name	Result	Unit
• Lymphoid Blasts	-	%
• Myeloid Blasts	-	%
Immature Granulocytes	-	%
• Promyelocytes	-	%
• Myelocytes	-	%
• Metamyelocytes	-	%
Immature Eosinophils	-	%
Immature Basophils	-	%
Promonocytes	-	%
Prolymphocytes	-	%
Hairy Cells	-	%
Sezary Cells	-	%
Plasma Cells	-	%
Others	-	%
Non WBC		
NRBC	-	%
Smudge Cells	-	%

RBC grade

Name	Grade
Size	
Microcytes	1
Macrocytes	1
Anisocytosis	2
Shape	
Ovalocytes	2
Elliptocytes	1
Teardrop Cells	1
Fragmented Cells	3
Target Cells	1
Echinocytes	2
Poikilocytosis	2
Color	
Hypochromic Cells	0
Polychromatic Cells	0

Platelet

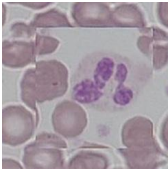
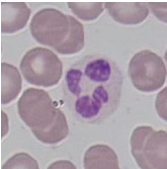
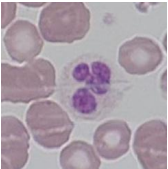
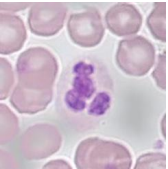
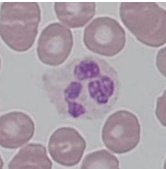
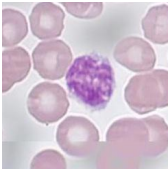
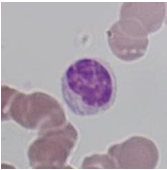
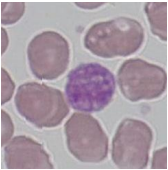
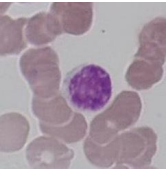
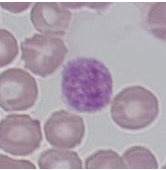
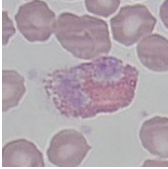
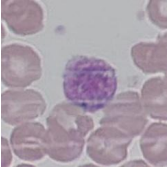
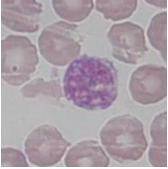
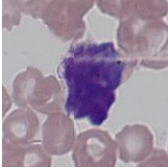
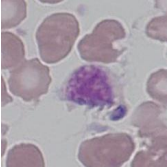
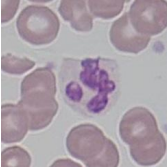
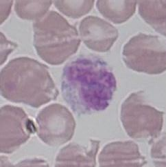
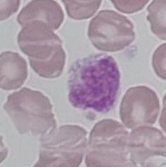
Name	Result
Platelet count (x 10 ⁹ /L)	179
Large Platelets	Detected
Platelet Clumps	Not Detected

Peripheral Smear Report

Name	Impression	Method
WBC Morphology	drtfyguhijo	Image Analysis
Hemoparasite	drtfyguhijo	Image Analysis
Impression	drtfyguhijo	Image Analysis

Supporting Images

White Blood Cells

Neutrophils					
Lymphocytes					
Eosinophils					
Monocytes					

Atypical Cells/
Blasts



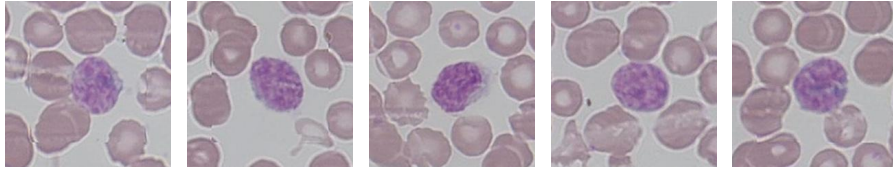

----- End of the Report -----