

# Syamala Hospitals

Committed To Health Care Since : 1986



AN ISO 9001 : 2015 CERTIFIED HOSPITAL

K.SWAROOPA RANI  
OP2025010626  
UH202500024972  
PRODHUTURU  
DR.BODEPUDI SAILAJA MBBS. D.G.O  
9679  
DEPT.OF OBG & INFERTILITY

w/o venkateshwarlu

AGE/SEX : 45 Years / Female  
CONS DATE : 06/01/2025 11:25:16  
BILL NO : 57141  
MOBILE NO : 9618810868  
PAID AMOUNT : 300.00  
TOKEN NO : 47



No H/o  
H/o DM  
Asthma  
Myroid

H/o - Early cycles Since 24YS  
3d / 15-22 days.  
@ flow.  
- no dysmenorrhea.

IMP - 18/12/24  
MH - Regular pads  
3d / 30d  
@ flow  
- no dysm

Cl - polyuria since 3 months

2 stress incontinence

OH - P<sub>2</sub> (2<sup>nd</sup> trimester)  
at Andhra Jyoti

A&V

PC - 2.92 late

Committed To Health Care Since : 1986

CRP - Hb - 9.5 g/dl BP - 110/70 mmHg

WBC - 5500 - Teep @

RBS - 90 mg/dl. HIL - mto

ERT - 1.69 ~ wt - 60 kgs.

USG - pelvis (NS)

PLA: Soft

PLS: 4 @

(to also see)

Multiple fibroids uterus. Vagina @  
Pl: UT Bulky

Post. Prn (u. or 3.9 cu) RUI @

(1.6 x 1.6 cu).

2-3 seedling fibroids

left ov. @ 1st ov. not imaged.

CT - 7.6 mm

LCB - 254YS  
Sterilized.  
Breast: NAD/soft

1. Tal. Ciplox 500 (14)
2. Citral UTI sachet 1 sachet water (5)
3. Cap. Azith (20)
4. Tal. Subex XT (20)
5. Tal. folinal plus (20)
6. Tal. utpan L (10)

DR.BODEPUDI SAILAJA MBBS. D.G.O  
DEPT.OF OBG & INFERTILITY



Registration No : 39017  
 Patient Name : Mrs.K.SWAROOPA RANI  
 Age : 45 Years  
 Sex : Female  
 ADDRESS : PRODHUTURU  
 OP NO : OP2025010626  
 Cons.Doctor : DR.BODEPUDI SAILAJA

UHID : UH202500024972  
 Registered On : 06-01-2025 15:43:16  
 Reported On : 06/01/2025 17:06:11

## HEMATOLOGY

PARAMETER	RESULT	UNITS	REFERENCE RANGE
P (Complete Blood Picture)			
Hemoglobin	: 9.5	gm%	M : 12.5 - 16.0 gm% F : 11.5 - 14.5
Red Erythrocyte Count (RBC)	: 3.9	Millions/cumm	3.9 - 6.5 mill/cmm
Total Leucocyte Count (WBC)	: 5,500	/cumm	4,000 - 11,000
Platelet Count	: 2.97	Lakhs/cumm	1.5 - 4.0 L/cumm
DIFFERENTIAL COUNT			
Neutrophils	: 57	%	40 - 75%
Lymphocytes	: 37	%	20 - 45 %
Monocytes	: 02	%	02 - 06 %
Eosinophils	: 04	%	01 - 06 %
Basophils	: 00	%	0 - 02 %
BONE MARROW EXAMINATION			
Cell Morphology	: Normocytic / Normochromic		
Platelet Morphology	: Adequate		
Urea	: ..	mm/hr	0 - 13
Creatinine	: ..	mm/hr	
Clotting Time	: ..	Minutes	up to 6 Minutes

----- End of report -----

LAB INCHARGE

# SYAMALA HOSPITALS

OPP ZP , WYRA ROAD , KHAMMAM , TELANGANA - 507001.  
MOBILE - 09908766077

Patient name	Mrs. K SWAROOPA RANI VENKATESWARLU	Age/Sex	45 Years / Female
Patient ID	06012025-07	Visit no	1
Referred by	Dr. SAILAJA BODEPUDI	Visit date	06/01/2025

## Pelvis Report

Real time B-mode Ultrasonography of Pelvis done

### Pelvis

Transvaginal sonography of the pelvis done

Uterus appeared retroverted

Uterus measured 9.0 X 6.6 X 7.6 cm.

Posterior wall shows intramural fibroids measuring 4.0x3.9 cms, 1.6x1.6 cms.

2-3 seedling fibroids seen measuring < 1cms.

Endometrial thickness measured 7.6 mm

Endometrial cavity appeared normal

Right Ovary not imaged

Left ovary measured 3.0 X 4.0 X 2.4 cm (Volume = 14.98 cc.)

Left ovary appeared normal

Right adnexa appeared normal

Left adnexa appeared normal

BLADDER WALL-NORMAL.

### Impression

Normal appearing Endometrial Cavity, Left Ovary, Both Adnexae, Pouch of Douglas

**MULTIPLE FIBROIDS UTERUS.**

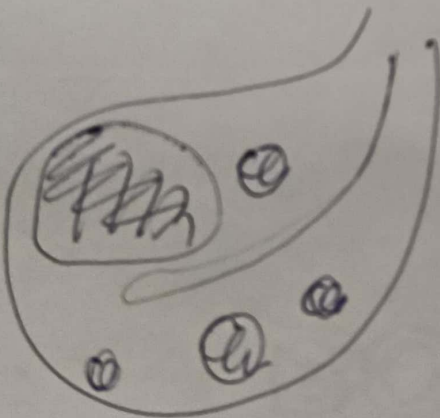

DR. RAMYA BODEPUDI

MS (OBG) Fellow in OBS&GYN ultrasound



Registration No : 39017  
Name : Mrs.K.SWAROOPA RANI  
Age : 45 Years  
Gender : Female  
Address : PRODHUTURU  
OP : OP2025010626  
Doctor : DR.BODEPUDI SAILAJA

UHID : UH202500024972  
Registered On : 06-01-2025 15:43:16  
Reported On : 06/01/2025 17:07:15

## BIOCHEMISTRY


METER	RESULT	UNITS	REFERENCE RANGE
mm Blood Sugar	: 90	mg/dl	70 - 140
Glucose in Urine	: ...	.	
TSH (Thyroid Stimulating Hormone)	: 1.69	μIU/mL	1.0 TO 39.0 μIU/m L 1 to 7 days 1.7 TO 9.1 μIU/m L 1 to 4 weeks 0.8 TO 8.2 μIU/m L 1 to 12 Months 0.25 TO 5.5 μIU/m L 1 to 80 Years

: FULLY AUTOMATED CHEMILUMINESCENCE IMMUNO ASSAY

COMPLETE CLINICAL DETAILS AND DRUG HISTORY SHOULD BE PROVIDED. ASSAY RESULTS SHOULD BE INTERPRETED ONLY IN THE CONTEXT OF OTHER LABORATORY FINDINGS AND THE TOTAL CLINICAL STATUS OF THE PATIENT. KINDLY DISCUSS IF THERE IS ANY DISCREPANCY.

Enzyme Linked Fluorescence Assay (ELFA)

----- End of report-----

  
LAB INCHARGE





# SUN DIAGNOSTICS

Patient Name : MRS.SWARUPA.K  
Age / Gender : 45 YEARS/ FEMALE  
Referring Doctor : DR.SELF  
Reg No : SN782983

Collection Center : SUN DIAGNOSTIC  
Reg Date : 08/01/2025  
Sample Collection Date : 08/01/2025  
Report Date : 08/01/2025 12:42:19

## ULTRASOUND SCAN OF ABDOMEN & PELVIS

- Liver** :is normal in size and echopattern. No focal lesions.  
CBD & Portal vein are normal in calibre. No IHBD.
- Gall Bladder** :is normal in size and no calculi. Wall thickening is normal.
- Right Kidney** :is normal in size and echopattern.  
No calculi / hydronephrosis / focal lesions. Supra renal areas are normal.
- Left Kidney** :is normal in size and echopattern.  
No calculi / hydronephrosis / focal lesions. Supra renal areas are normal.
- Spleen** :is normal in size and echopattern. No focal lesions.  
SMV & Splenic vein are normal.
- Pancreas** :is normal in size and echopattern. PD is normal.  
No Peripancreatic collections / calculi / focal lesions.
- No Ascites / Lymph adenopathy. -- Aorta / IVC are normal.
- Uterus bulky in size, measuring 83x61x63mm.  
Endometrium is normal.  
There are multiple heterogenously hypoechoic solid natured mass lesions of which largest measures 40 x 28 mm noted in posterior myometrium. These lesions show increased peripheral vascularity on colour doppler study.  
No e/o any calcification or, cystic changes noted.  
- Features s/o Multiple intramural uterine fibroids.
- Both ovaries are normal in sizes. No focal lesions.  
--Mild collection in POD.  
--Urinary Bladder is normal. No calculi / focal lesions. Wall thickening is normal.


### IMPRESSION:--

1. Bulky uterus with multiple intramural uterine fibroids as described above.
2. Mild collection in POD.

Kindly correlate clinically.

Dr. B.SRI HARI. MD.  
CONSULTANT RADIOLOGIST

Dr. ALLA. CHANDRIKA.  
CONSULTANT IN FETAL MEDICINE

  
Dr. B. SAI RAM. MD.  
CONSULTANT RADIOLOGIST

Typist:- K. NRani



An ISO 9001-2015  
CERTIFIED CENTER



**DR. SHRAVANI**  
MATERNITY AND FERTILITY CENTRE  
CONCEIVING MIRACLES SPREADING HOPE

**DR. CHALASANI SHRAVANI**

MS(obgy), FMAS  
Advanced laparoscopic surgeon  
Infertility and ART Specialist  
Regd no 04992

NAME : Mrs. SWARUPA.K  
OPNO : OP202501088  
MRNO : MR202514865  
ADDR : PRODHUTURU  
Conslt : CHALASANI SHRAVANI MS(obgy), FMAS

AGE/SEX : 45 Years Female  
DATE : 08/01/2025 12:52:09 pm  
BILL NO : 30072 VISITNO: 19

RegNo : 04992

Bi - 93/symmetry  
not Goby

do pain A bormen  
o/e - uncertain  
Apeccin  
Pellu (e)

Blat (noo)  
rohe chuy  
Plm/lu - Regung  
Imp: 16/12/24  
no H/O-m-w

Am  
- Signal Pulse  
Goby mally

B/E - wa  
re / uan

P/A - Regent  
mishro

B  
- B uispaus  
1 - (10)  
- B amount  
1 - (30)  
- B n't e  
1 - (30)  
h



Adv  
CWE



NO-3  
23/2/25

Klolo - Multiple  
fibroids  
uterus

Lmp-8/02/25

clo-spotting pv yesterday.

clo-polyuria

clo-Abd pain.

OH-P 1/2 FTND  
at Andrew Jyothi

NO H/O  
HTN 10mm  
Asthma  
Pneumonia

o/c  
BP 110/60 mmHg  
Temp 37.2  
HIL-man  
NA-60kg

CCB-25mg  
Sterile.

6 Tab Hyoscyamine  
5.05  
1/2 Tab Enalapril

Crine NER  
107  
24

2 Cap Atrium  
20

3 Tab Mifepreson  
100  
14

4 UTI flush  
3

1 sachet/day  
crinine

5 Re 301  
0.25

Tal Mefenamic acid 10mg  
20