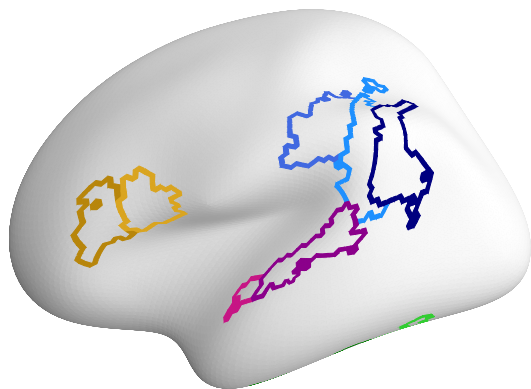
- Inferior Frontal Gyrus, pars triangularis
- Inferior Frontal Gyrus, pars opercularis
- Supramarginal Gyrus, anterior division
- Supramarginal Gyrus, posterior division
- Angular Gyrus
- Superior Temporal Gyrus, anterior division
- Superior Temporal Gyrus, posterior division



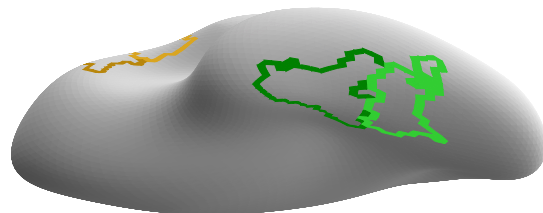

- Temporal Fusiform Cortex, posterior division
- Temporal Occipital Fusiform Cortex