MAJESTY CLINICS
Gastroenterology & Endoscopy
Demonstration report - fictional patient and clinician

COLONOSCOPY REPORT

Date: 05 Oct 2026

Patient name	John Doe (sample)	**Patient ID**	DEMO-001
Age	52 years	**Sex**	Male

Indication: Colorectal cancer screening.

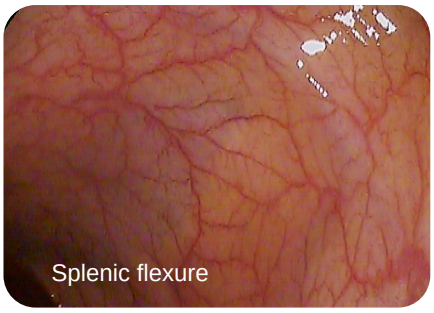
Bowel preparation: Good. Boston Bowel Preparation Scale: 9/9.

Extent reached: Caecum reached. Appendiceal orifice and ileocaecal valve identified.


Caecum: appendiceal orifice

Withdrawal time: 8 minutes.

Findings: Normal mucosal appearance throughout the examined colon. No polyps, masses or ulceration seen. Rectal retroflexion was unremarkable.


Splenic flexure

Interventions: None. No specimens taken.

Complications: None observed.

Impression: Normal colonoscopy.

Plan: Findings discussed. Routine follow-up with the referring clinician.


Rectum

Endoscopist: Dr Alex M (MBBS)

Signature:

Photos: melvil / Wikimedia Commons (CC BY-SA 4.0)