**(a) VAL | Extent expansion | Score: reference 1.9 / predicted 2.140**

True view: Subxiphoid sagittal plane (left lobe of the liver)

Predicted view: Left subcostal transverse plane (left lobe and sagittal segment of portal vein)

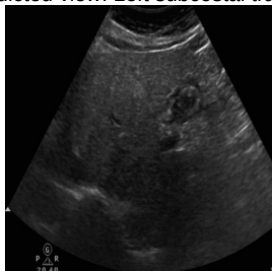

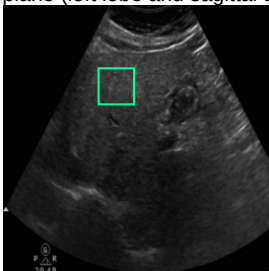

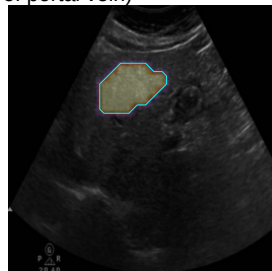

**(b) VAL | Extent expansion | Score: reference 1.2 / predicted 1.447**

True view: Right intercostal oblique plane (right hepatic lobe and right kidney)

Predicted view: Right intercostal oblique plane (right hepatic lobe and right kidney)

