

Same examined eye - DRTiD record 1880 (R eye, DR grade 1)

(a) Macula-centered



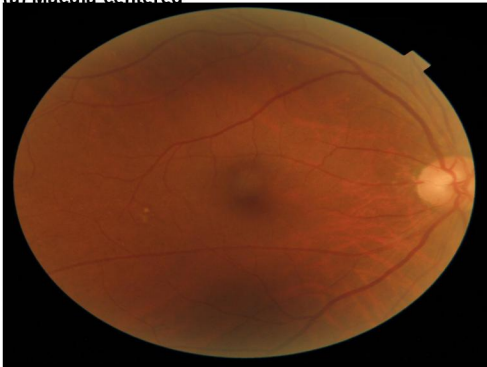

(b) Optic-disc-centered



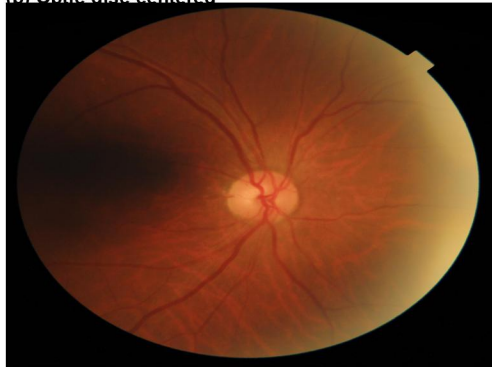

Both images are acquired from one eye. The two fields overlap only partially, so each covers retinal area the other does not.