

NeuroDiagnostics Advanced AI Lab

Date: 2026-08-05 21:00:42 | Attending Physician: Dr. E. Carter (Neurology)

Patient Name: Alex Mercer

Patient ID: PT-84729

Age: 48

Gender: Male

AI Diagnostic Analysis

Detection Result: Tumor Detected

AI Confidence Score: 90.05%

Uploaded Scan Image



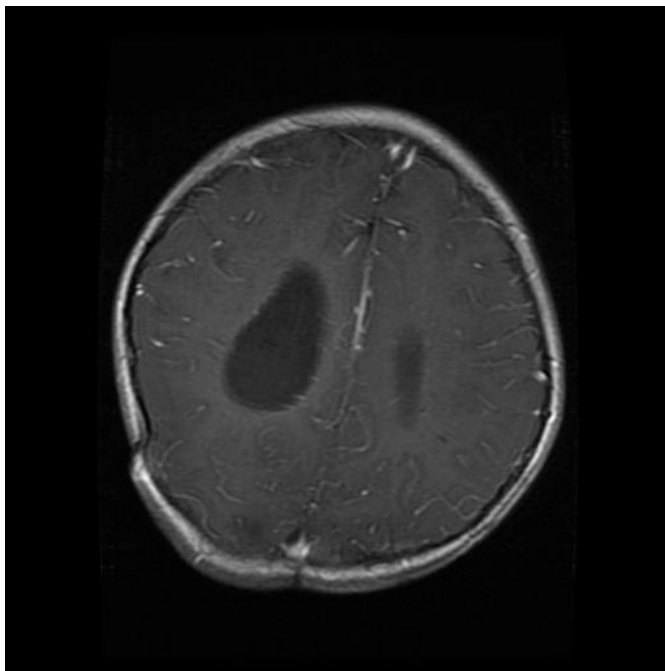

Clinical Recommendations

Schedule immediate consultation with a Neurologist or Neurosurgeon. Conduct follow-up MRI with Gadolinium contrast to confirm tumor dimensions. Patient should be monitored for neurological symptoms (headaches, seizures, cognitive changes).

Disclaimer: This report is generated by a Hybrid Deep Learning (ViT+CNN) AI System. It is an experimental tool and NOT a substitute for professional medical diagnosis. Please consult a licensed physician.