

OPD INITIAL ASSESSMENT

Name : Mrs. BOUVANESVARY P
MR.No : 789819 /

Age/Gender : 59 Y 2 M 14 D / Female
Date : 18-06-2025

Presenting Complaints:

I have seen Mrs. BOUVANESVARY P, who is a case of

- **COMPOUND COMMINUTED CALCANEAL FRACTURE WITH DEGLOVING INJURY WITH SOFT TISSUE LOSS WITH DOUBTFUL VIABILITY OF SKIN MARGINS – MEDIAL ASPECT OF LEFT ANKLE REGION**
- **OPEN ANKLE JOINT INJURY – FRACTURE DISLOCATION OF ANKLE , SUBTALAR JOINT INJURY – COMPOUND GRADE 3C SEVERLY COMMUNUTED DISPLACED INTRA ARTICULAR CALCANEUM FRACTURE , COMMUNUTED LATERAL MALLEOLUS FRACTURE , NAVICULAR BONE FRACTURE – LEFT ANKLE AND FOOT CLOSED COMMUNUTED DISPLACED MEDIAL MALLEOLUS FRACTURE WITH DEGLOVING INJURY , LATERAL MALLEOLUS AVULSION FRACTURE WITH ANKLE SUBLUXATION – RIGHT ANKLE** for which she underwent

On 17.10.2024, she underwent following procedures:

- Wound debridement + necrectomy – medial aspect of left ankle region and
- Wound debridement, reduction of tibiotalar , subtalar joint , stabilized with k wires, closed reduction of navicular cuneiform joint and k wire fixation, ankle spanning external fixator – left ankle,
- ORIF with screw for medial malleolus , transarticular k wire fixation – right ankle

on 19.10.2024, she underwent wound debridement + microvascular gracilis flap cover – medial aspect of left ankle region

on 22.10.2024, she underwent wound debridement + SSG for microvascular gracilis flap – medial aspect of left ankle region

S/P - CABG in 2022

on 05.02.2025, she underwent Ankle spanning Exfix and K-wire removal and below knee cast application - left side. She also underwent K-wire removal - right side.

She is now 8 months following surgery. Today came for a followup. No specific complaints. Presently 30% weight bearing with walker support.

Initial Assessment: Known case of diabetes mellitus, systemic hypertension, anaemia and coronary artery disease, HBSAg positive.

Underwent open bypass surgery.

Nutritional Assessment: Moderately built and nourished

On Examination:

Both Ankle:

Surgical scar healed well

No signs of infection

Flap is healthy

No tenderness noted

Investigations Advised:

X-ray right ankle shows fracture in acceptable alignment with implants holding well.
X-left ankle shows fracture in alignment and ankle and subtalar joint healed well.

Care Plan:**To go to Physiotherapy department**

For first 2 weeks full weight bearing walking with 2 elbow crutches
Followed by full weight bearing with single elbow crutch on the right side.

Avoid sitting cross legged and squatting

Avoid lifting heavy weights

Avoid axial loading

Avoid driving any vehicle

Medication Prescription Details:

Drug Name / Generic Name	Dosages	Frequency	Route of Admin	Relationship With meal	Duration
DIABETIC MEDICATIONS:					
TAB. STARTGLIM MV1 (GLIMEPIRIDE VOGLIBOSE AND METFORMIN)	1/500/0.2 mg	1-0-1	Oral	Before food	To continue
TAB. LINABITE D (LINAGLIPTIN + DAPAGLIFLOZIN)	5/10 mg	1-0-0	Oral	Before food	To continue
OTHER MEDICATIONS:					
TAB. DABIGATRAN	110 mg	1-0-1	Oral	After food	1 Month
SYP. ARACHITOL NANO	60K/5 mL	Once a week in empty stomach			6 Weeks

Note: In view of severe comminution of the anterior aspect of the calcaneum where there is chance of developing subtalar and ankle arthritis.

Followup Advice: Review after 3 months with x-ray of both foot AP and oblique view and X-ray of bilateral ankle AP view

DR. UMESH KUMAR SINGH

Orthopaedic Surgeon

Department of Orthopedics and Trauma Surgery

Reg.No: 80035

T Pushpalatha



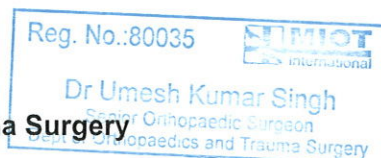

Out Patient Company Cash

Patient Name : Mrs.BOUVANESVARY P **Bill No** : OPBRE2506056476
Company : SELF PAY **Bill Date** : 18-06-2025 10:22
Address : 294,BAJANAI KOVIL **MR No.** : 789819
STREET,KILKUMARAMANGALAM,Karikka **Age/Gender** : 59 Y 2 M 14 D / Female
lampakkam,Cuddalore,Tamil Nadu, **Emp.Name** :
India-605007 **Emp.No** :
Mobile No : 9500297926 **Ref.By** : Dr. Umesh Kumar Singh

S.No	Code	Particulars	Qty	Rate	Discount	Amount
1		CONSULTATION CHARGE (Dr. Umesh Kumar Singh - ORTHO)	1	800.00	400.00	400.00
Total						800.00
Discount						400.00
Received						400.00
Balance						0.00

SAC Code : 999319 **SGST** : 0.00 **CGST** : 0.00

Received amt in words : Rupees Four Hundred Only

Payment Mode Details :

Card : Rs.400.00

Reference No: OR250618504624

User Id : 17499

For MIOT International

Authorised signatory

MIOT Hospitals Private Limited: 4/112, Mount Poonamallee Road, Manapakkam, Chennai - 600 089, India. Tel: +91 44 4200 2288
Email: chief@miotinternational.com | www.miotinternational.com | GSTIN: 33AAACM2162N1ZJ | CIN No.: U85110TN1994PTC026791

Out Patient Company Cash

Patient Name	: Mrs.BOUVANESVARY P	Bill No	: OPBRE2506056508
Company	: SELF PAY	Bill Date	: 18-06-2025 10:36
Address	: 294,BAJANAI KOVIL STREET,KILKUMARAMANGALAM,Karikka lampakkam,Cuddalore,Tamil Nadu, India-605007	MR No.	: 789819
		Age/Gender	: 59 Y 2 M 14 D / Female
		Emp.Name	:
		Emp.No	:
Mobile No	: 9500297926	Ref.By	: Dr. Umesh Kumar Singh

S.No	Code	Particulars	Qty	Rate	Discount	Amount
1		X-ANKLE AP AND LATERAL LEFT	1	700.00	70.00	630.00
2		X-ANKLE AP AND LATERAL RIGHT	1	700.00	70.00	630.00
					Total	1,400.00
					Discount	140.00
					Received	1,260.00
					Balance	0.00

SAC Code : 999319 **SGST :** 0.00 **CGST :** 0.00

Received amt in words : Rupees One Thousand Two Hundred And Sixty Only

Payment Mode Details :

Card : Rs.1,260.00

Reference No: OR250618504787

User Id : 20452

For MIOT International

PAID
Authorised signatory

