

Name : Mrs. BOUVANESVARY P
MR.No : 789819 /

Age/Gender : 58 Y 7 M 24 D / Female
Date : 28-11-2024

Presenting Complaints:

I have seen Mrs. BOUVANESVARY P who is 6 weeks following wound debridement, necrectomy, secondary suturing medial aspect of the left ankle region for S/P microvascular gracilis flap cover for compound calcaneus fracture with discharging sinus medial aspect of the left ankle region. Culture and sensitivity report showed growth of gram negative bacilli enterobacter cloacae for which he was on tablet CIPROFLOXACIN 500 mg 1-0-1 for 10 days. Today came for follow up. No fresh complaints.

Initial Assessment: Known case of diabetes mellitus, systemic hypertension, anaemia and coronary artery disease, HBSAg positive

Nutritional Assessment: Moderately built and nourished

Past surgical history

On 17.10.2024, she underwent following procedures:

- Wound debridement + necrectomy – medial aspect of left ankle region and
- Wound debridement, reduction of tibiotalar , subtalar joint , stabilized with k wires, closed reduction of navicular cuneiform joint and k wire fixation, ankle spanning external fixator – left ankle,
- ORIF with screw for medial malleolus , transarticular k wire fixation – right ankle

on 19.10.2024, she underwent wound debridement + microvascular gracilis flap cover – medial aspect of left ankle region

on 22.10.2024, she underwent wound debridement + SSG for microvascular gracilis flap – medial aspect of left ankle region

S/P - CABG in 2022

On Examination:

Right leg - Ccast in situ

Wound healed well seen through the window cut

Toe movements good

Left ankle - ankle spanning external fixator in situ

SSG flap taken up well

Drain removed by plastic surgeon

Toe movements good

No DNVD

Investigation results

X-ray shows left ankle and subtalar joint reduced in position with transarticular K wire in situ

X-ray right ankle shows fracture in acceptable alignment with implants holding well with transarticular K wire in situ

Care Plan:

Strict bed rest

High sitting

Long sitting

Wash the limb with soap and water

Limb elevation

Continue antibiotics as advised by plastic surgeon

Medication Prescription Details:

Drug Name Generic Name	Dose	Route	Frequency			Relationship with meal	Duration
			Morn	Noon	Night		
TAB.DOLO	650mg	Oral	1	0	1	After food	SOS for pain
TAB.PAN	40mg	Oral	1	0	0	Before food	SOS
TAB DABIGATRAN	150mg	Oral	1	0	1	After food	1 Month
TAB MULTIVITAMIN		Oral	0	1	0	After food	1 Month

Followup Advice: Review after 10 days

DR. THILIP KUMAR
ORTHOPAEDIC SURGEON
Department of Orthopedics surgeon
Reg.No.73100
Lorraine S



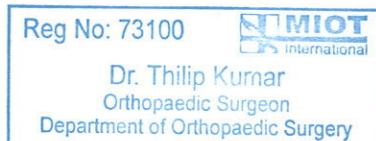

DEPARTMENT OF PLASTIC SURGERY - OPD INITIAL ASSESSMENT

Name : Mrs. BOUVANESVARY P
Age/Gender : 58 Y 7 M 24 D/Female
MR.No : 789819
Date : 28-11-2024

I have reviewed this patient today

On Examination:

Left foot wound healed well.
Drain removed.

Medication Prescription Details:

Drug Name	Dose	Frequency	Route of Admin	Relationship with meal	Duration
TAB. LEVOFLOXACIN	750 mg	1 - 0 - 0	Oral	After food	7 Days
TAB. PANTOPRAZOLE	40 mg	1 - 0 - 0	Oral	Before food	7 Days
TAB. ULTRACET	-	1 tab if there is pain			

Follow up Advice:

Ortho review regarding walking training
Alternate days cleaning and dressing
Review after 10 days

* All company paying clients should come with referral letter for every visit to hospital

Please confirm the availability before coming

To call Telephone No: 22492288 / Extn.: 4486 (or) Secretary mob : 8939393103

E mail : plasticsurgery@miotinternational.com

Telemedicine link - <https://www.miotinternational.com/miot-telemedicine/>

DR. SENTHIL KUMARAN. S.

HOD - PLASTIC & RECONSTRUCTIVE SURGERY

REG. NO. : 65089



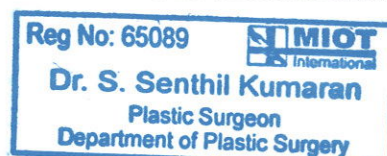

Department of Public Health
Public Health
Dr. S. George Kurian
Reg No: 00000

MIOT

OP Bill Cum Receipt

Patient Name	: Mrs.BOUVANESVARY P	Bill No	: OPBRE2411165239
Company	: SELF PAY	Bill Date	: 28-11-2024 14:20
Address	: 294,BAJANAI KOVIL STREET,KILKUMARAMANGALAM,Karikka Iampakkam,Cuddalore,Tamil Nadu, India-605007	MR No.	: 789819
		Age/Gender	: 58 Y 7 M 24 D / Female
		Emp.Name	:
		Emp.No	:
Mobile No	: 9500297926	Ref.By	: Dr. SENTHIL KUMARAN S

S.No	Code	Particulars	Qty	Rate	Discount	Amount
1		CONSULTATION CHARGE (Dr. SENTHIL KUMARAN S - PLASTIC SURGERY)	1	250.00	0.00	250.00
						Total 250.00
						Received 250.00
						Balance 0.00

SAC Code : 999319 **SGST : 0.00** **CGST : 0.00**

Received amt in words : Rupees Two Hundred And Fifty Only

Payment Mode Details :

Card : Rs.250.00

Reference No: OR2411281317302

User Id : 17499

For MIOT International

Authorised signatory

OP Bill Cum Receipt

Patient Name	: Mrs.BOUVANESVARY P	Bill No	: OPBRE2411165240
Company	: SELF PAY	Bill Date	: 28-11-2024 14:22
Address	: 294,BAJANAI KOVIL STREET,KILKUMARAMANGALAM,Karikka lampakkam,Cuddalore,Tamil Nadu, India-605007	MR No.	: 789819
		Age/Gender	: 58 Y 7 M 24 D / Female
		Emp.Name	:
		Emp.No	:
Mobile No	: 9500297926	Ref.By	: Dr. MAHESH KARTHIK

S.No	Code	Particulars	Qty	Rate	Discount	Amount
1		CONSULTATION CHARGE (Dr. MAHESH KARTHIK - ORTHO)	1	250.00	0.00	250.00
						Total 250.00
						Received 250.00
						Balance 0.00

SAC Code : 999319 **SGST : 0.00** **CGST : 0.00**

Received amt in words : Rupees Two Hundred And Fifty Only

Payment Mode Details :

Card : Rs.250.00

Reference No: OR2411281317313

User Id : 17499

For MIOT International



Authorised signatory



MIOT Hospitals Private Limited: 4/112, Mount Poonamallee Road, Manapakkam, Chennai - 600 089, India. Tel: +91 44 4200 2288
Email: chief@miotinternational.com | www.miotinternational.com | GSTIN: 33AAACM2162N1ZJ | CIN No.: U85110TN1994PTC026791

OP PHARMACY

DL NO : 1544 / Z1V / 20, 21

TAX INVOICE



Invoice Number : PHOPRE241186219		Invoice Date : 28-11-2024 06:25 PM		MR NO : 789819				
Payor Name : SELFPAY								
Name & Address : Mrs BOUVANESVARY P 294,BAJANAI KOVIL STREET,KILKUMARAMANGALAM,Karikkalampa kkam,Cuddalore,Tamil Nadu,India		Age & Gender : 58 Y 7 M 24 D / Female		Doctor : Dr. SENTHIL KUMARAN S				
State Name & Code : Tamil Nadu-605007								
All amount in Rs								
S.No	Item Name	HSN Code	Batch ID	Expiry Date	QTY	MRP	Tax	Total
1	DABIGO - 150MG - CAP (DABIGATRAN ETEXILATE)	30044072	DFF5842A	30-08-2026	10	17.400	12 %	174.00
2	L-CIN 750 TAB	30042039	J305090	30-10-2025	6	13.940	12 %	83.64
3	L-CIN 750 TAB	30042039	J305090	30-10-2025	1	13.940	12 %	13.94
Taxable Value		Tax	SGST	CGST	IGST	Gross Total :		271.58
235.21		28.22	14.11	14.11	0.00	Discount :		8.15
Amount in words : Two Hundred And Sixty Three Rupees Only						Total (Rounded off) :		263.00
Payment Mode : Card : 263.00								
User ID : 14443								
E & OE For MIOT Hospitals Private Limited Pharmacist								

