

OPD INITIAL ASSESSMENT

DR.RAM PRASAD J

DNB ORTHO, D.ORTHO

HEAD OF DEPARTMENT- ORTHOPAEDICS

DIRECTOR OF TRAUMA, SENIOR ORTHOPAEDIC SURGEON

Mail Id: trauma@miotinternational.com

Name : Mrs. BOUVANESVARY P

Age/Gender : 58 Y 8 M 7 D / Female

Date : 11-12-2024

MR.No : 789819

Presenting Complaints:

I have seen Mrs. BOUVANESVARY P who is 7 weeks following wound debridement, necrectomy, secondary suturing medial aspect of the left ankle region for S/P microvascular gracilis flap cover for compound calcaneus fracture with discharging sinus medial aspect of the left ankle region. Today came for follow up. No fresh complaints.

Initial Assessment: Known case of diabetes mellitus, systemic hypertension, anaemia and coronary artery disease, HBSAg positive

Nutritional Assessment: Moderately built and nourished

Past surgical history

On 17.10.2024, she underwent following procedures:

- Wound debridement + necrectomy – medial aspect of left ankle region and
- Wound debridement, reduction of tibiotalar , subtalar joint , stabilized with k wires, closed reduction of navicular cuneiform joint and k wire fixation, ankle spanning external fixator – left ankle,
- ORIF with screw for medial malleolus , transarticular k wire fixation – right ankle

on 19.10.2024, she underwent wound debridement + microvascular gracilis flap cover – medial aspect of left ankle region

on 22.10.2024, she underwent wound debridement + SSG for microvascular gracilis flap – medial aspect of left ankle region

S/P - CABG in 2022

On Examination:

Right ankle- below knee cast removal done today

Transarticular K wire in situ removed today

surgical scar healthy

Left ankle - ankle spanning ex fix in situ

Pin tract site healthy

Flap over the medial aspect of the ankle healed well

K wire in foot and ankle in situ

Investigation results

X-ray shows left ankle and subtalar joint reduced in position with transarticular K wire in situ

X-ray right ankle shows fracture in acceptable alignment with implants holding well with transarticular K wire in situ

Care Plan:

Plastic surgeon review

Transarticular K wire removal of the right ankle done today

Well padded below knee cast application on the right side with a walking heel

Full weight bearing walking on the right side high fin to ambulate only for toilet needs with wheelchair mobilisation

Review after 5 weeks for ankle spanning ex fix removal and K wire removal of the foot

Avoid pressure so on the left heel

High protein diet

Limb elevation

Continue antibiotics as advised by plastic surgeon

Medication Prescription Details:

Drug Name Generic Name	Dose	Route	Frequency			Relationship with meal	Duration
			Morn	Noon	Night		
TAB.DOLO	650mg	Oral	1	0	1	After food	SOS for pain
TAB.PAN	40mg	Oral	1	0	0	Before food	SOS
TAB DABIGATRAN	150mg	Oral	1	0	1	After food	1 Month
TAB MULTIVITAMIN		Oral	0	1	0	After food	1 Month
TAB TAYO 60K		Oral	Once a week on empty stomach				8 weeks

Followup Advice: Review after 5 weeks

DR. RAM PRASAD J

HOD of Orthopaedics and Director of Trauma

Reg. No.: 52760

Lorraine S



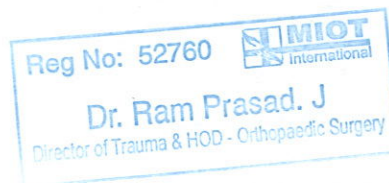

Note: To stop blood thinning medications eg: Tab Clopilet/Tab Aspirin 1 week prior to admission for surgery.

DEPARTMENT OF PLASTIC SURGERY - OPD INITIAL ASSESSMENT

Name : Mrs. BOUVANESVARY P
Age/Gender : 58 Y 8 M 7 D/Female
MR.No : 789819
Date : 11-12-2024

I have reviewed this patient today

On Examination:

Left foot medial aspect flap healthy.
Few spots of granulation tissue present
No active infection or slough

Medication Prescription Details:

Drug Name	Dose	Frequency	Route of Admin	Relationship with meal	Duration
TAB. LEVOFLOXACIN	750 mg	1 - 0 - 0	Oral	After food	5 Days
T-BACT (MUPIROCIN) OINTMENT					

Follow up Advice:

Daily soap and dressing and Mupirocin ointment application over the spotty raw areas
Review after 5 days

* All company paying clients should come with referral letter for every visit to hospital

Please confirm the availability before coming

To call Telephone No: 22492288 / Extn.: 4486 (or) Secretary mob : 8939393103

E mail : plasticsurgery@miotinternational.com

Telemedicine link - <https://www.miotinternational.com/miot-telemedicine/>

DR. SENTHIL KUMARAN. S.
HOD - PLASTIC & RECONSTRUCTIVE SURGERY
REG. NO. : 65089



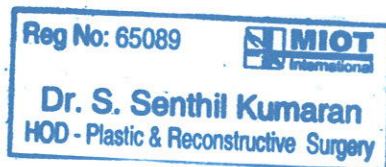

HOD - Health & Recreational Safety
Dr. S. Senthil Kumaran
Reg No: 88088



Drug Name / Generic Name	Dosages	Frequency	Route of Admin	Relationship With meal	Duration
DIABETIC MEDICATIONS:					
TAB. STARTGLIM MV1 (GLIMEPIRIDE VOGLIBOSE AND METFORMIN)	1/500/0.2 mg	1-0-1	Oral	Before food	2 months
TAB. LINABITE D (LINAGLIPTIN + DAPAGLIFLOZIN)	5/10 mg	1-0-0	Oral	Before food	2 months
OTHER MEDICATIONS:					
TAB. DABIGATRAN	150 mg	1-0-1	Oral	After food	1 month
CAP. FEFOL Z	1 Cap	1-0-1	Oral	After food	1 month
TAB. PARACETAMOL	650 mg	1-0-1	Oral	After food	5 days
TAB. PANTOPRAZOLE	40 mg	1-0-0	Oral	½ hour before food	5 days
CAP.MULTIVITAMIN	1 cap	0-1-0	Oral	After lunch	1 month
TAB. TAYO (VITAMIN D3)	60K	Weekly once		empty stomach	6 weeks
TO CONTINUE OTHER OWN MEDICATIONS					

Diet : Diabetic / Low salt diet

Followup Advice:

Review after 1 Month

DR. RAM PRASAD J

HOD of Orthopaedics and Director of Trauma

Reg. No.: 52760

Lorraine S



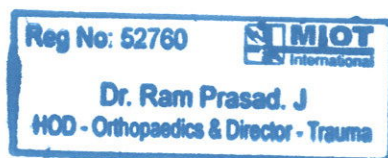

HOD - Orthopaedics & Director - Trauma
Dr. Ram Prasad L
Reg No: 85300



Out Patient Company Cash

Patient Name : Mrs.BOUVANESVARY P **Bill No** : OPBRE2412172869
Company : SELF PAY **Bill Date** : 11-12-2024 11:10
Address : 294,BAJANAI KOVIL **MR No.** : 789819
STREET,KILKUMARAMANGALAM,Karikka **Age/Gender** : 58 Y 8 M 7 D / Female
Iampakkam,Cuddalore,Tamil Nadu, **Emp.Name** :
India-605007 **Emp.No** :
Mobile No : 9500297926 **Ref.By** : Dr. RAMPRASAD.J

S.No	Code	Particulars	Qty	Rate	Discount	Amount
1		CONSULTATION CHARGE (Dr. SENTHIL KUMARAN S - PLASTIC SURGERY)	1	800.00	400.00	400.00
2		CONSULTATION CHARGE (Dr. RAMPRASAD.J - ORTHO)	1	800.00	400.00	400.00
					Total	1,600.00
					Discount	800.00
					Received	800.00
					Balance	0.00

SAC Code : 999319 **SGST** : 0.00 **CGST** : 0.00

Received amt in words : Rupees Eight Hundred Only

Payment Mode Details :

Card : Rs.800.00

Reference No: OR2412111384747

User Id : 17477

PAID

For MIOT International

Authorised signatory

Out Patient Company Cash

Patient Name : Mrs.BOUVANESVARY P
Company : SELF PAY
Address : 294,BAJANAI KOVIL
STREET,KILKUMARAMANGALAM,Karikka
lampakkam,Cuddalore,Tamil Nadu,
India-605007
Mobile No : 9500297926
Bill No : OPBRE2412172924
Bill Date : 11-12-2024 11:34
MR No. : 789819
Age/Gender : 58 Y 8 M 7 D / Female
Emp.Name :
Emp.No :
Ref.By : Dr. RAMPRASAD.J

S.No	Code	Particulars	Qty	Rate	Discount	Amount
1		DELTA CAST REMOVAL - BELOW KNEE	1	300.00	0.00	300.00
2		X-ANKLE AP AND LATERAL LEFT	1	700.00	70.00	630.00
3		X-ANKLE AP AND LATERAL RIGHT	1	700.00	70.00	630.00
					Total	1,700.00
					Discount	140.00
					Received	1,560.00
					Balance	0.00

SAC Code : 999319 **SGST** : 0.00 **CGST** : 0.00

Received amt in words : Rupees One Thousand Five Hundred And Sixty Only

Payment Mode Details :

Card : Rs.1,560.00

Reference No: OR2412111384993

OR2412111384994

User Id : 1182

For MIOT International

Authorised signatory

PAID

Out Patient Company Cash

Patient Name : Mrs.BOUVANESVARY P
Company : SELF PAY
Address : 294,BAJANAI KOVIL STREET,KILKUMARAMANGALAM,Karikka lampakkam,Cuddalore,Tamil Nadu, India-605007
Mobile No : 9500297926
Bill No : OPBRE2412173150
Bill Date : 11-12-2024 13:35
MR No. : 789819
Age/Gender : 58 Y 8 M 7 D / Female
Emp.Name :
Emp.No :
Ref.By : Dr. RAMPRASAD.J

S.No	Code	Particulars	Qty	Rate	Discount	Amount
1		K-WIRE REMOVAL	1	2,100.00	0.00	2,100.00
2		BELOW KNEE CAST	1	6,000.00	0.00	6,000.00
Total						8,100.00
Received						8,100.00
Balance						0.00

SAC Code : 999319 **SGST** : 0.00 **CGST** : 0.00

Received amt in words : Rupees Eight Thousand One Hundred Only

Payment Mode Details :

Card : Rs.7,300.00

Deposit Adj : Rs.800.00

Deposit Date	Deposit No	Deposit Adjusted
11/12/2024	DPS2412003887	800.00

Reference No: OR2412111385964

User Id : 17344

For MIOT International



Authorised signatory



MIOT Hospitals Private Limited: 4/112, Mount Poonamallee Road, Manapakkam, Chennai - 600 089, India. Tel: +91 44 4200 2288
Email: chief@miotinternational.com | www.miotinternational.com | GSTIN: 33AAACM2162N1ZJ | CIN No.: U85110TN1994PTC026791

OP PHARMACY

DL NO : 1544 / Z1V / 20, 21

TAX INVOICE



Invoice Number : PHOPRE241290476		Invoice Date : 11-12-2024 01:41 PM		MR NO : 789819				
Payor Name : SELF PAY								
Name & Address : Mrs BOUVANESVARY P 294,BAJANAI KOVIL STREET,KILKUMARAMANGALAM,Karikkalampa kkam,Cuddalore,Tamil Nadu,India		Age & Gender : 58 Y 8 M 7 D / Female		Doctor : Dr. RAMPRASAD.J				
State Name & Code : Tamil Nadu-605007								
All amount in Rs								
S.No	Item Name	HSN Code	Batch ID	Expiry Date	QTY	MRP	Tax	Total
1	DELTA CAST - 10CM	90183990	2403	30-01-2026	1	1,903.000	12 %	1,903.00
2	DELTA CAST - 12.5CM	90183990	2424	30-06-2026	1	2,471.000	12 %	2,471.00
3	GAMJEE PAD - 10x15cm - SINGLE	90183990	GP101524073 0	30-06-2027	2	52.000	12 %	104.00
4	GAUZE - 7.5 x 7.5cm (3nos 1 pack)	90183990	G073241021	30-09-2027	4	26.000	12 %	104.00
5	TOP BAN - 15CM (SOFT ROLL)	90181990	TB15101024	30-09-2028	1	289.000	12 %	289.00
6	TRICOFIX 7.5CM X 1.5M	90181990	243408135	30-07-2029	1	237.000	12 %	237.00
7	WALKING HEEL	91212900	SE-BLOCK	30-12-2025	1	200.000	5 %	200.00
Taxable Value		Tax	SGST	CGST	IGST	Gross Total :		5,308.00
4,608.65		540.11	270.05	270.05	0.00	Discount :		159.24
Amount in words : Five Thousand One Hundred And Forty Nine Rupees Only						Total (Rounded off) :		5,149.00
Payment Mode : Card : 5,149.00								
User ID : 14443								
E & OE For MIOT Hospitals Private Limited Pharmacist 								

PAID

