

CHEST X-RAY ANALYSIS REPORT

AI-Assisted Clinical Assessment

REPORT INFORMATION

Report ID	1000000011
Diagnosis ID	1000000013
Date	10 September 2026
Time	20:03:47 UTC

PATIENT INFORMATION

Patient ID	1000000000
Name	Sumit Kumar Prasad
Age	56
Gender	Male

AI ASSESSMENT

POTENTIAL ABNORMALITY DETECTED

Primary Finding	Pleural_Thickening
Confidence Score	68.47%

DETECTED FINDINGS

Disease	Probability	Status
Pleural_Thickening	68.47%	POSITIVE
Effusion	58.51%	POSITIVE
Fibrosis	56.58%	POSITIVE

CHEST X-RAY



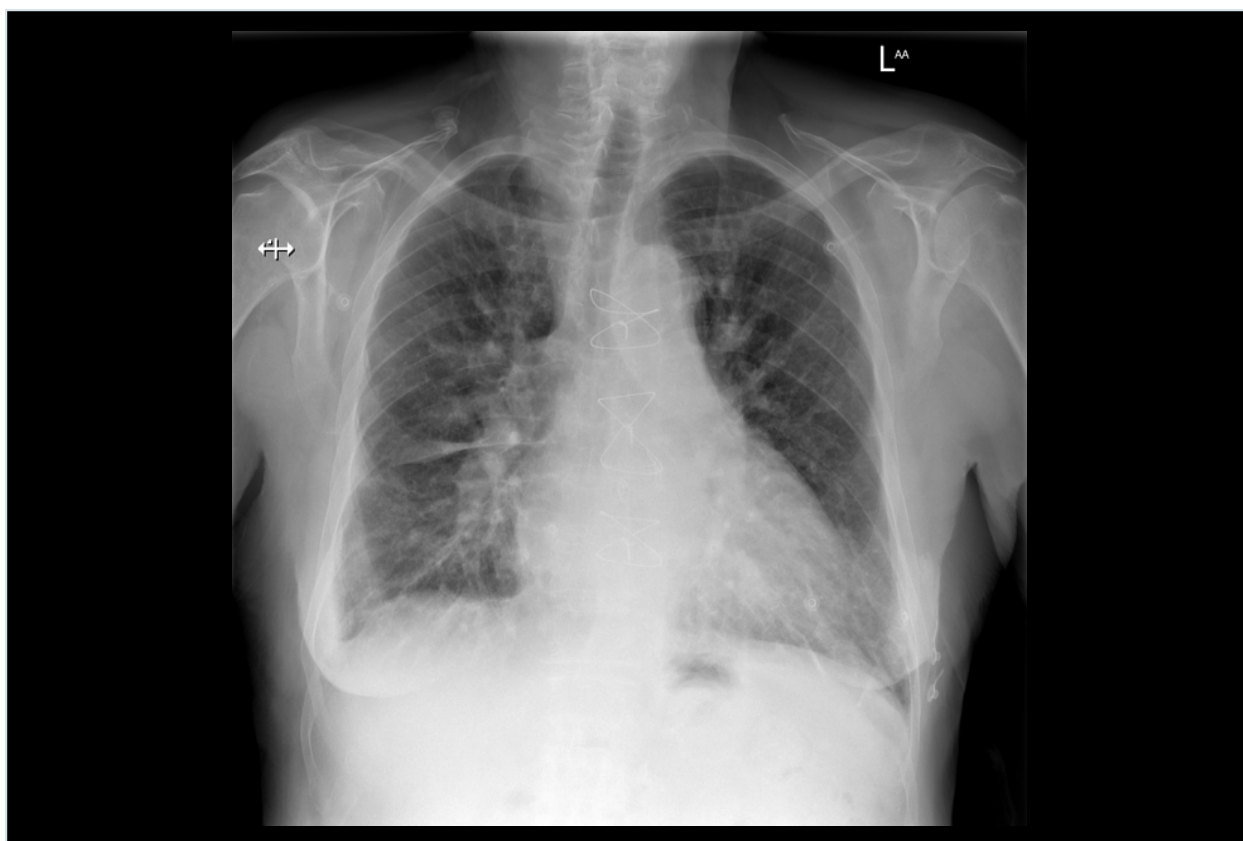

AI MODEL INFORMATION

Model	DenseNet121
Task	Multi-label chest X-ray abnormality classification
Analyzed Conditions	14
Assessment Type	AI-assisted / prototype

IMPORTANT DISCLAIMER

This report contains an AI-generated assessment intended for research and clinical decision-support purposes. It is not a definitive medical diagnosis. The results should be reviewed and interpreted by a qualified healthcare professional before any clinical decision is made.

MEDVISION AI

AI-Assisted Medical Imaging • Research Prototype