

CHEST X-RAY ANALYSIS REPORT

AI-Assisted Clinical Assessment

REPORT INFORMATION

Report ID	1000000018
Diagnosis ID	1000000020
Date	11 September 2026
Time	18:02:13 UTC

PATIENT INFORMATION

Patient ID	1000000000
Name	Sumit Kumar Prasad
Age	45
Gender	Male

AI ASSESSMENT

POTENTIAL ABNORMALITY DETECTED

Primary Finding	Effusion
Confidence Score	94.72%

DETECTED FINDINGS

Disease	Probability	Status
Effusion	94.72%	POSITIVE
Cardiomegaly	67.82%	POSITIVE
Atelectasis	64.82%	POSITIVE
Infiltration	59.63%	POSITIVE

Disease	Probability	Status
Consolidation	51.31%	POSITIVE

CHEST X-RAY



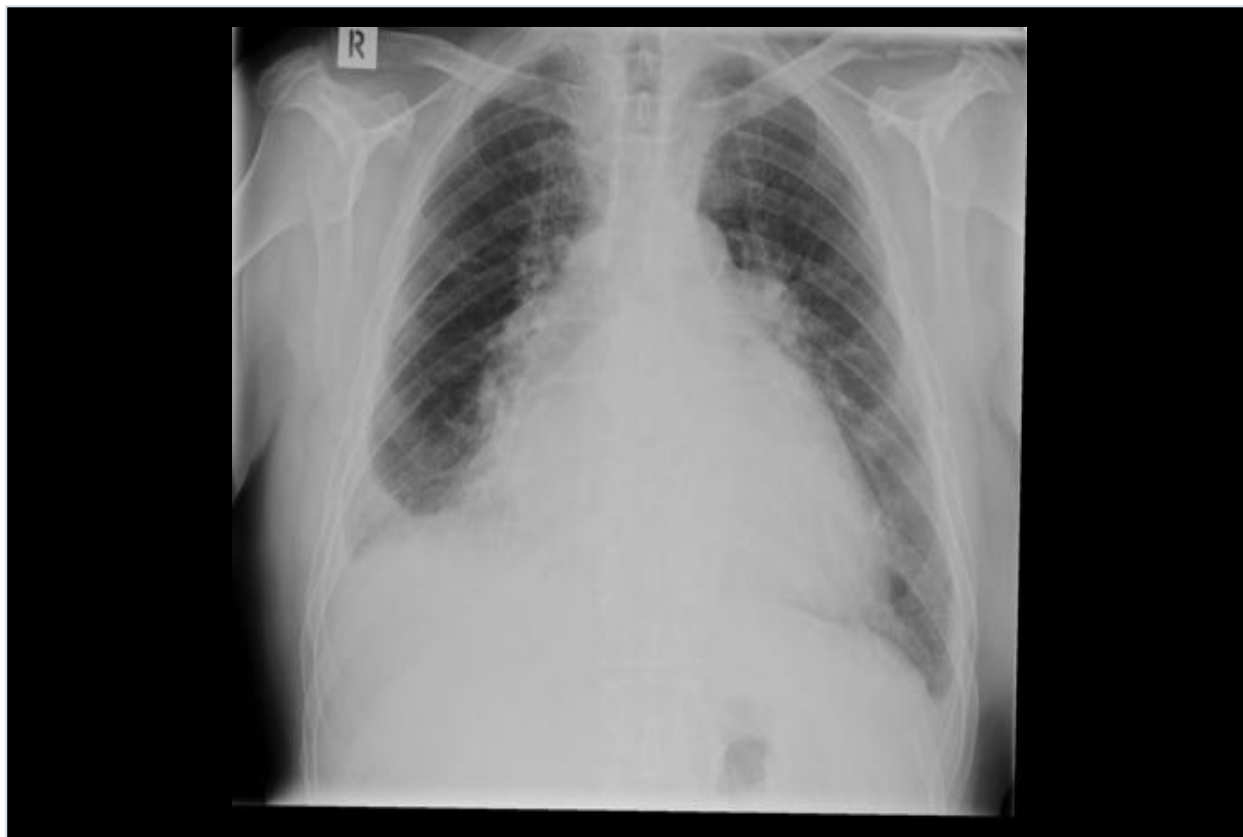

AI MODEL INFORMATION

Model	DenseNet121
Task	Multi-label chest X-ray abnormality classification
Analyzed Conditions	14
Assessment Type	AI-assisted / prototype

IMPORTANT DISCLAIMER

This report contains an AI-generated assessment intended for research and clinical decision-support purposes. It is not a definitive medical diagnosis. The results should be reviewed and interpreted by a qualified healthcare professional before any clinical decision is made.

MEDVISION AI

AI-Assisted Medical Imaging • Research Prototype