



Patient Name : **Miss. KARISHMA**
Age/Sex : 9 Yrs / Female
Contact No. : 1234567890
Ref. By. : **Dr. Bharath**

Reg/Lab No. : 26060135 / PR141387
Second Date Of Collection 1 : 17-06-2026 at 12:19 PM
Date of Report : 17-06-2026 at 03:27 PM



HISTOPATHOLOGY

METHOD: Biopsy paraffin method

BIOPSY NO: 1321/2026, H/1322/2026

NATURE OF SPECIMEN: 1) Gastric antrum 2) Gastric corpus

CLINICAL DIAGNOSIS: To rule out H. pylori infection

GROSS: Two bottles received.

Bottle labelled 1, Gastric antrum contains 3 tiny mucosa covered tissue bits, each measuring 0.2x0.2x0.2cm. Tissue all embedded.

Bottle labelled 2, Gastric corpus contains 2 tiny mucosa covered tissue bits, each measuring 0.2x0.2x0.2cm. Tissue all embedded.

MICROSCOPY: 1321/26 - Section studied from bottle labelled 1, Gastric antrum with 3 tiny mucosa covered tissue bits show gastric mucosa lined by foveolar epithelium along with antral glands. Lamina propria contains lymphoplasmacytes and congested blood vessels.

No evidence of activity / H. pylori / Intestinal metaplasia / atrophy / dysplasia / malignancy seen in the section studied.

1322/26 - Section studied from bottle labelled 2, Gastric corpus with 2 tiny mucosa covered tissue bits show gastric mucosa lined by hyperplastic foveolar epithelium along with oxyntic glands. Lamina propria contains lymphoplasmacytes and congested blood vessels.

No evidence activity / H. pylori / Intestinal metaplasia / atrophy / dysplasia / malignancy seen in the section studied.

IMPRESSION: 1) Gastric antrum 2) Gastric corpus - No definitive evidence of H. pylori gastritis / atypia / malignancy in the submitted tissue.

AyusCare Health Center



Mobile: 8880016018, e-Mail: info@ayuslab.com

Patient Name : **Miss. KARISHMA**

Age/Sex : 9 Yrs / Female

Contact No. : 1234567890

Ref. By. : **Dr. Bharath**

Reg/Lab No. : 26060135 / PR141387

Second Date Of Collection 1 : 17-06-2026 at 12:19 PM

Date of Report : 17-06-2026 at 03:27 PM



NOTE: Tissue sample will be discarded after three weeks.

IMAGE



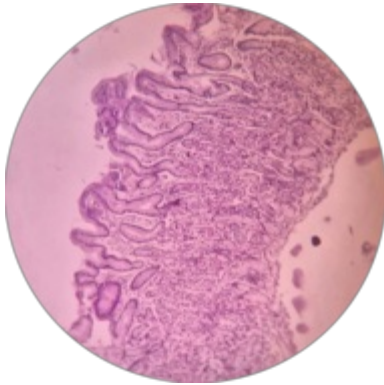

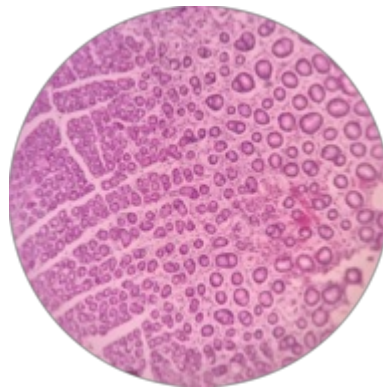

Dispatched by: Ayus Demo

**** End of Report ****

Printed by: Ayus Demo on 19-06-2026 at 10:04 AM

