



Yashvi M. Patel

Age : 21 Years

Sex : Female



UHID : 556

Apt ID : 2025252

Ref. By : Dr. Hiren Shah

Registered on:

02:31 PM 02 Dec, 2X

Reported on:

04:35 PM 02 Dec, 2X

USG Kidney



- Right Kidney :**
- Size: 9.2 × 4.1 cm (reduced for age)
 - Cortical echotexture: Increased echogenicity
 - Cortico-medullary differentiation: Poorly maintained
 - Pelvicalyceal system: Dilated (Grade II hydronephrosis)
 - Calculus: Single echogenic focus of 6 mm with posterior acoustic shadow in renal pelvis
 - Cortical thickness: Reduced (~7 mm)



- Left Kidney :**
- Size: 11.0 × 4.8 cm
 - Cortical echotexture: Normal
 - Cortico-medullary differentiation: Preserved
 - Pelvicalyceal system: Not dilated
 - No evidence of calculus or focal lesion



- U. B. :**
- Well distended
 - Wall thickness normal
 - No intraluminal calculus or mass
 - Post-void residual urine: Mildly increased (~80 ml)

- Impression :**
- Right renal calculus with Grade II hydronephrosis
 - Features suggestive of chronic medical renal disease (right side)
 - Left kidney appears normal



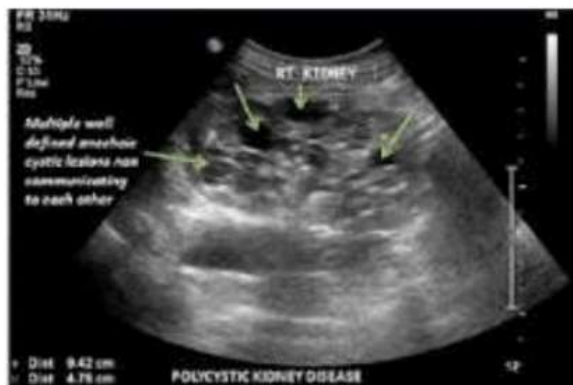

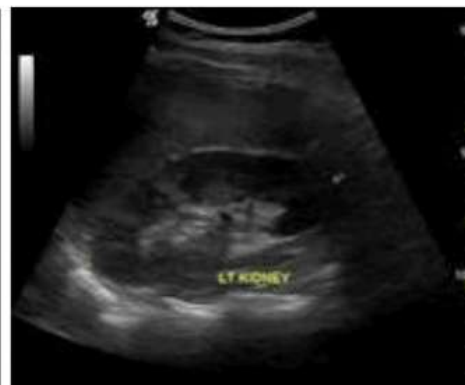

Thanks for Reference

****End of Report****

H. Odhavani

Radiologic Technologists
(MSC, PGDM)

Dr. Payal Shah

Dr. Payal Shah
(MD, Radiologist)

Dr. Vimal Shah

Dr. Vimal Shah
(MD, Radiologist)

