

NON-REFERABLE DR — LOCAL PHC MONITORING (Grade 1)

Patient ID: PAT-01 | PHC ID: PHC-01 | Date/Time: 2026-09-04 23:36:12

ICDR Severity Grade : 1: Mild DR
Calibrated Confidence: 40.3%
Diabetic Macula Edema (DME) Risk : true
Triage Decision : Local PHC

QUANTITATIVE LESION COUNTS

Microaneurysms (MAs) : 0
Hemorrhages : 0
Hard Exudates Area % : 0.07%
Neovascularization : Absent

Dual-Layer Grad-CAM Attribution + Multi-Color Lesion Mask Overlay



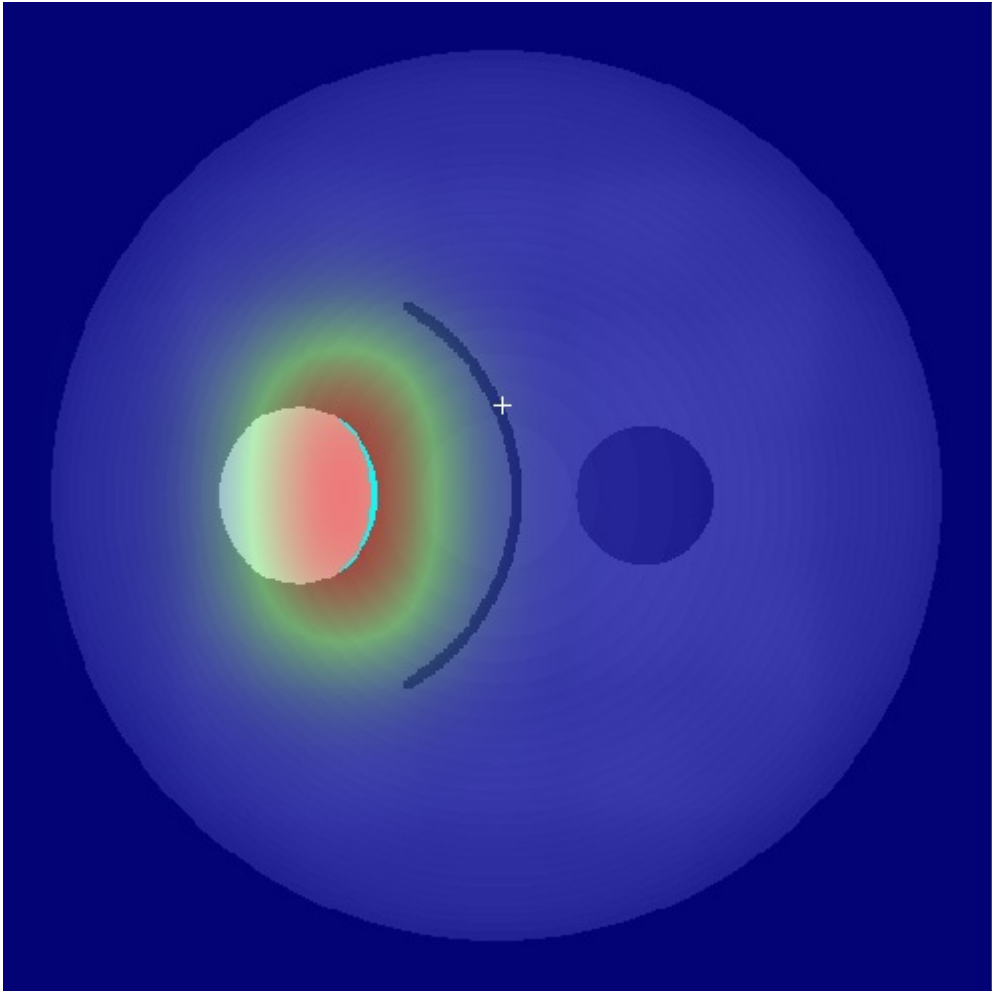

Legend: Yellow = Microaneurysms | Red = Hemorrhages | Cyan = Hard Exudates | Magenta = Neovascularization | White + = Fovea