

REFERABLE DR DETECTED — URGENT OPHTHALMOLOGIST REVIEW
(Grade 2)

Patient ID: PAT-05 | PHC ID: PHC-01 | Date/Time: 2026-09-04 23:36:41

ICDR Severity Grade : 2: Moderate DR
Calibrated Confidence: 44.9%
Diabetic Macula Edema (DME) Risk : true
Triage Decision : District Hub Queue

QUANTITATIVE LESION COUNTS

Microaneurysms (MAs) : 2
Hemorrhages : 0
Hard Exudates Area % : 0.46%
Neovascularization : Absent

Dual-Layer Grad-CAM Attribution + Multi-Color Lesion Mask Overlay



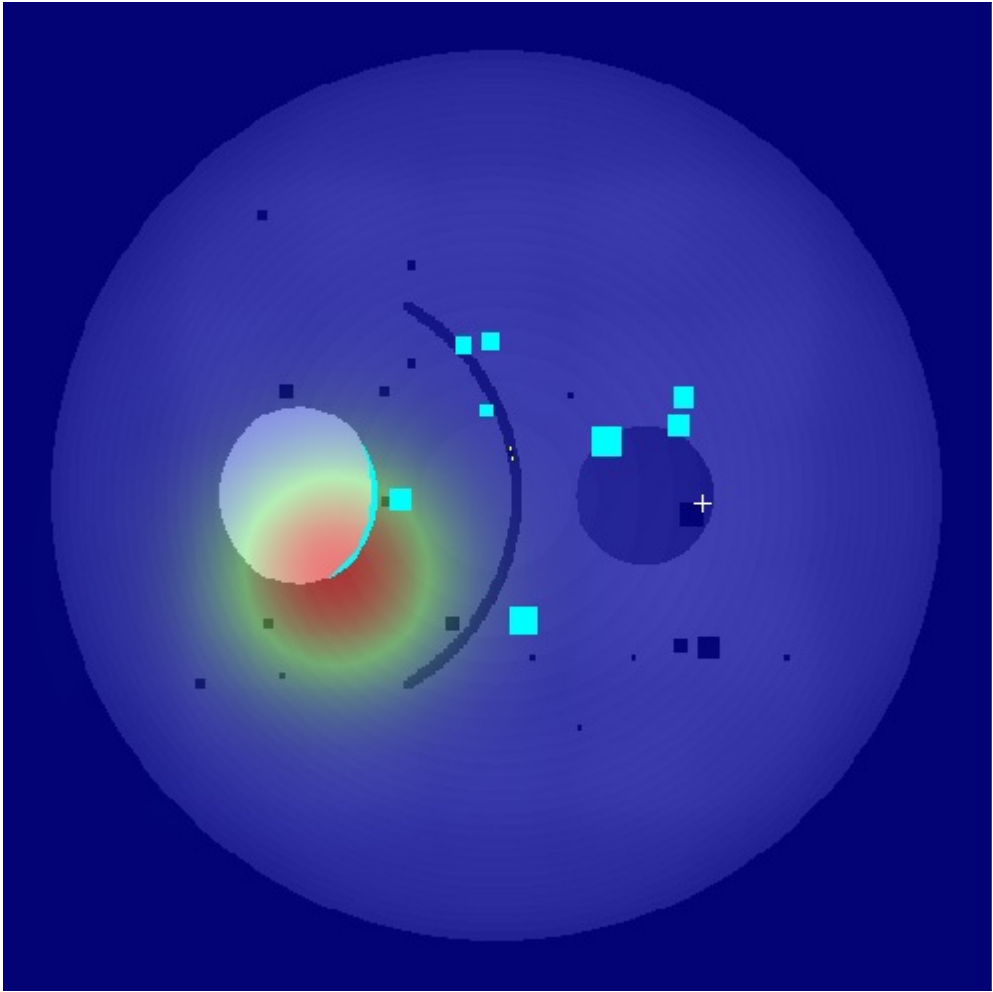

Legend: Yellow = Microaneurysms | Red = Hemorrhages | Cyan = Hard Exudates | Magenta = Neovascularization | White + = Fovea