

REFERABLE DR DETECTED — URGENT OPHTHALMOLOGIST REVIEW
(Grade 2)

Patient ID: PAT-07 | PHC ID: PHC-01 | Date/Time: 2026-09-04 23:36:49

ICDR Severity Grade : 2: Moderate DR
Calibrated Confidence: 45.0%
Diabetic Macula Edema (DME) Risk : true
Triage Decision : District Hub Queue

QUANTITATIVE LESION COUNTS

Microaneurysms (MAs) :	1
Hemorrhages :	0
Hard Exudates Area % :	0.27%
Neovascularization :	Absent

Dual-Layer Grad-CAM Attribution + Multi-Color Lesion Mask Overlay



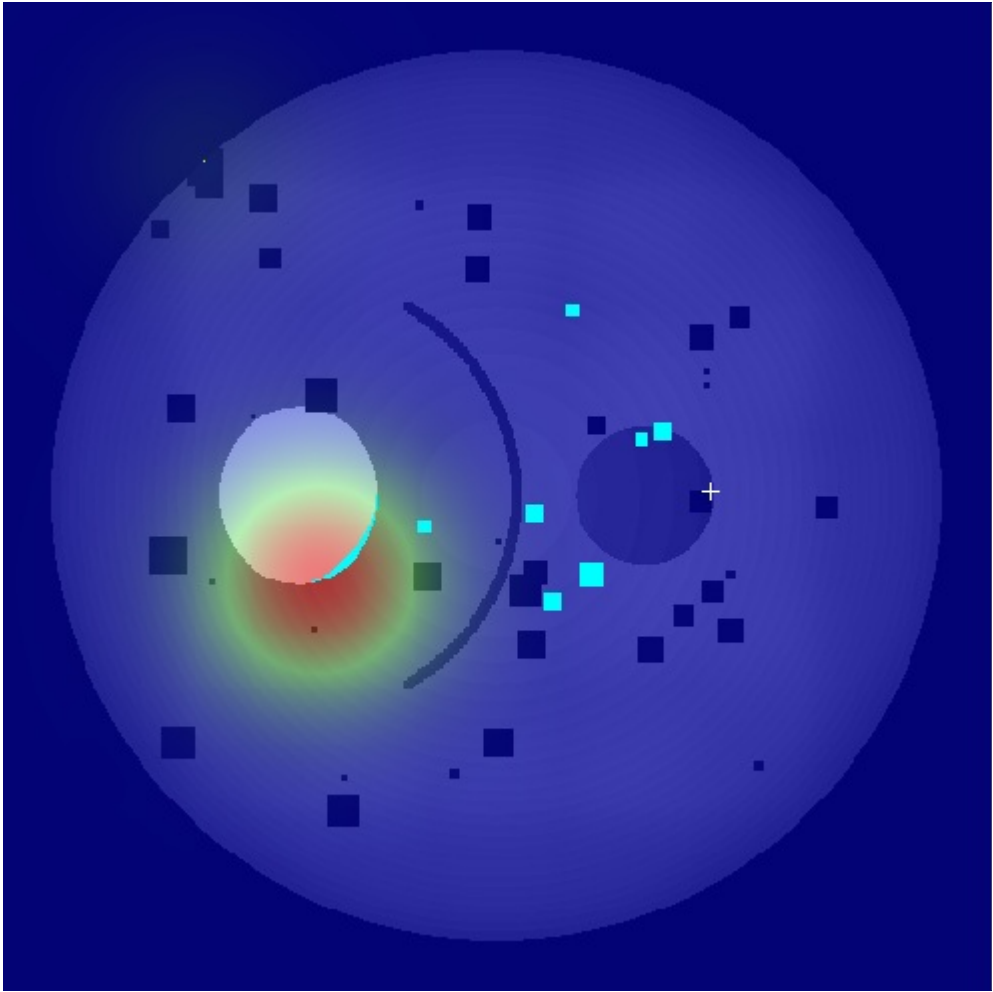

Legend: Yellow = Microaneurysms | Red = Hemorrhages | Cyan = Hard Exudates | Magenta = Neovascularization | White + = Fovea