

REFERABLE DR DETECTED — URGENT OPHTHALMOLOGIST REVIEW
(Grade 2)

Patient ID: PAT-09 | PHC ID: PHC-01 | Date/Time: 2026-09-04 23:36:57

ICDR Severity Grade : 2: Moderate DR
Calibrated Confidence: 45.3%
Diabetic Macula Edema (DME) Risk : true
Triage Decision : District Hub Queue

QUANTITATIVE LESION COUNTS

Microaneurysms (MAs)	: 6
Hemorrhages	: 0
Hard Exudates Area %	: 0.66%
Neovascularization	: Absent

Dual-Layer Grad-CAM Attribution + Multi-Color Lesion Mask Overlay



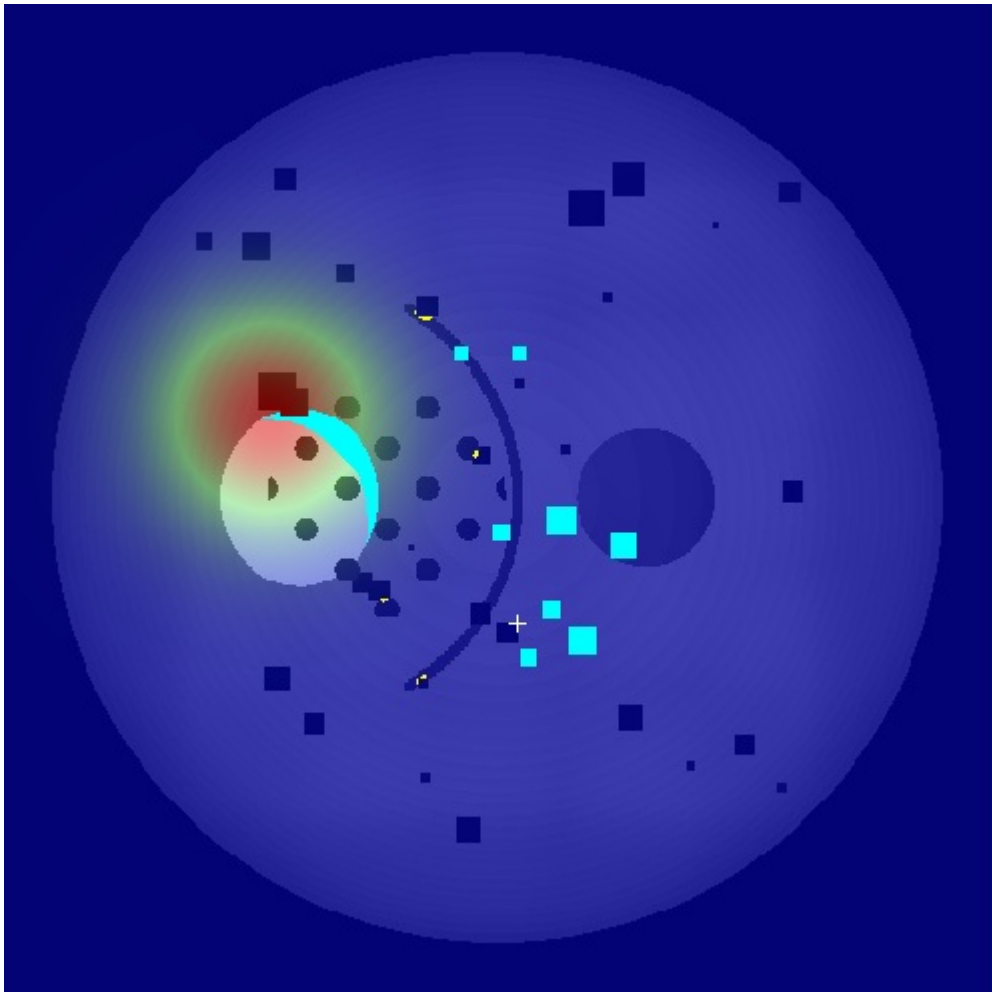

Legend: Yellow = Microaneurysms | Red = Hemorrhages | Cyan = Hard Exudates | Magenta = Neovascularization | White + = Fovea