

# NON-REFERABLE DR — LOCAL PHC MONITORING (Grade 1)

Patient ID: PAT-2026-8841 | PHC ID: PHC-RURAL-042 | Date/Time: 2026-09-04 23:38:42

ICDR Severity Grade : 1: Mild DR  
Calibrated Confidence: 40.3%  
Diabetic Macula Edema (DME) Risk : true  
Triage Decision : Local PHC

## QUANTITATIVE LESION COUNTS

Microaneurysms (MAs) : 0  
Hemorrhages : 0  
Hard Exudates Area % : 0.07%  
Neovascularization : Absent

Dual-Layer Grad-CAM Attribution + Multi-Color Lesion Mask Overlay



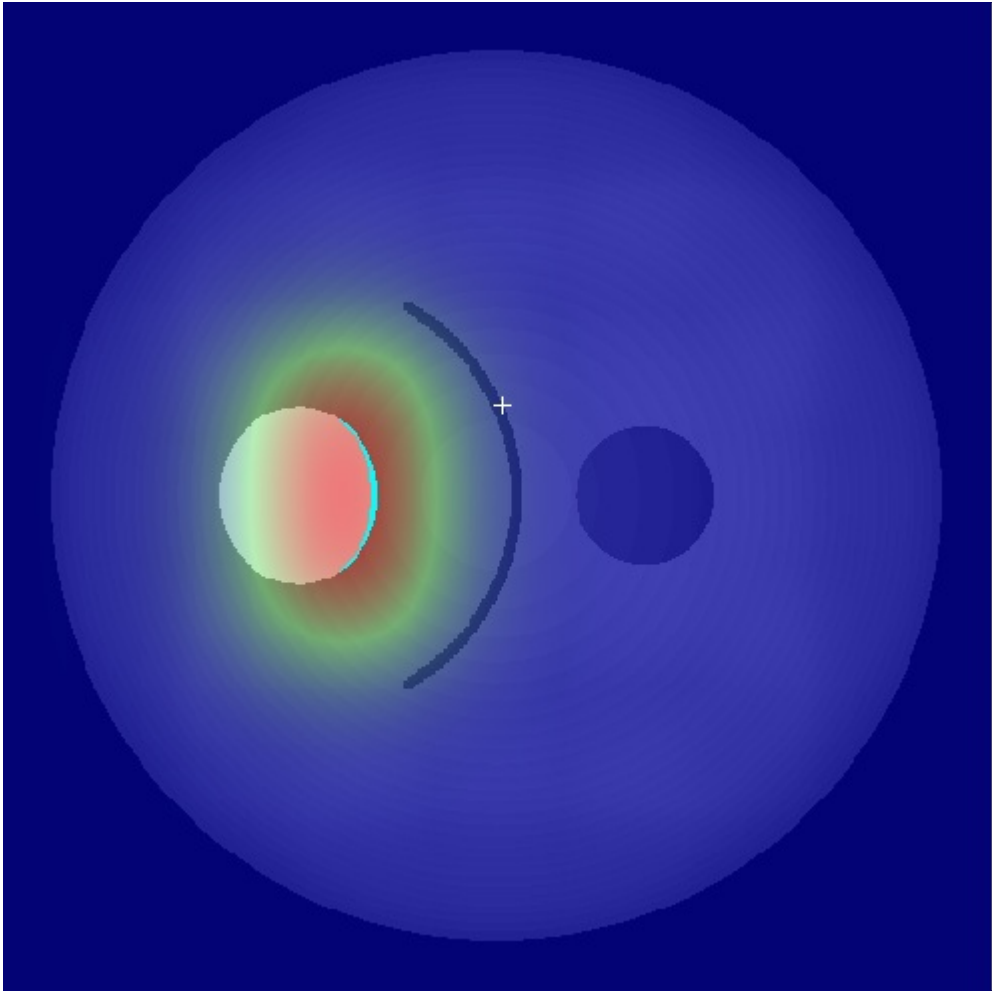

Legend: Yellow = Microaneurysms | Red = Hemorrhages | Cyan = Hard Exudates | Magenta = Neovascularization | White + = Fovea