

REFERABLE DR DETECTED — URGENT OPHTHALMOLOGIST REVIEW
(Grade 2)

Patient ID: PAT-TEST-001 | PHC ID: PHC-RURAL-12 | Date/Time: 2026-09-05 01:00:52

ICDR Severity Grade : 2: Moderate DR
Calibrated Confidence: 53.0%
Diabetic Macula Edema (DME) Risk : true
Triage Decision : District Hub Queue

QUANTITATIVE LESION COUNTS

Microaneurysms (MAs)	: 14
Hemorrhages	: 8
Hard Exudates Area %	: 1.45%
Neovascularization	: Absent

Dual-Layer Grad-CAM Attribution + Multi-Color Lesion Mask Overlay



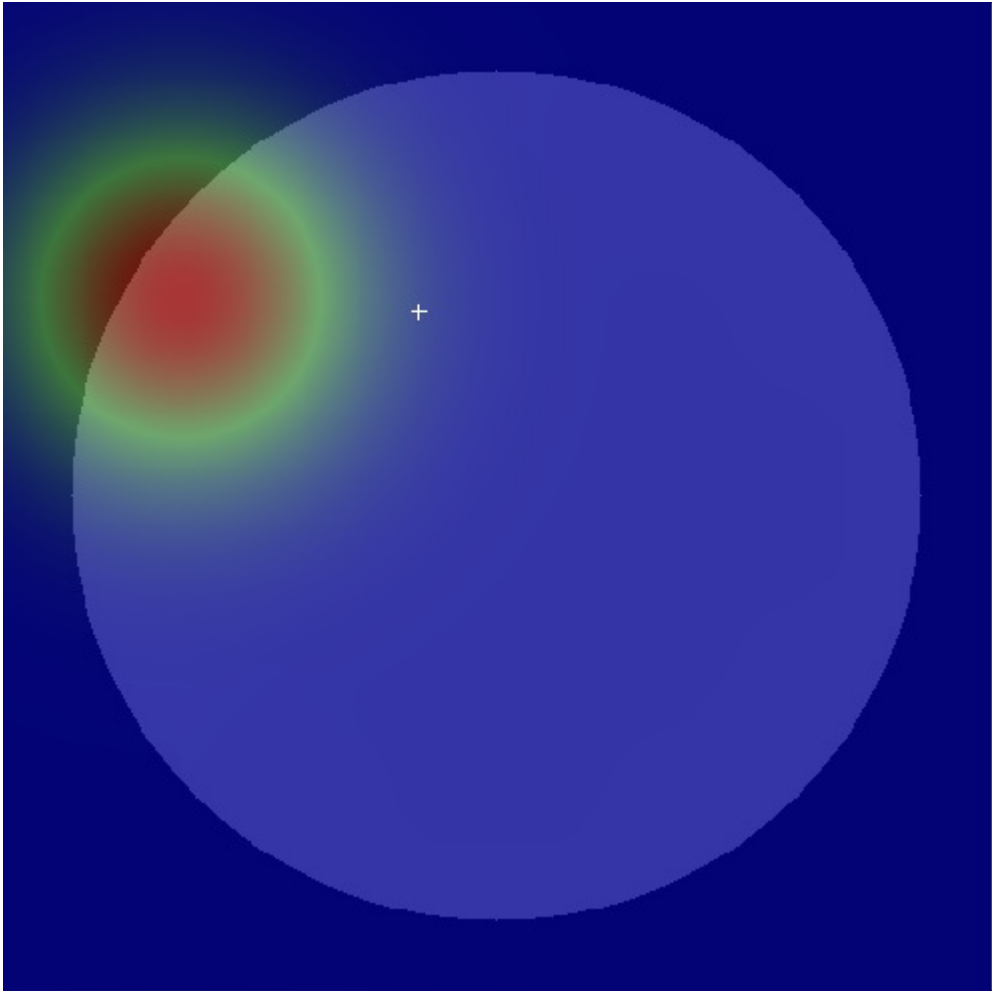

Legend: Yellow = Microaneurysms | Red = Hemorrhages | Cyan = Hard Exudates | Magenta = Neovascularization | White + = Fovea