

REFERABLE DR DETECTED — URGENT OPHTHALMOLOGIST REVIEW
(Grade 4)

Patient ID: PAT-2026-8841 | PHC ID: PHC-RURAL-042 | Date/Time: 2026-09-05 03:11:35

ICDR Severity Grade : 4: Proliferative DR (PDR)
Calibrated Confidence: 69.8%
Diabetic Macula Edema (DME) Risk : false
Triage Decision : District Hub Queue

QUANTITATIVE LESION COUNTS

Microaneurysms (MAs) :	0
Hemorrhages :	0
Hard Exudates Area % :	0.00%
Neovascularization :	Absent

Dual-Layer Grad-CAM Attribution + Multi-Color Lesion Mask Overlay



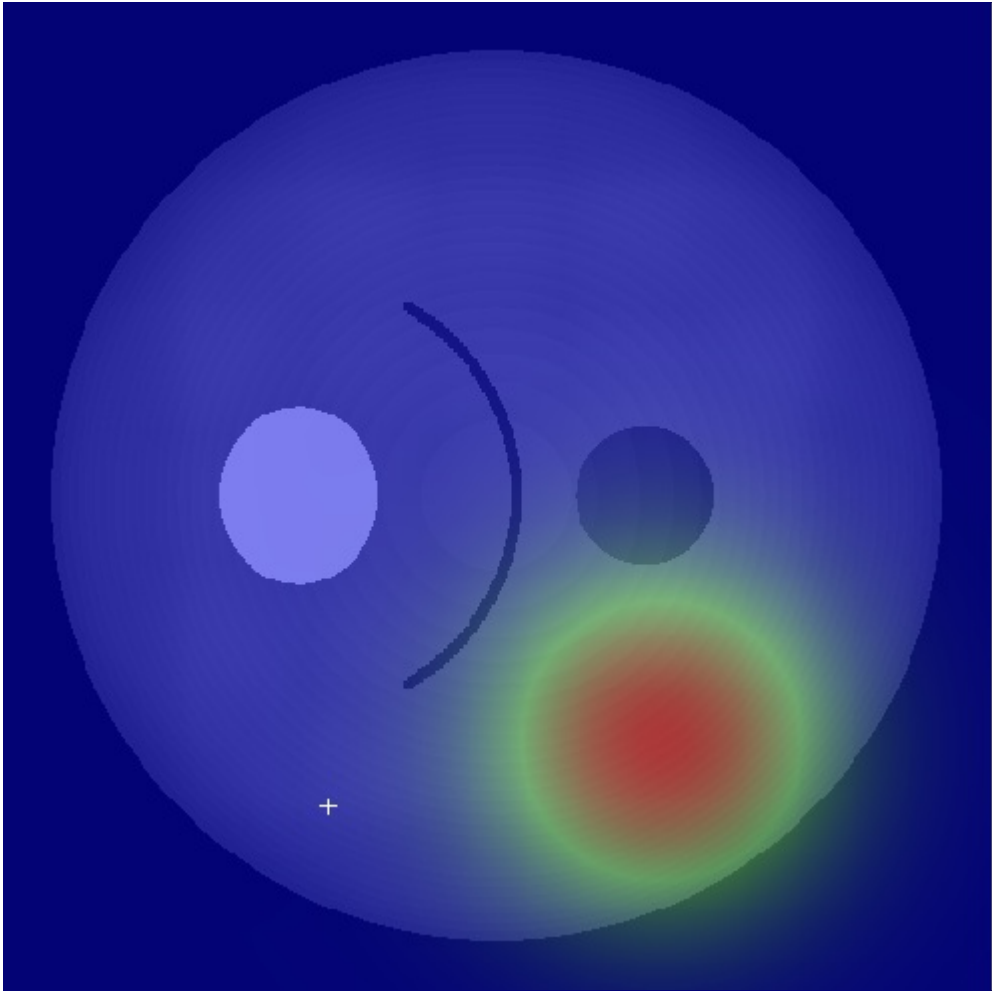

Legend: Yellow = Microaneurysms | Red = Hemorrhages | Cyan = Hard Exudates | Magenta = Neovascularization | White + = Fovea