

NON-REFERABLE DR — LOCAL PHC MONITORING (Grade 0)

Patient ID: PAT-TEST-2026 | PHC ID: PHC-RURAL-042 | Date/Time: 2026-09-05 02:40:52

ICDR Severity Grade : 0: No DR (Normal)
Calibrated Confidence: 51.9%
Diabetic Macula Edema (DME) Risk : false
Triage Decision : Local PHC

QUANTITATIVE LESION COUNTS

Microaneurysms (MAs)	: 0
Hemorrhages	: 0
Hard Exudates Area %	: 0.00%
Neovascularization	: Absent

Dual-Layer Grad-CAM Attribution + Multi-Color Lesion Mask Overlay



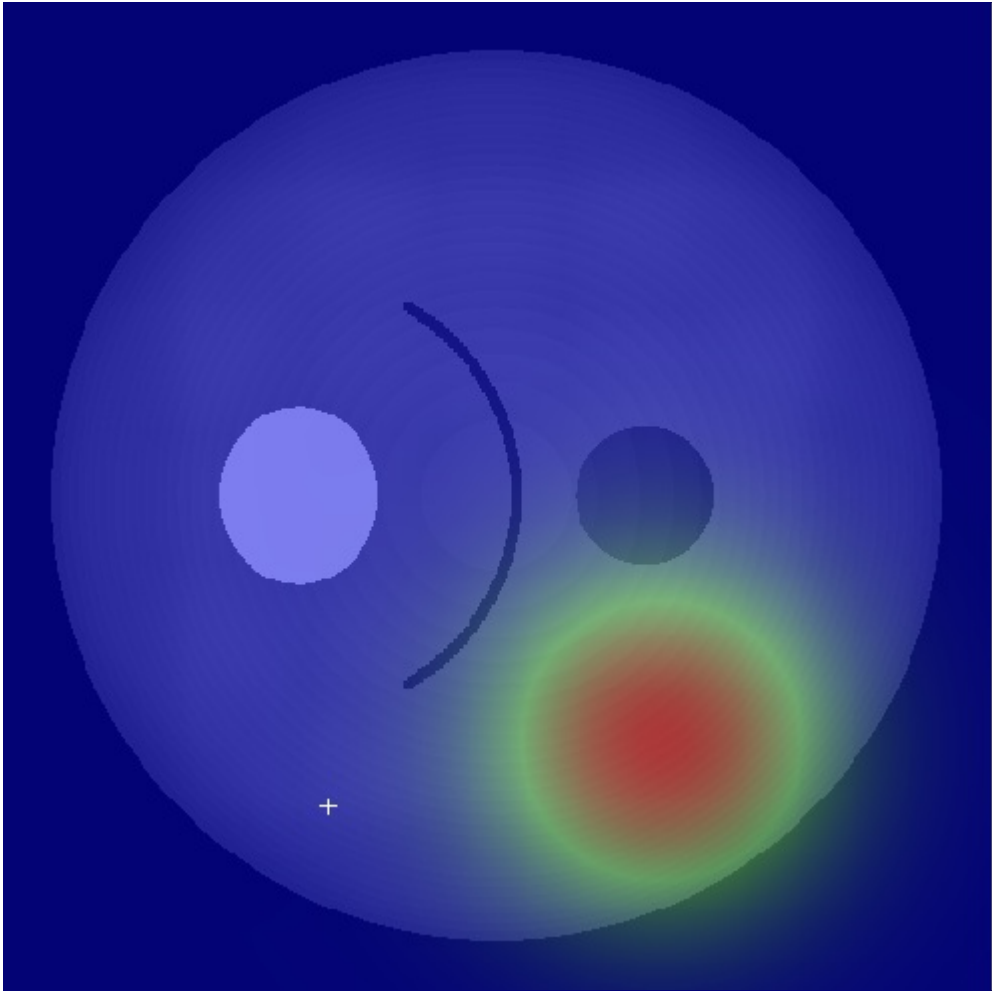

Legend: Yellow = Microaneurysms | Red = Hemorrhages | Cyan = Hard Exudates | Magenta = Neovascularization | White + = Fovea