

# NON-REFERABLE DR — LOCAL PHC MONITORING (Grade 0)

Patient ID: PT-001 | PHC ID: reports | Date/Time: 2026-09-05 03:33:50

ICDR Severity Grade : 0: No DR (Normal)  
Calibrated Confidence: 67.2%  
Diabetic Macula Edema (DME) Risk : false  
Triage Decision : Local PHC

QUANTITATIVE LESION COUNTS

---

Microaneurysms (MAs) : 0  
Hemorrhages : 0  
Hard Exudates Area % : 0.00%  
Neovascularization : Absent

Dual-Layer Grad-CAM Attribution + Multi-Color Lesion Mask Overlay



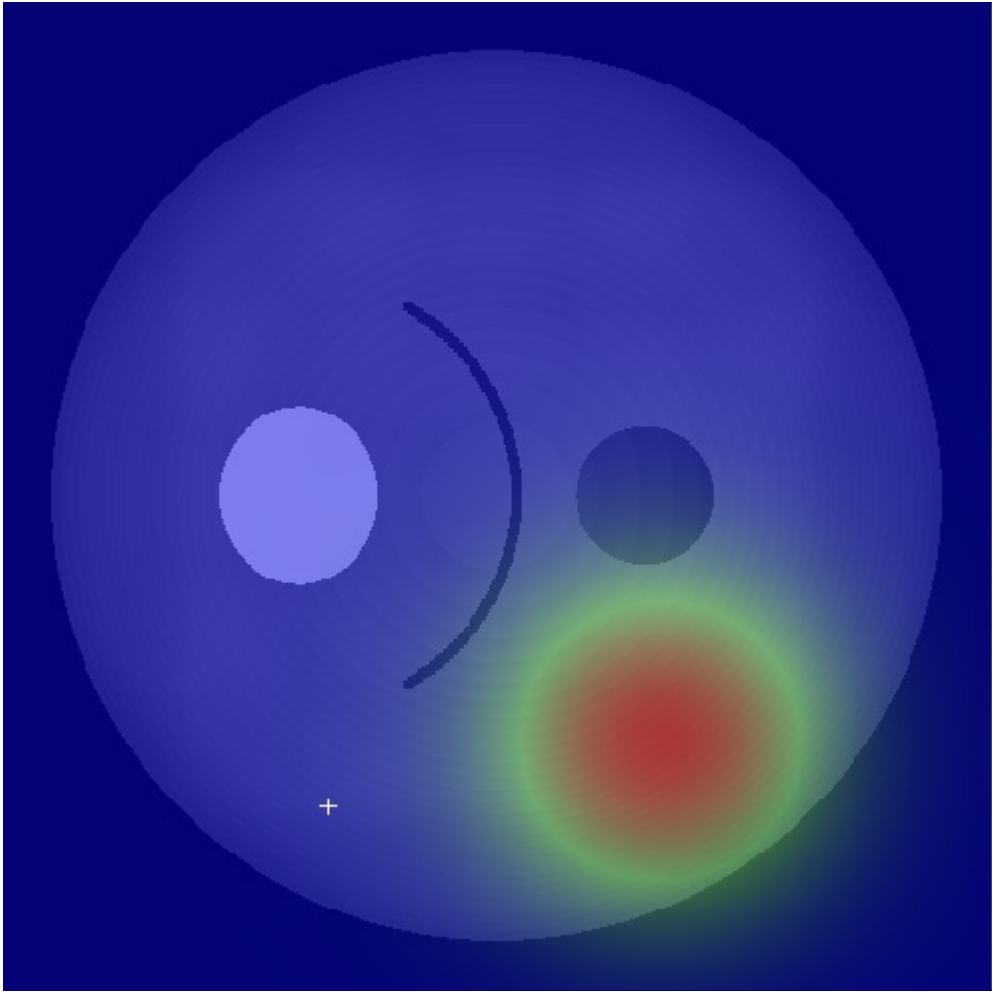

Legend: Yellow = Microaneurysms | Red = Hemorrhages | Cyan = Hard Exudates | Magenta = Neovascularization | White + = Fovea