

Retinal Diseases Diagnosis Reports

Cataracts, Diabetic Retinopathy, Diabetic Macular Edema

Date: Mar-11-2023

Shaik Reshma (+91 8328597154)

Patient Details

Name : Test_DR_Severity
Gender : Male
Age : 00
Mobile : 0000000000
Email Id : skns.cse@gmail.com
Address : Test Address

Diagnosis Report

Type of Test : Retinopathy Diagnosis: Severity Level Test
Diagnosis Result : Retinopathy Positive - Moderate DR
Observations : Complications noted - Higher Micro Aneurysms & Minimal Exudates found
Recommendation : Use Lubimol Eye drops twice a day

Scan Image



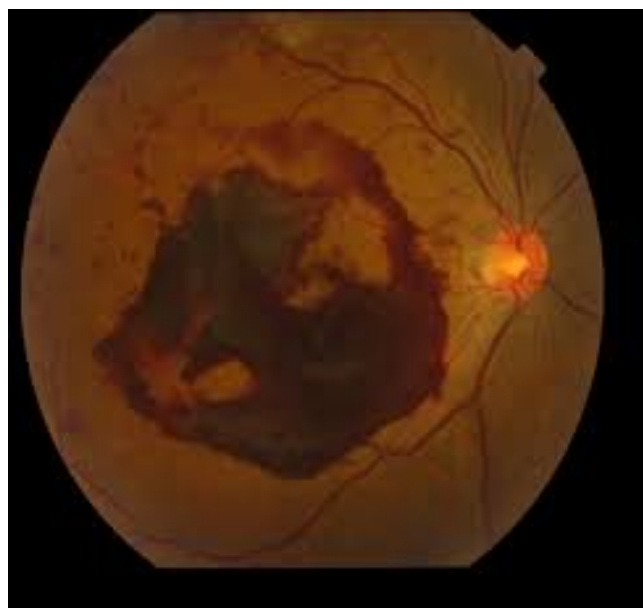

Date: Mar-11-2023

Shaik Reshma (+91 8328597154)

CLAHE Processed Image



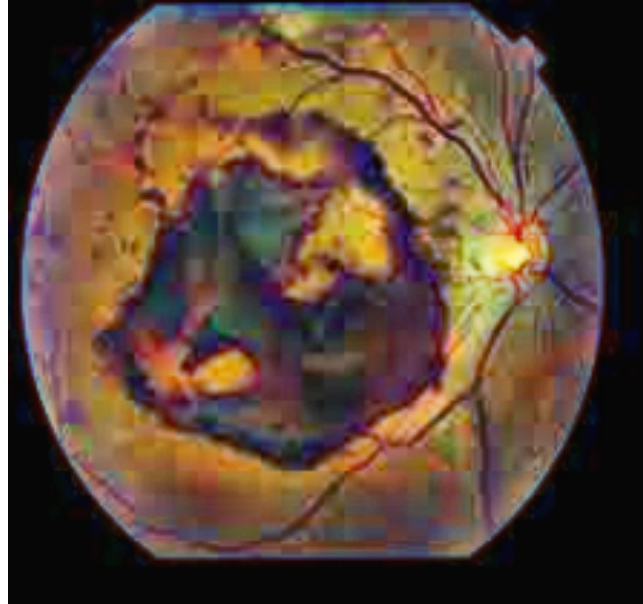

Cascaded Global Context Attention Grad-CAM Visualization



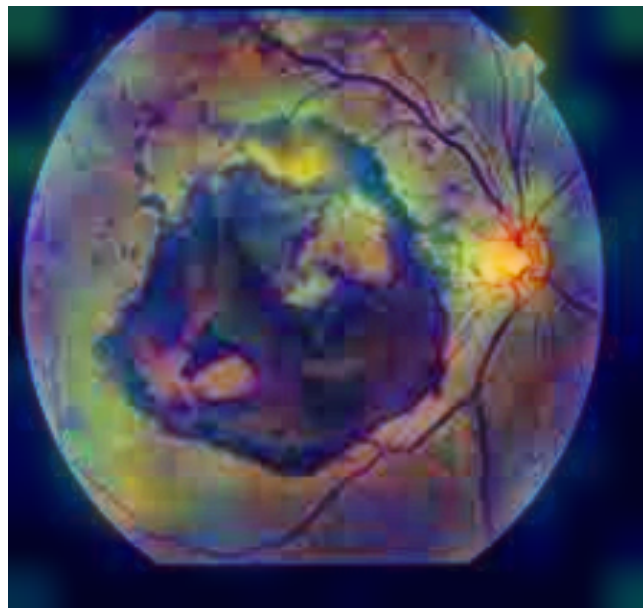

Note: Correlate the information provided clinically, Write to 'rhd.reports@gmail.com' for any queries.