Annotated lesions



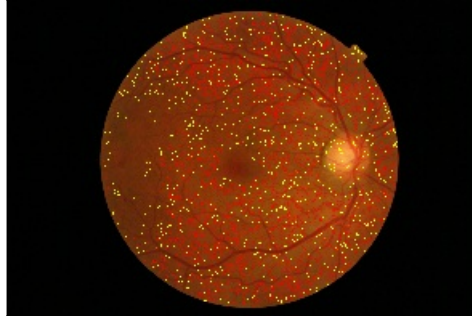

Grad-CAM attention



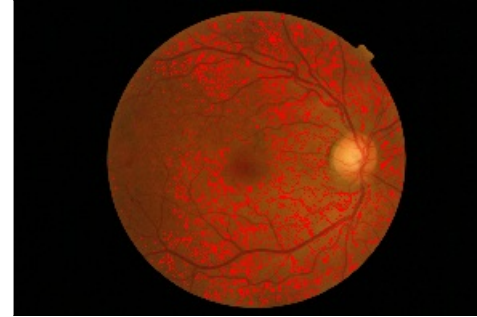

Proliferative DR detected (ICDR level 4). Referable — recommend ophthalmologist follow-up urgently, within 1 week. Evidence: 3207 microaneurysm(s), 4826 hemorrhage(s), suspected neovascularization.