Annotated lesions



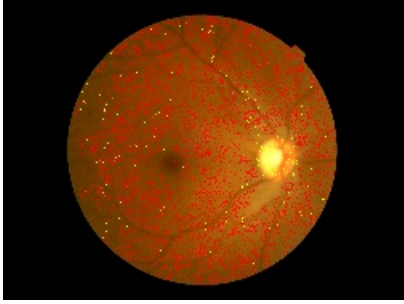

Grad-CAM attention



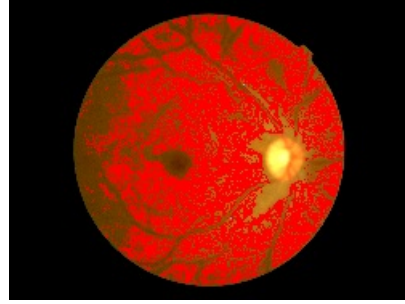

Proliferative DR detected (ICDR level 4). Referable — recommend ophthalmologist follow-up urgently, within 1 week. Evidence: 766 microaneurysm(s), 1150 hemorrhage(s), hard exudates covering 0.0% of field, suspected neovascularization.