Annotated lesions



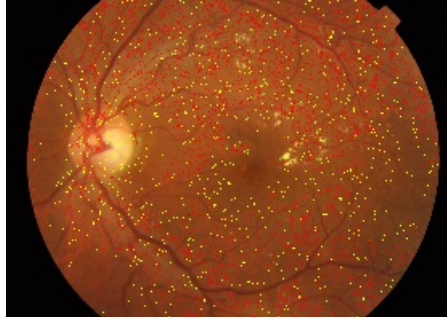

Grad-CAM attention



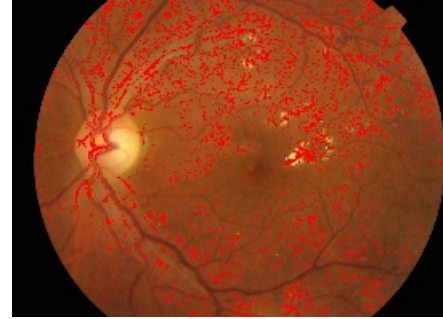

Proliferative DR detected (ICDR level 4). Referable — recommend ophthalmologist follow-up urgently, within 1 week. Evidence: 4433 microaneurysm(s), 8125 hemorrhage(s), hard exudates covering 0.0% of field, suspected neovascularization.