Annotated lesions



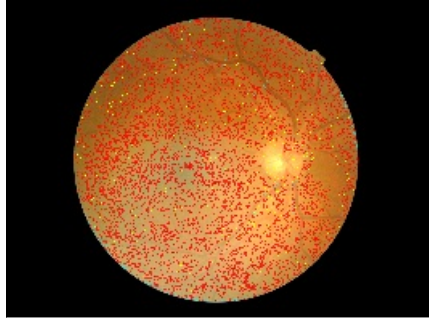

Grad-CAM attention



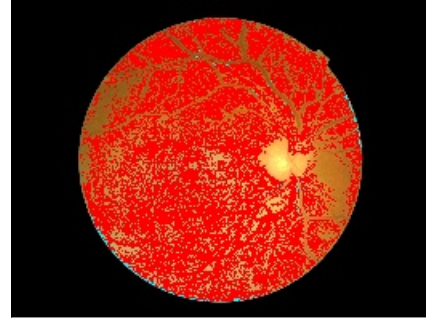

Proliferative DR detected (ICDR level 4). Referable — recommend ophthalmologist follow-up urgently, within 1 week. Evidence: 1081 microaneurysm(s), 894 hemorrhage(s), hard exudates covering 0.4% of field, suspected neovascularization.