

CLINIQUE MOUZAIA

Tel/Fax: 025373768

contact@clinic-mouzaia.com

41 Rue Attab Ameur, Mouzaia
Blida



Nom:

Prénom:

Âge:

EXAMEN COLPOSCOPIQUE

DDR:

Médecin traitant:

Le:

Parité:

Antécédents:

Indication:

Sans Prep.

Ac. Acet.

Lugol

Vagin

Conclusion:

Conduite à tenir:



épithélium
pavimenteux normal



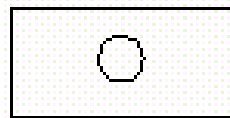

orifices glandulaires



épithélium
cylindrique



acidophilie



punctuation



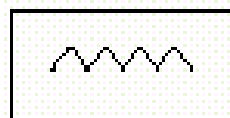

zone papillaire
ou micropapillaire



mosaïque



érosion



nnnnnnn vaisseaux atypiques



leucoplasie



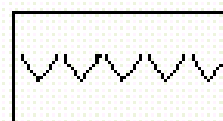

colpite



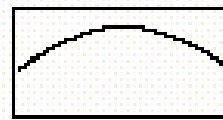

contour net
au lugol



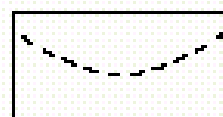

contour flou
au lugol



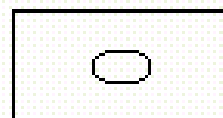

orifice externe



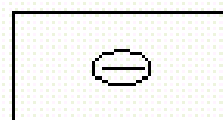

jonction non vue
dans l'endocol



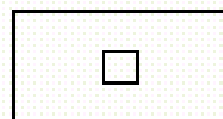

biopsie