

CLINIQUE MOUZAIA

Tel/Fax: 025373768

contact@clinic-mouzaia.com

41 Rue Attab Ameer, Mouzaia
Blida



Nom:

Prénom:

Âge:

EXAMEN COLPOSCOPIQUE

DDR:

Médecin traitant:

Le:

Parité:

Antécédents:

Indication:

Sans Prep.

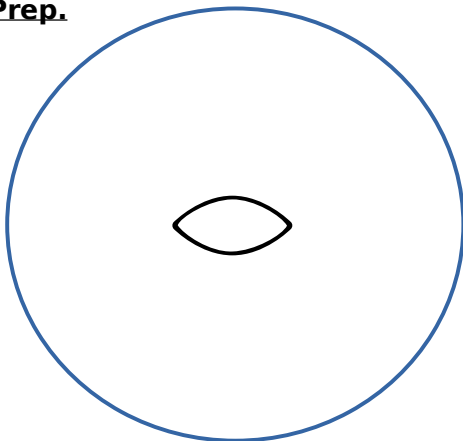

Ac. Acet.

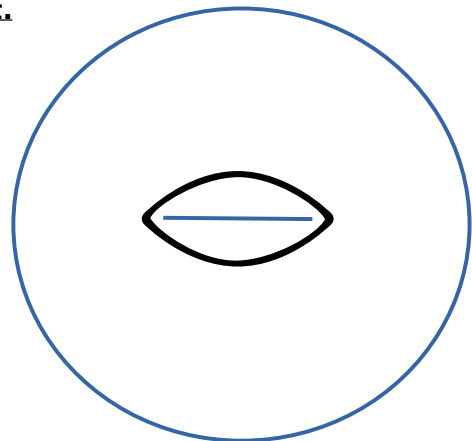

Lugol

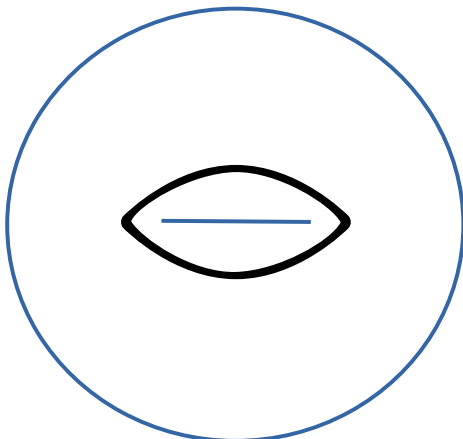

Vagin

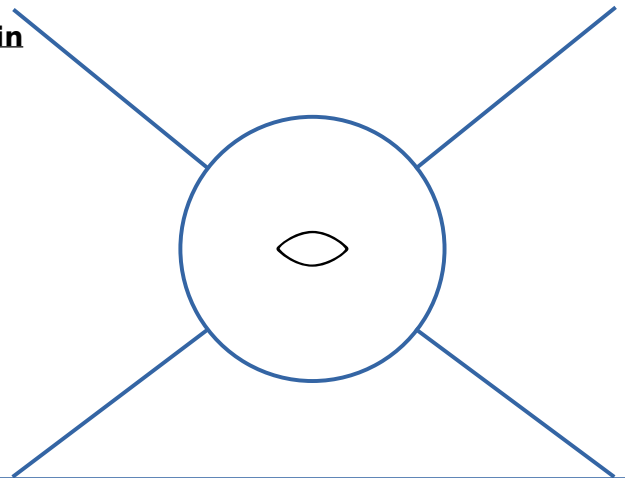

Conclusion:

Conduite à tenir:



épithélium
pavimenteux normal

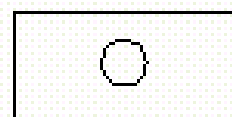

orifices glandulaires



épithélium
cylindrique



acidophilie



punctuation

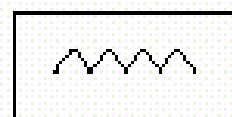

zone papillaire
ou micropapillaire



mosaïque



érosion

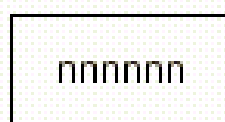

vaisseaux atypiques



leucoplasie

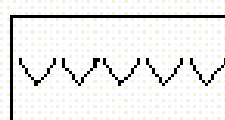

colpite

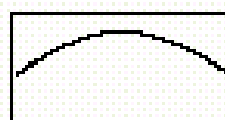

contour net
au lugol

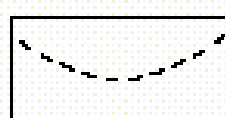

contour flou
au lugol

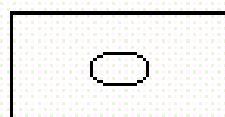

orifice externe

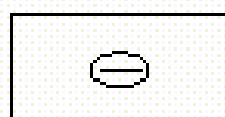

jonction non vue
dans l'endocol

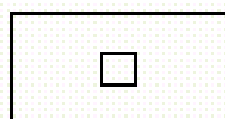

biopsie