From the retinal scan region to OCT slices

(a) Location in the eye



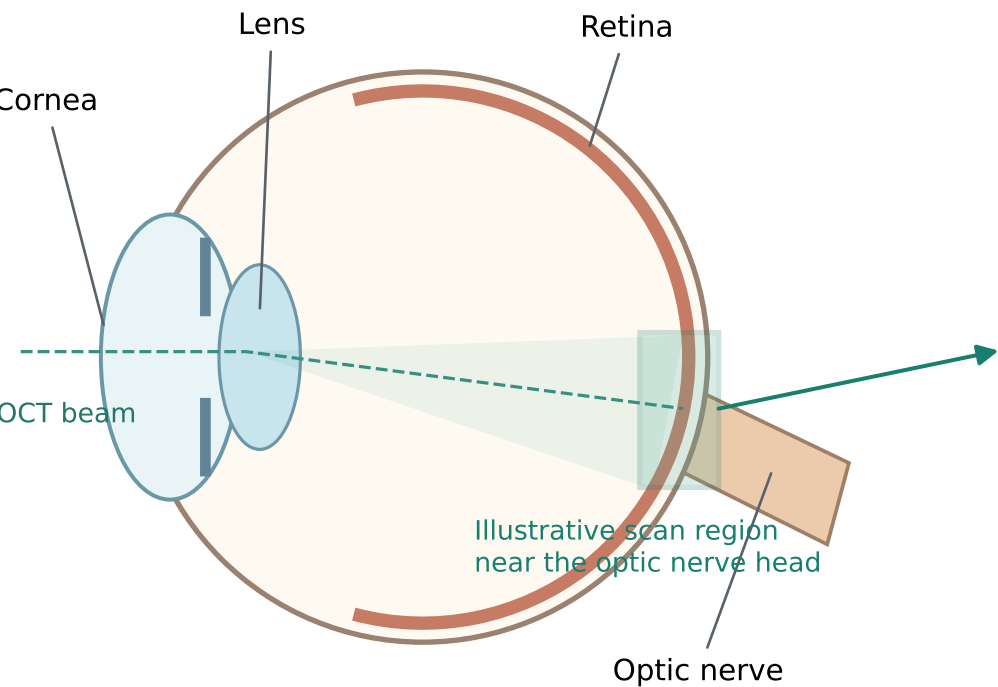

(b) Acquired OCT voxel block



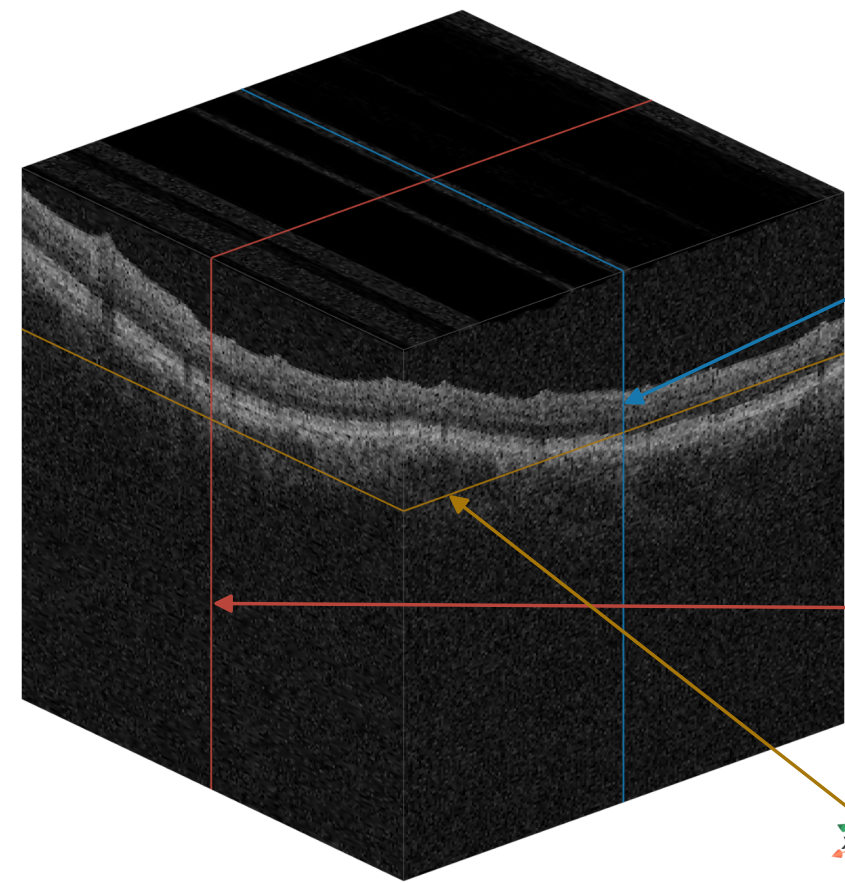

X, Y: lateral scan coordinates
Z: depth into the retinal tissue

(c) Sections of the same block
YZ | X = 100



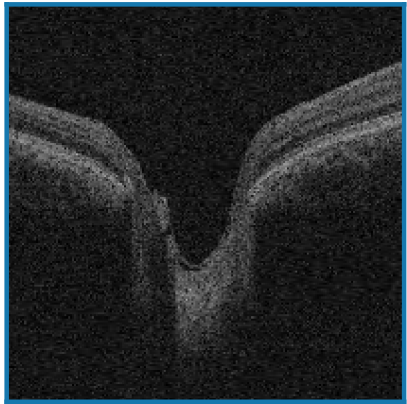

XZ | Y = 100



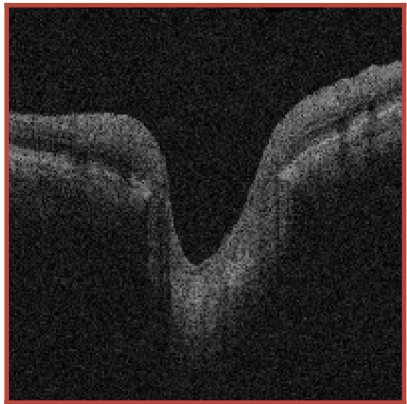

XY | Z = 60



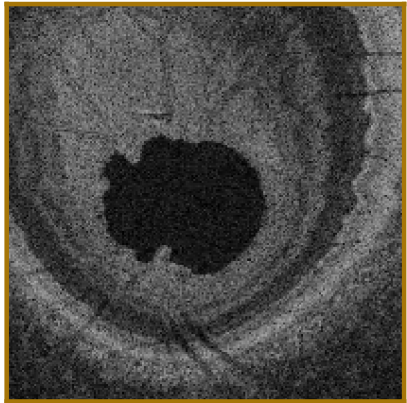

The OCT block covers a small retinal region, not the whole eye.

Eye drawing: anatomical schematic, not patient-specific registration.
Block and slices: original Harvard-GF voxel intensities; voxel units, not millimeters.