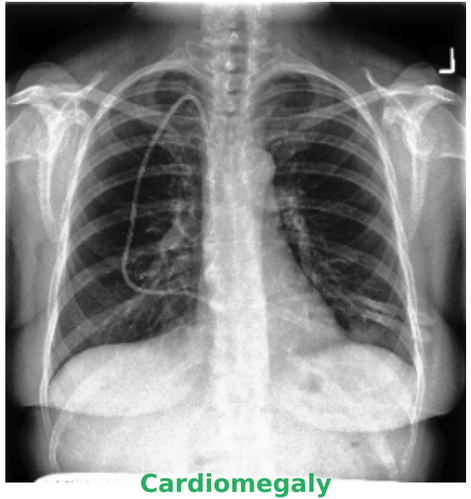
Sample Chest X-ray Images: Positive vs Negative Cases

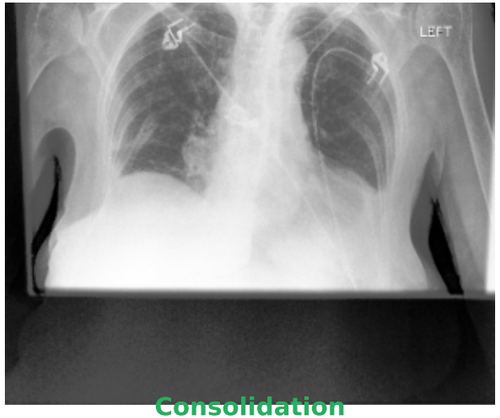
Cardiomegaly (Positive)



Edema (Positive)



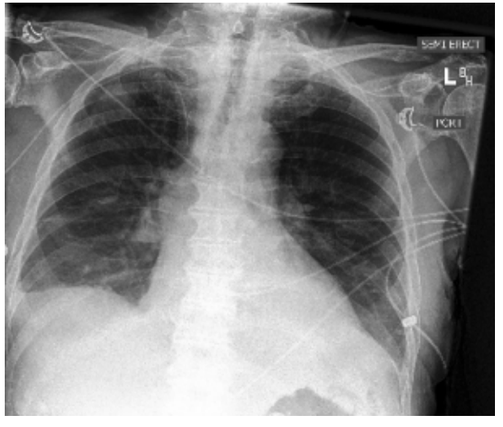
Consolidation (Positive)



Atelectasis (Positive)



Pleural Effusion (Positive)



Cardiomegaly (Negative)



Edema (Negative)



Consolidation (Negative)



Atelectasis (Negative)



Pleural Effusion (Negative)

