LF 1



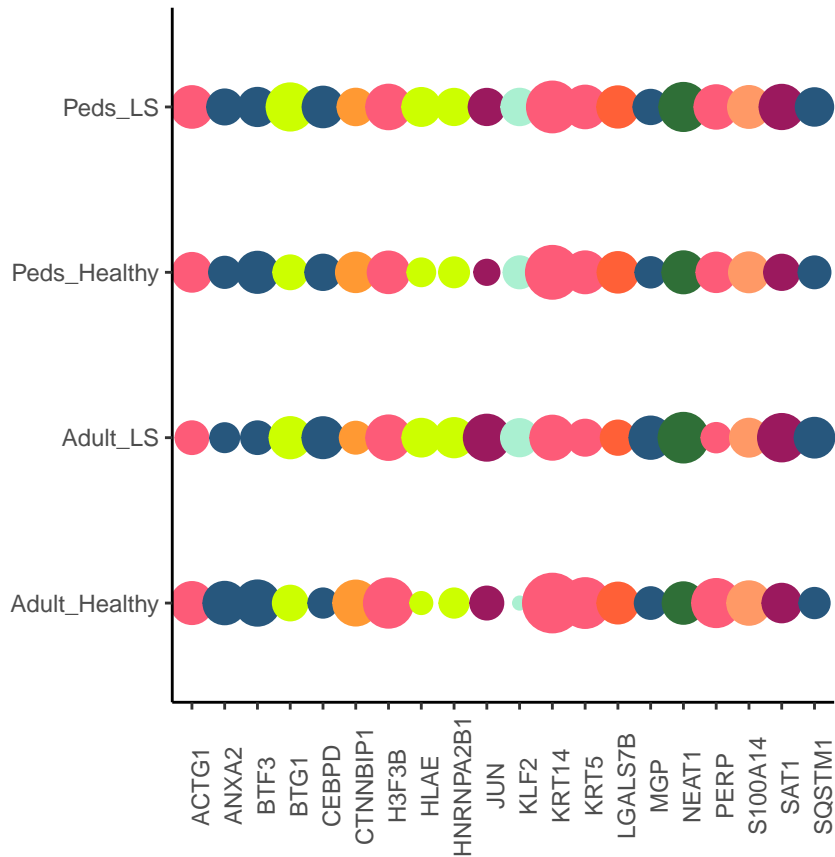

cluster

- Basal_Keratinocytes
- Eccrine
- Endothelial
- Fibroblasts
- Follicular_Keratinocytes
- Granular_Keratinocytes
- Keratinocytes
- Macrophages
- Smooth_Muscle