

**Patient Info**  
Id : 2401165418  
Name : veerpal  
Age : 23  
Gender : Male  
Device ID : Dr.Cardio/232-335B

**Comments**

HR: 69/min  
R(II): 0.39mV  
RR: 868ms  
PR: 104ms  
QRS: 87ms  
QT: 348ms  
QTc: 377ms  
QT/QTc: 0.92

\_\_\_\_\_  
Patient Sign

\_\_\_\_\_  
Dr. Sign



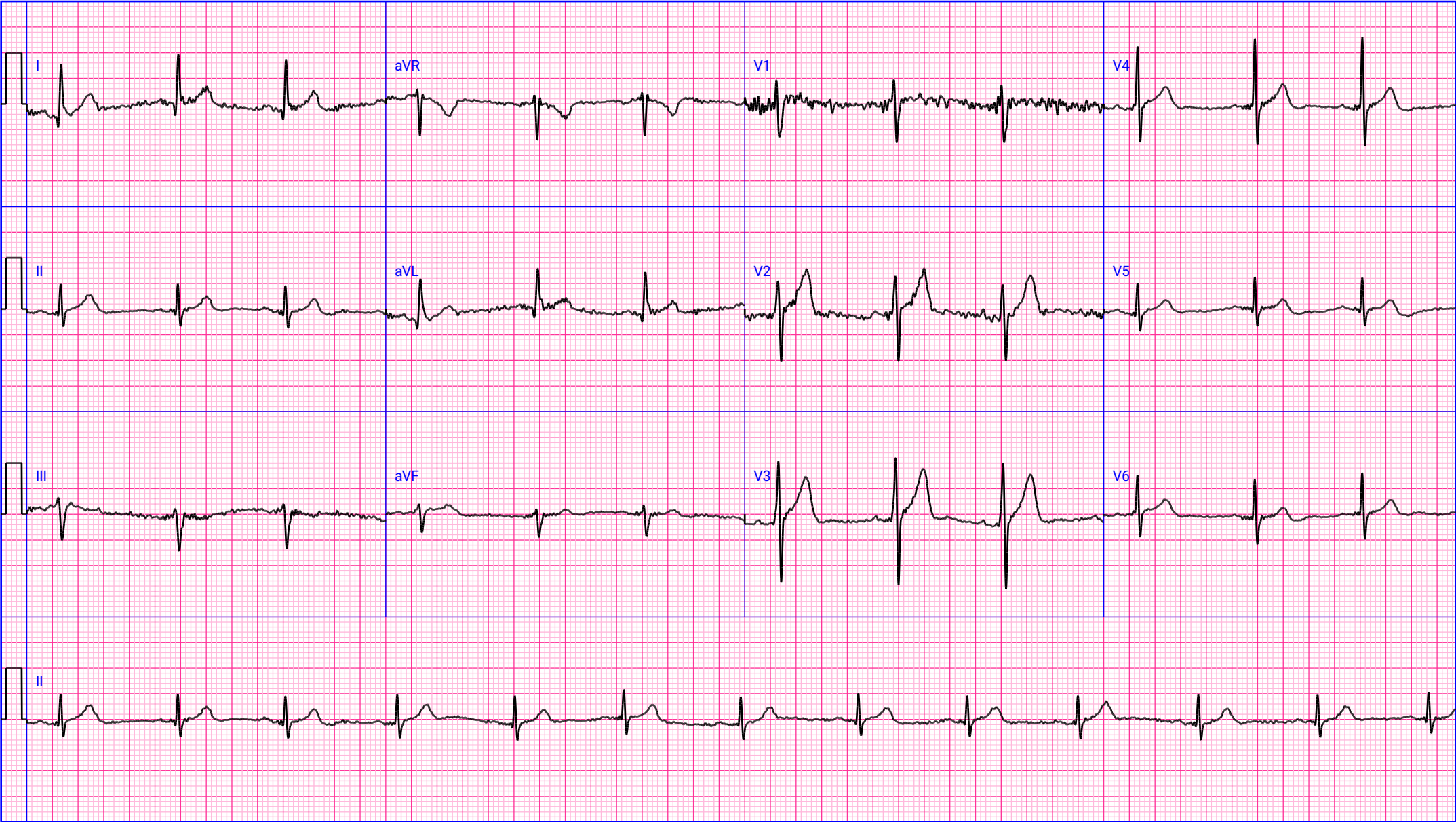

X = 25mm/s Y = 10mm/mV 0 to 40 Hz Filter

To be Finally Confirmed by the doctor  
Software calculated values. To be verified manually

Simultaneous 4x3