

Patient Info
Id : 2401165541
Name : vishalkumar
Age : 23
Gender : Male
Device ID : Dr.Cardio/232-335B

Comments

HR: 86/min
R(II): 0.97mV
RR: 692ms
PR: 144ms
QRS: 110ms
QT: 360ms
QTc: 459ms
QT/QTc: 0.78

Patient Sign

Dr. Sign



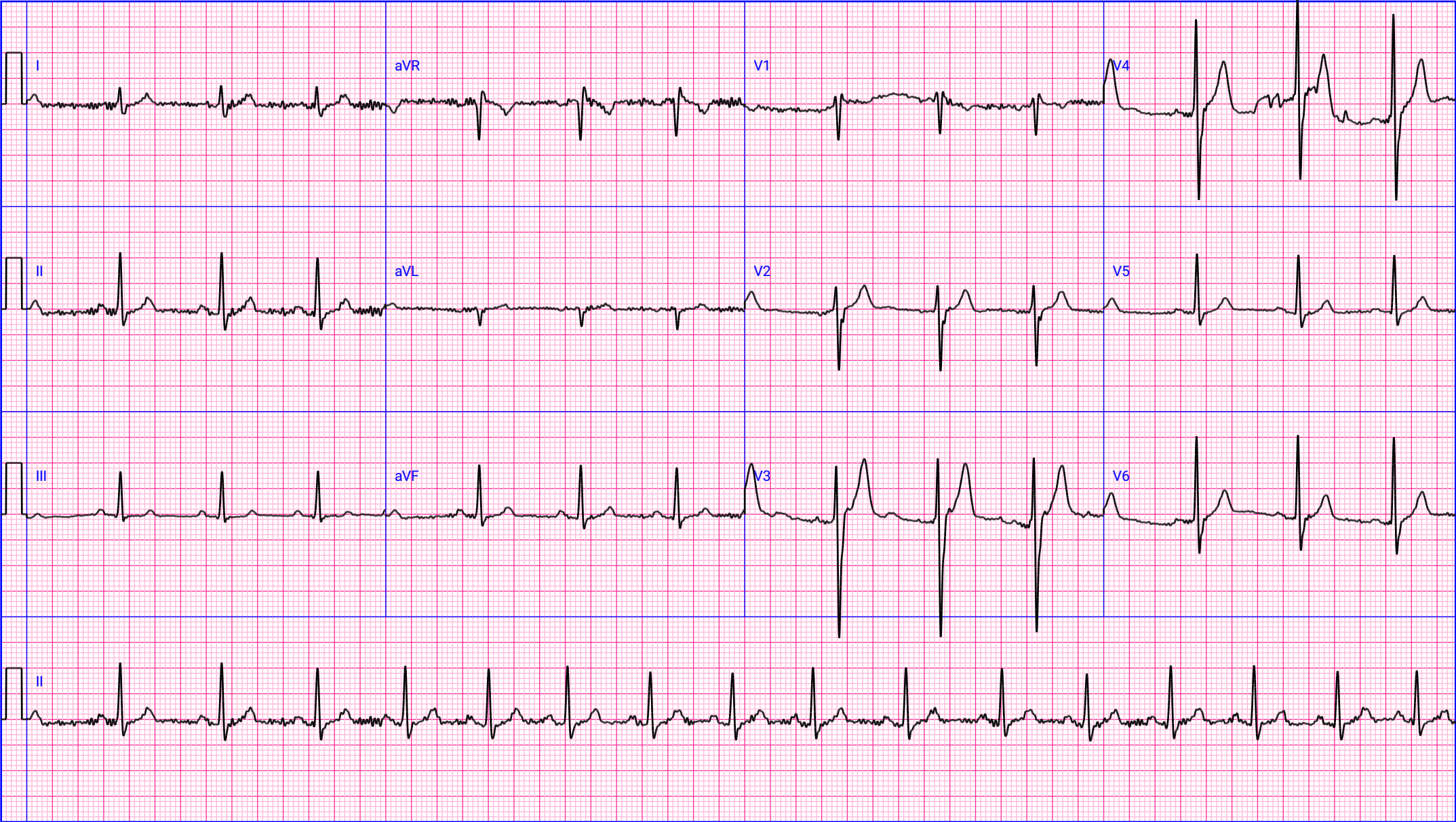

X = 25mm/s Y = 10mm/mV 0 to 40 Hz Filter

To be Finally Confirmed by the doctor
Software calculated values. To be verified manually

Simultaneous 4x3