

Patient Info
Id : 2401165601
Name : rajkishor kumar
Age : 24
Gender : Male
Device ID : Dr.Cardio/232-4435

Comments

HR: 59/min
R(II): 0.85mV
RR: 1009ms
PR: 150ms
QRS: 111ms
QT: 408ms
QTc: 411ms
QT/QTc: 0.99

Patient Sign

Dr. Sign



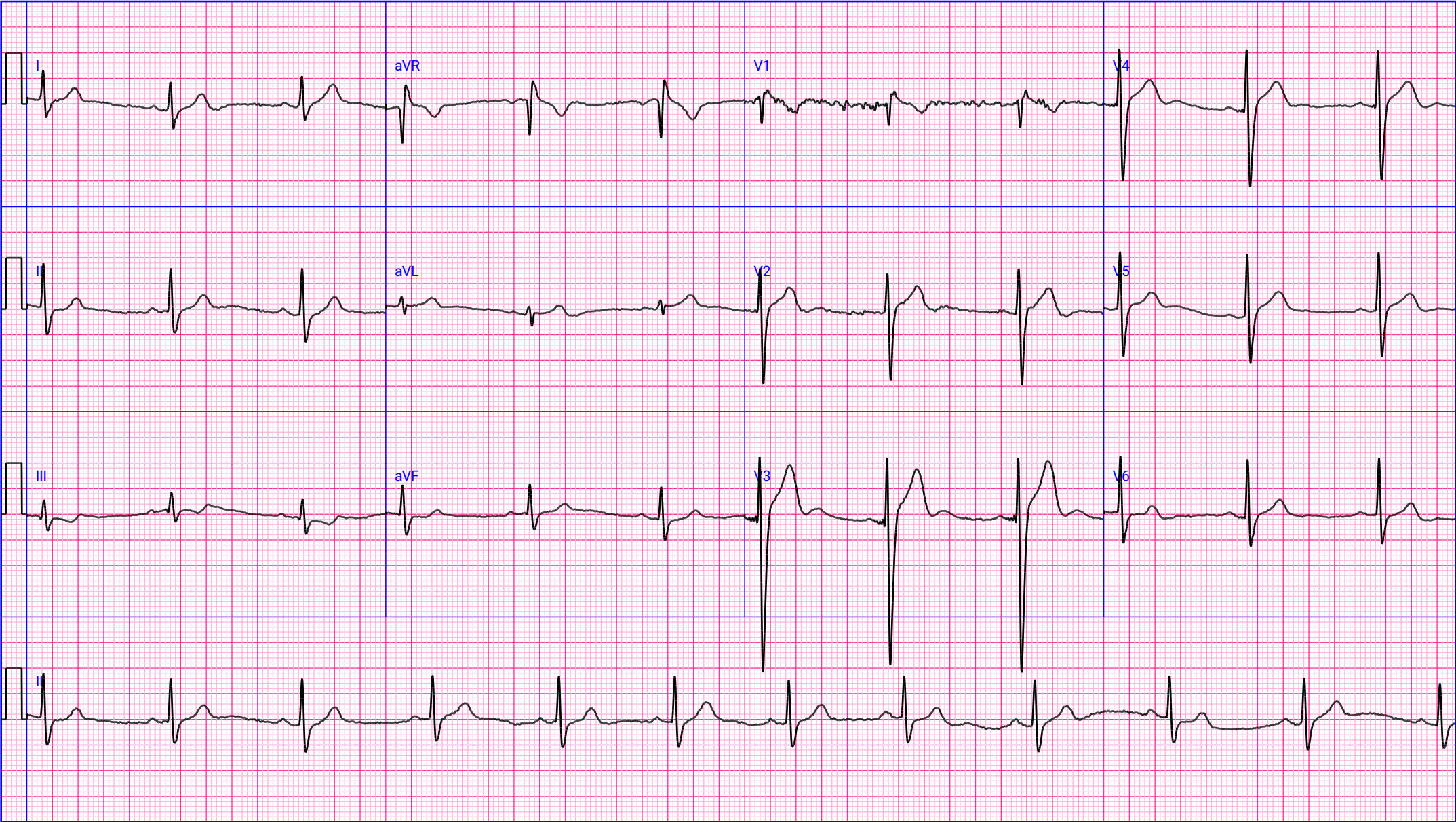

X = 25mm/s Y = 10mm/mV

0 to 40 Hz Filter

To be Finally Confirmed by the doctor
Software calculated values. To be verified manually

Simultaneous 4x3