

Patient Info
Id : 2401165606
Name : ranjit kumar
Age : 23
Gender : Male
Device ID : Dr.Cardio/232-4435

Comments

HR: 73/min
R(II): 1.47mV
RR: 815ms
PR: 154ms
QRS: 96ms
QT: 332ms
QTc: 364ms
QT/QTc: 0.91

Patient Sign

Dr. Sign



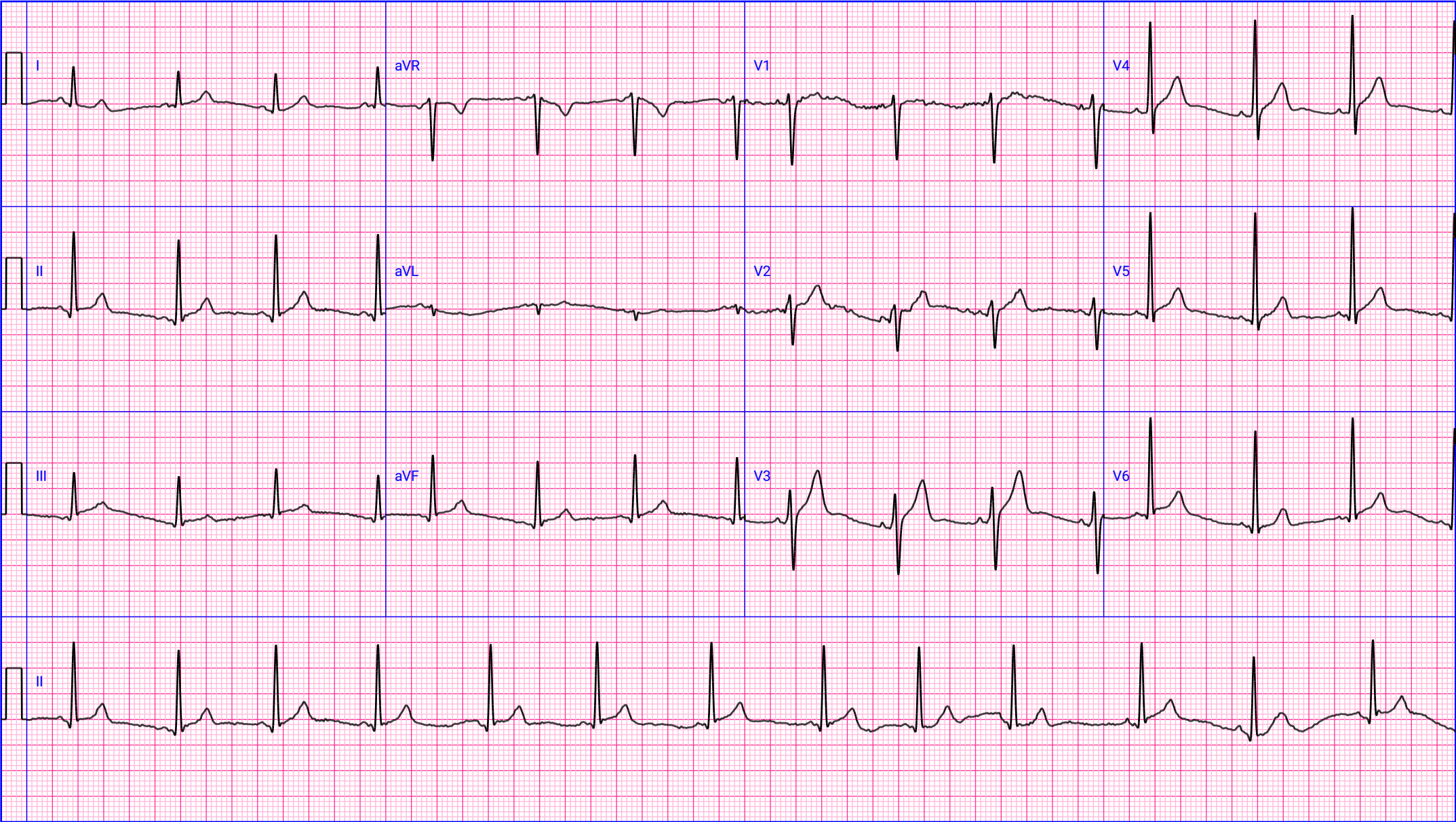

X = 25mm/s Y = 10mm/mV 0 to 40 Hz Filter

To be Finally Confirmed by the doctor
Software calculated values. To be verified manually

Simultaneous 4x3