HISTOLOGY

BLOCK 1 AND 2 SLIDES



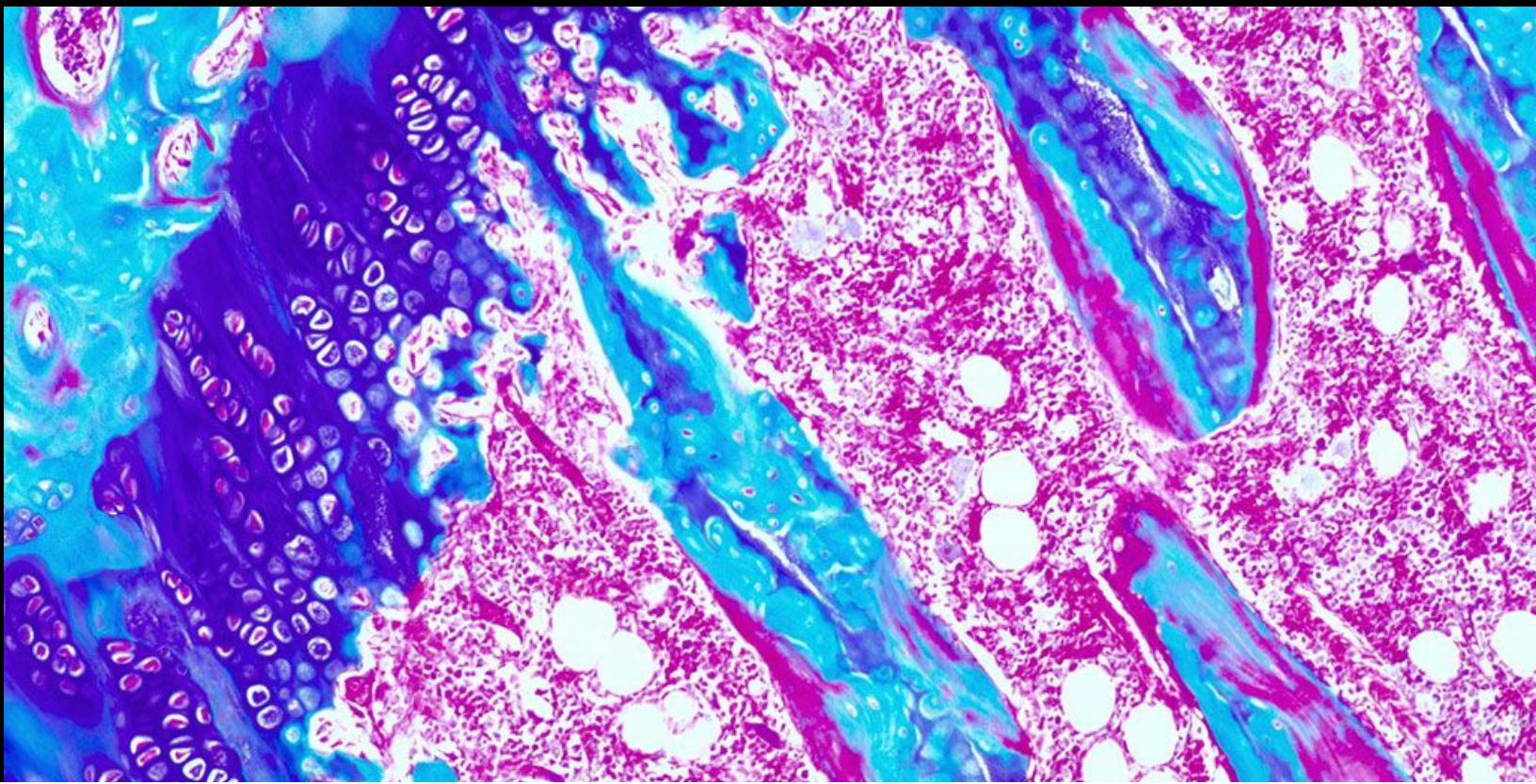

This work is licensed under, The Creative Commons Attribution - Non-commercial 4.0 International License

*To view a copy of this license
Visit <https://creativecommons.org/licenses/by-nc/4.0/>
or send a letter to:*

*Creative Commons,
PO Box 1866,
Mountain View,
CA 94042, USA*

© 2019, Sai Vishal

xygn.wtf

creator@xygn.wtf



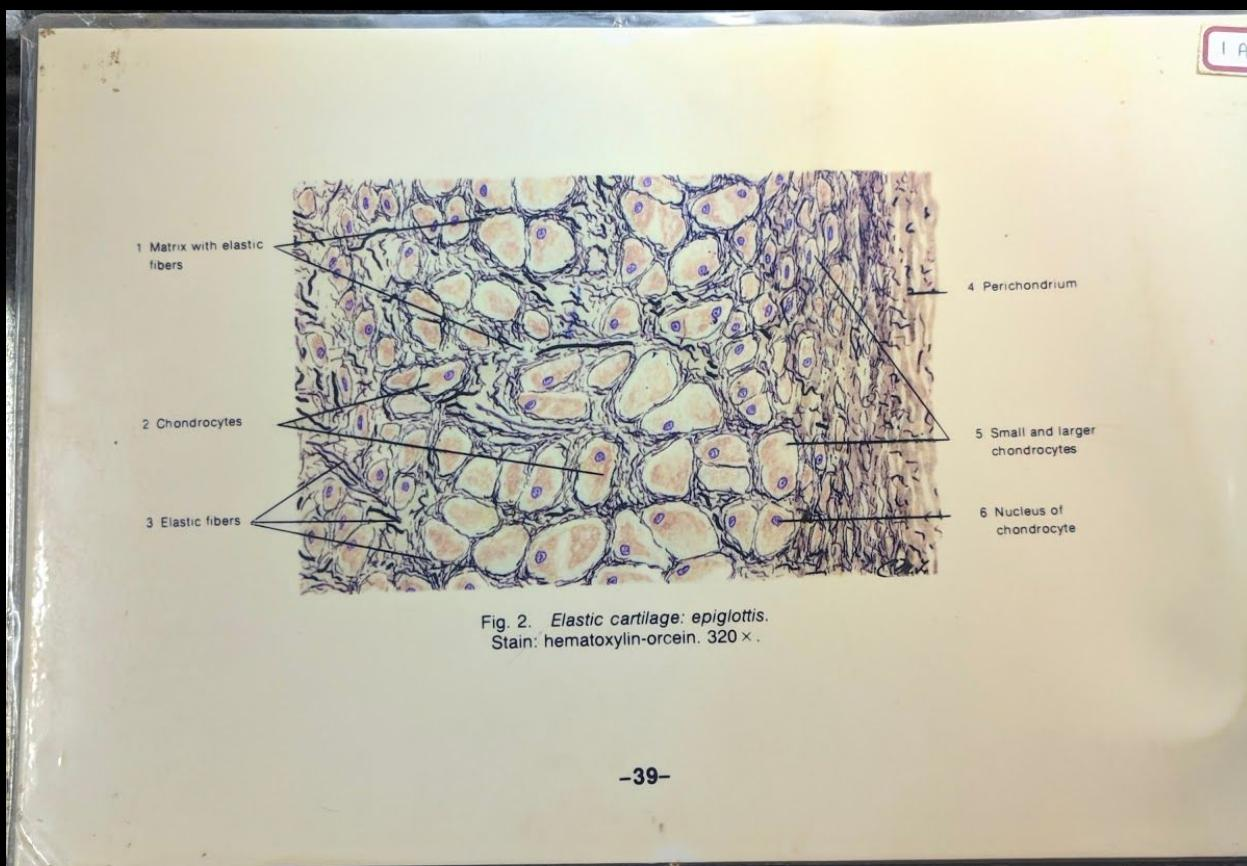

-39-

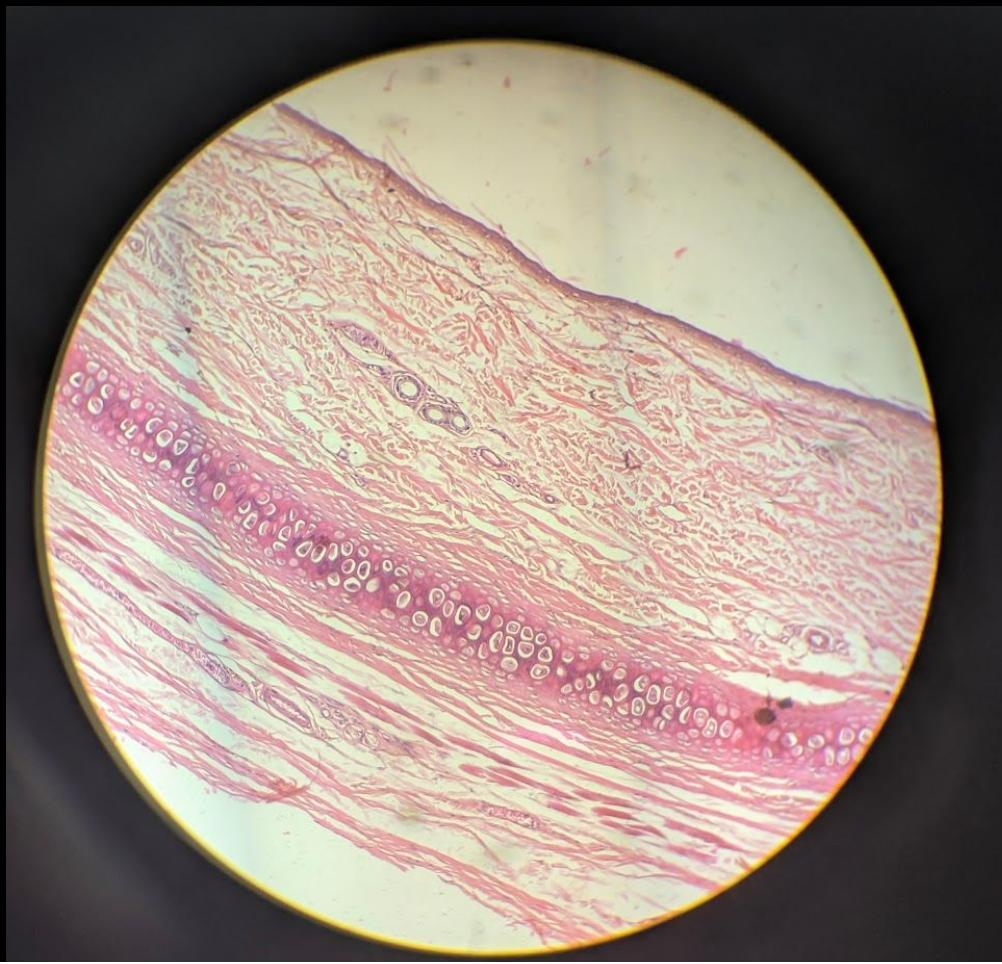

Fig. 1A. Fetal cartilage (sectional view).
Stain: hematoxylin-eosin. 200×.

2A

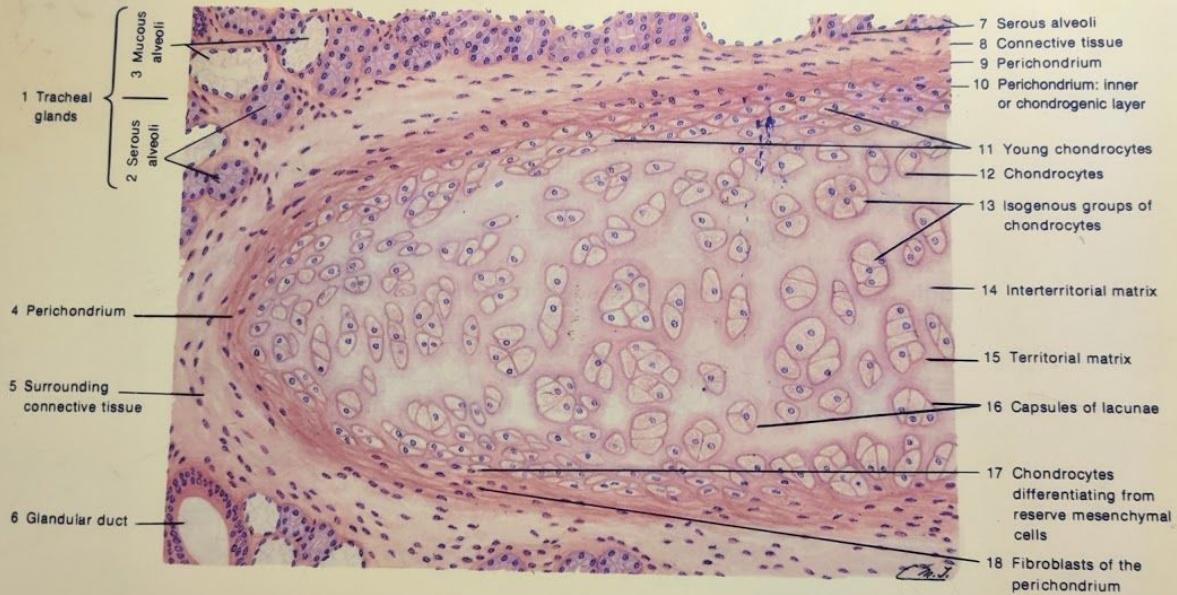

Fig. 3. Newly formed hyaline cartilage of the trachea.
Stain: hematoxylin-eosin. 120×.

-37-





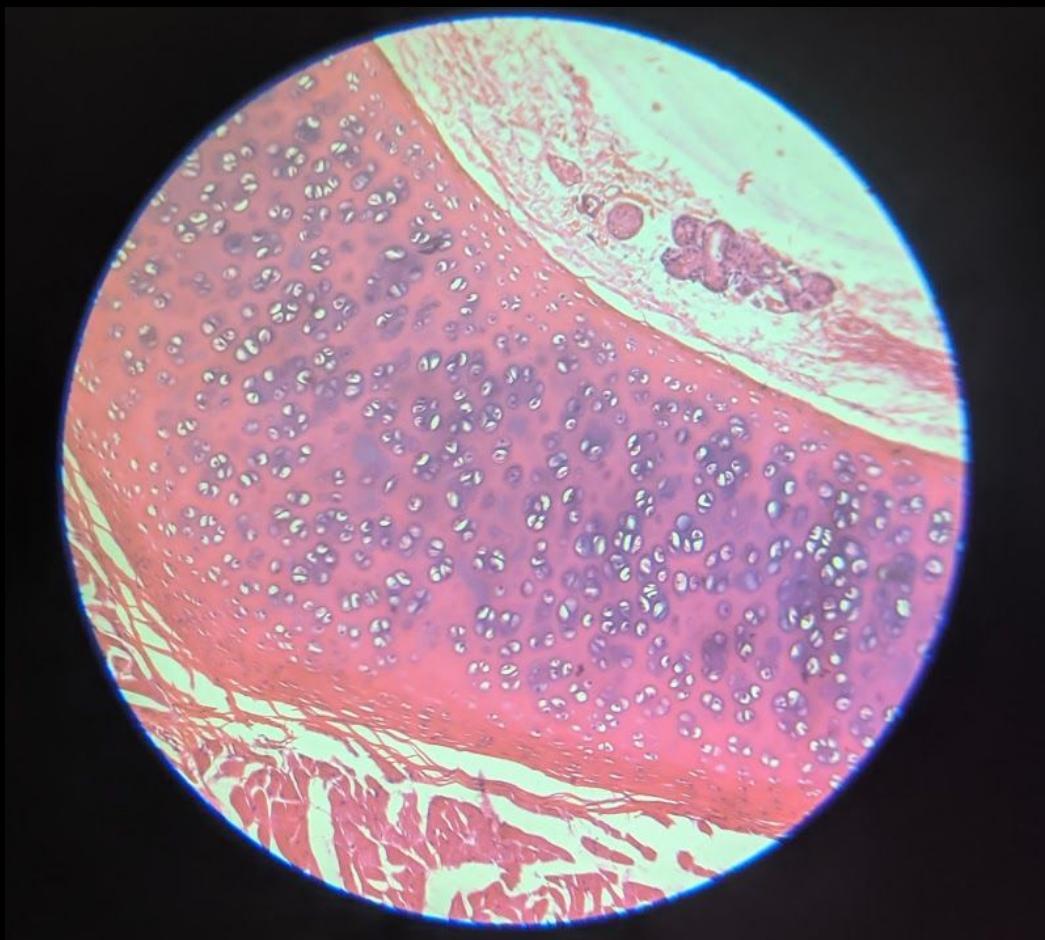

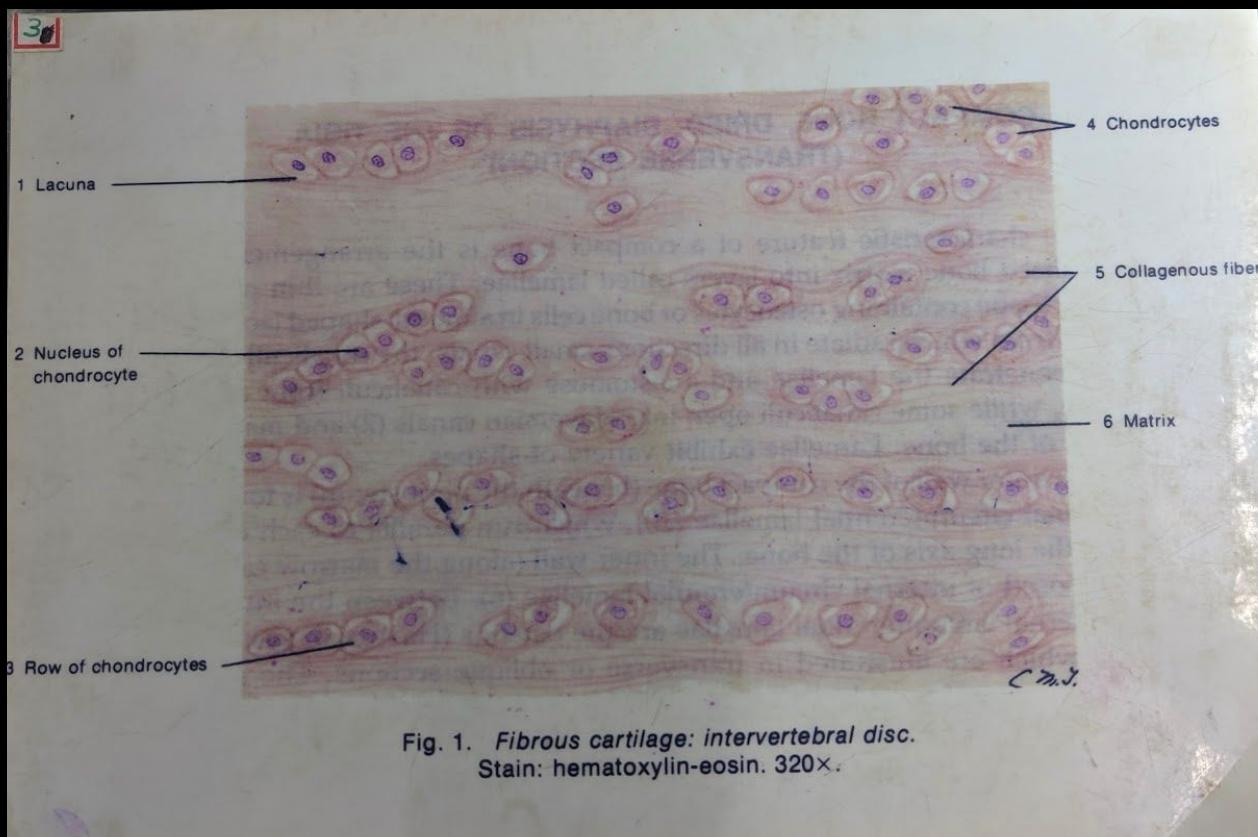

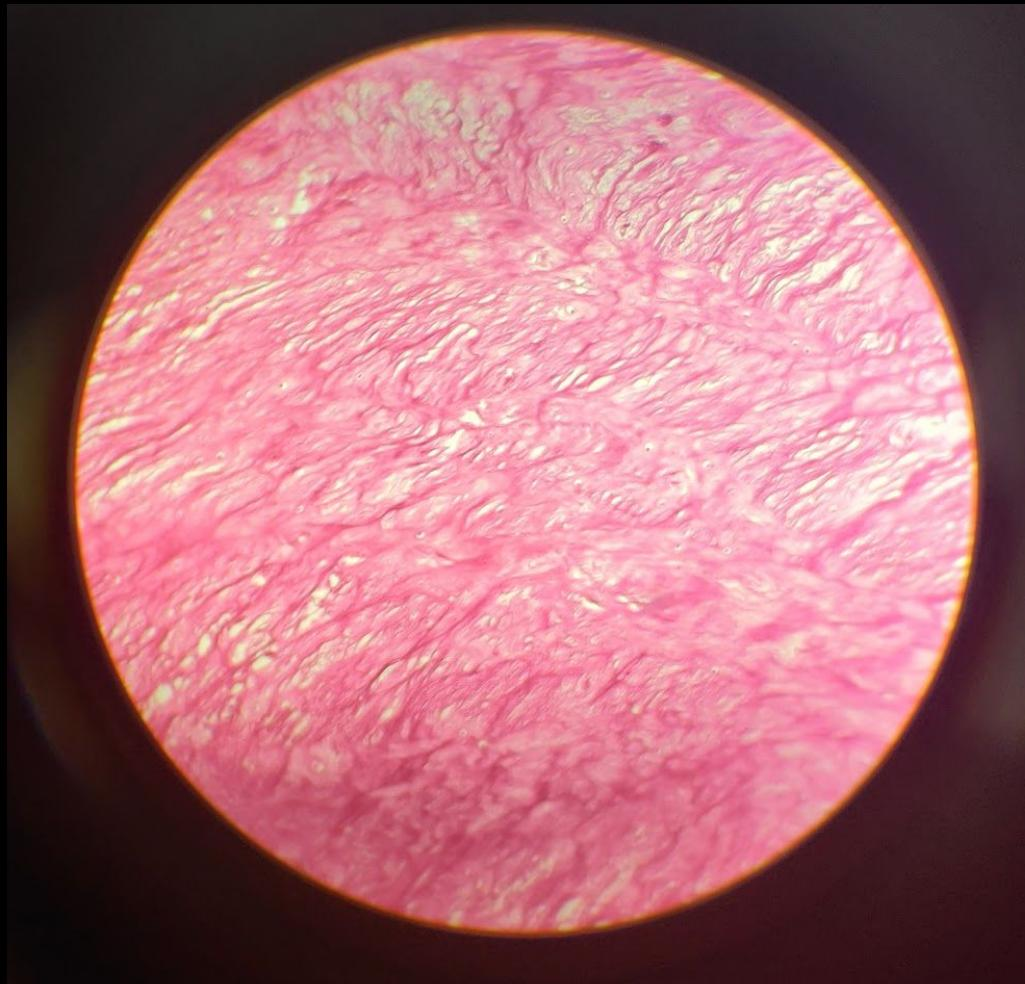

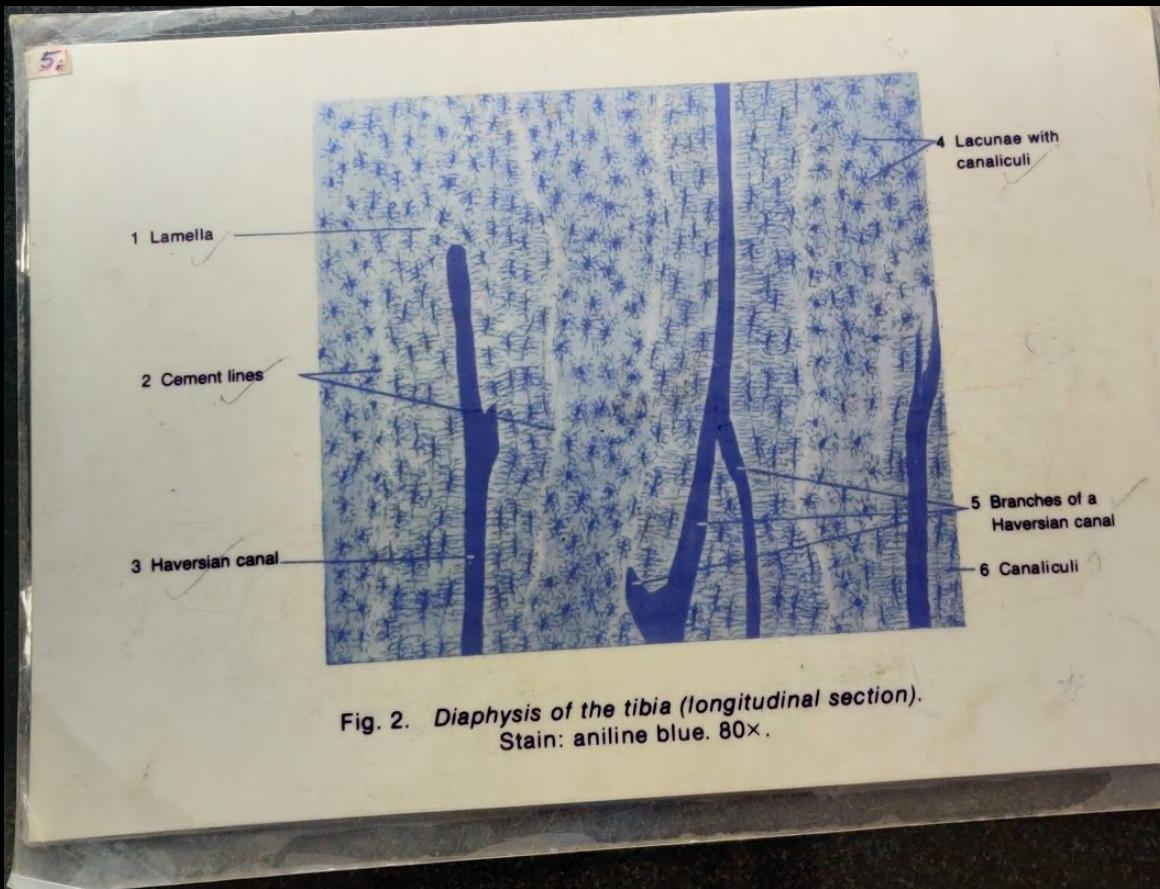

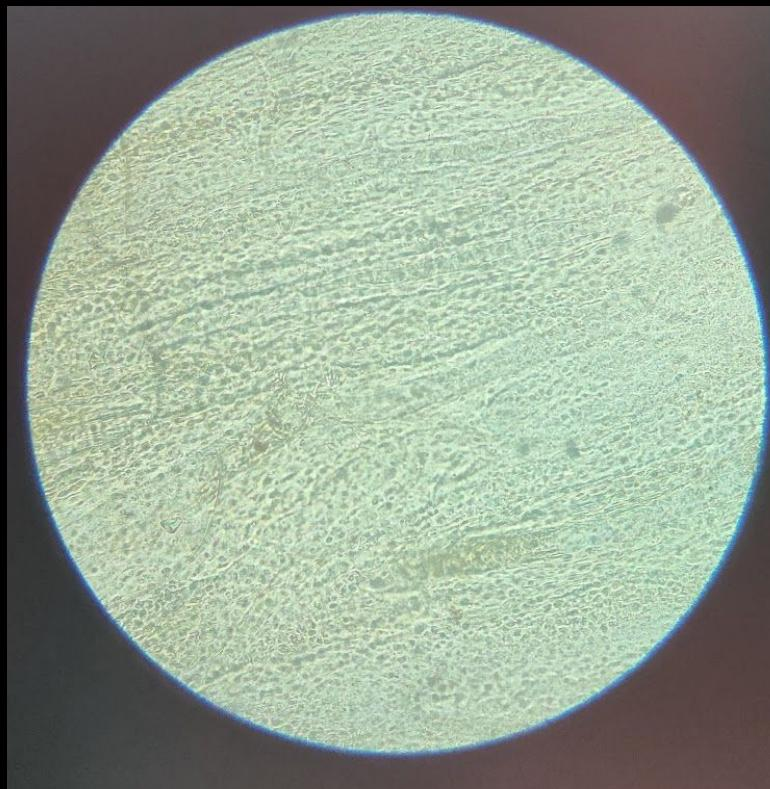

PLATE 14

COMPACT BONE, DRIED



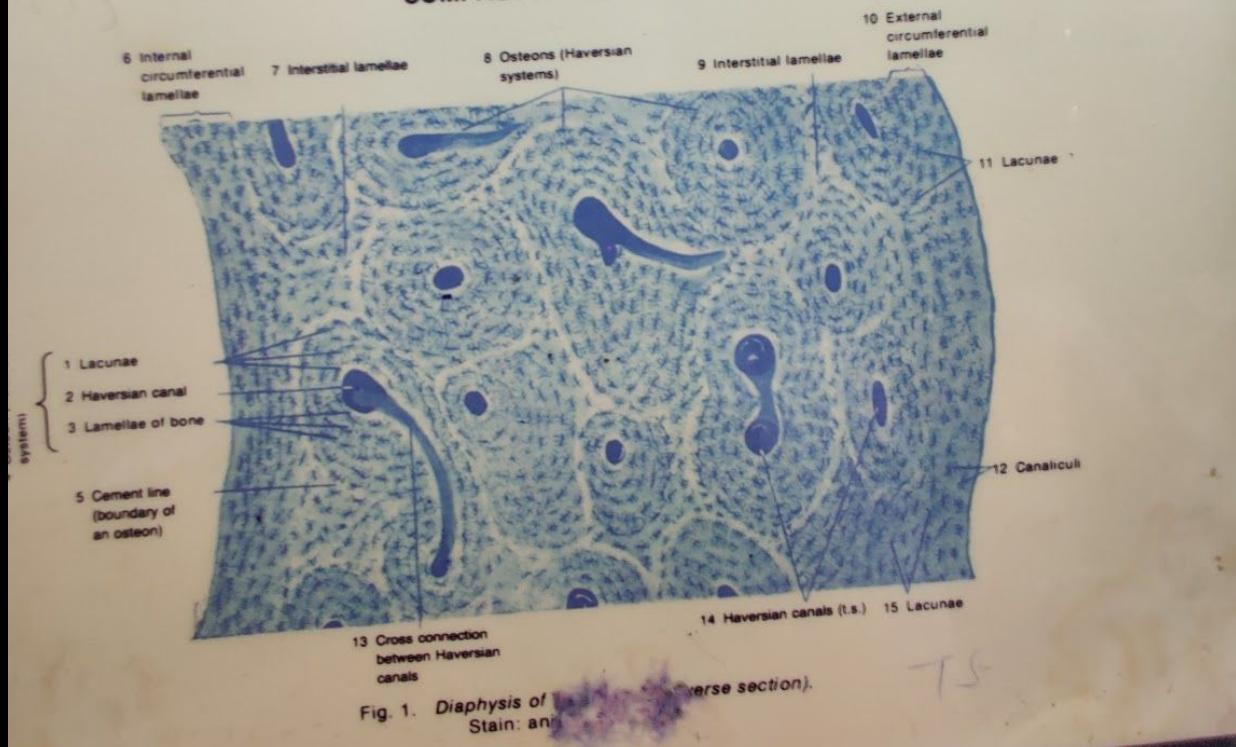

Fig. 1. Diaphysis of *Canis lupus*. (Transverse section).
Stain: aniline blue.



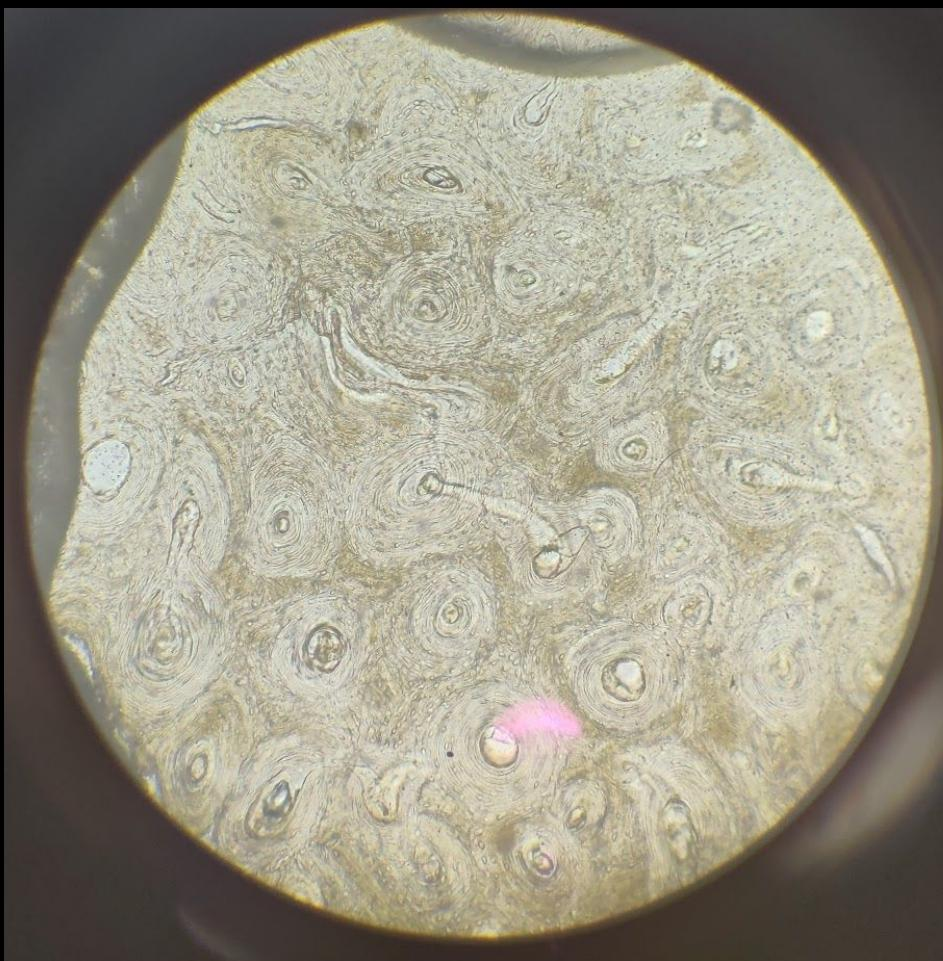

PLATE 25

6 A

MUSCLE

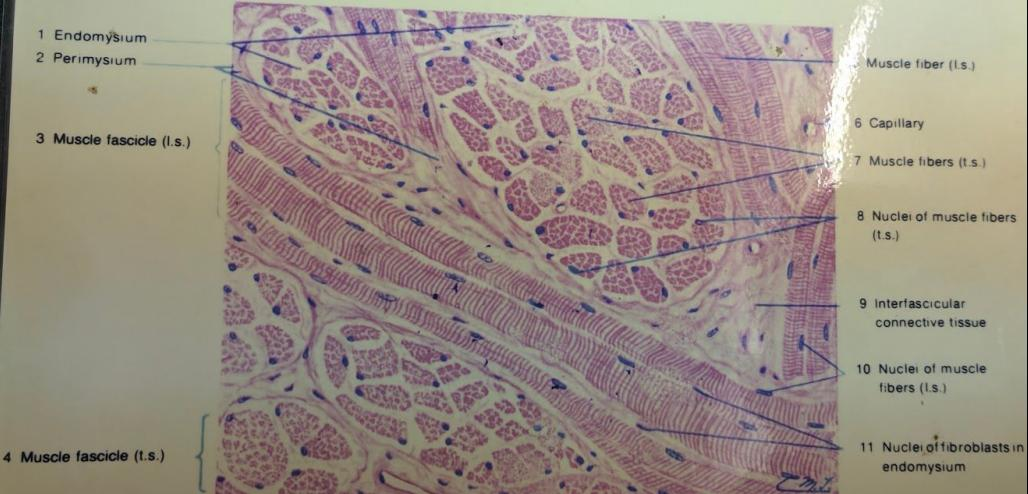

Fig. 1. *Skeletal muscles of the tongue.*
Stain: hematoxylin-eosin. 320 \times .

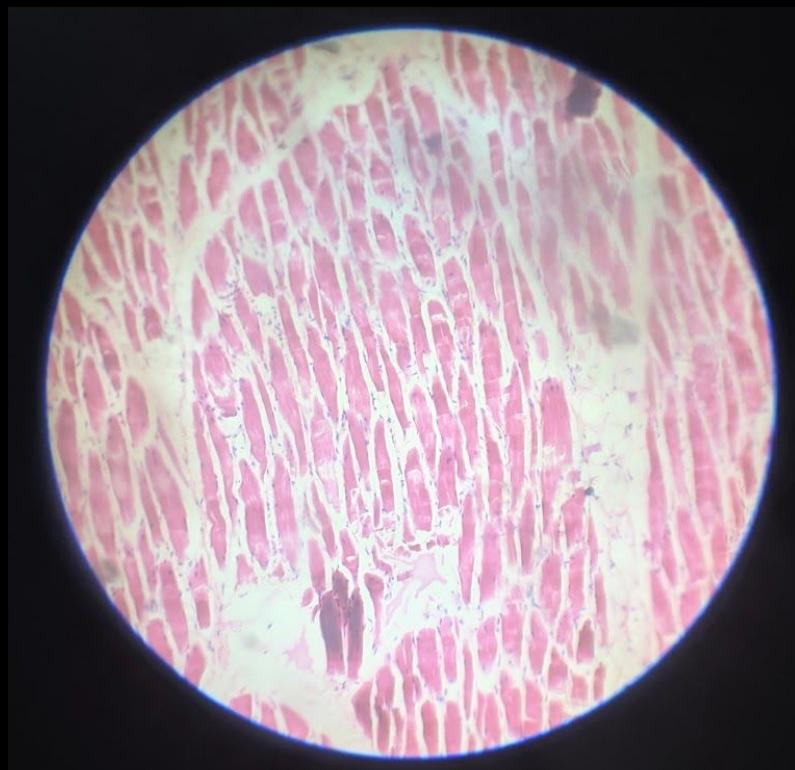

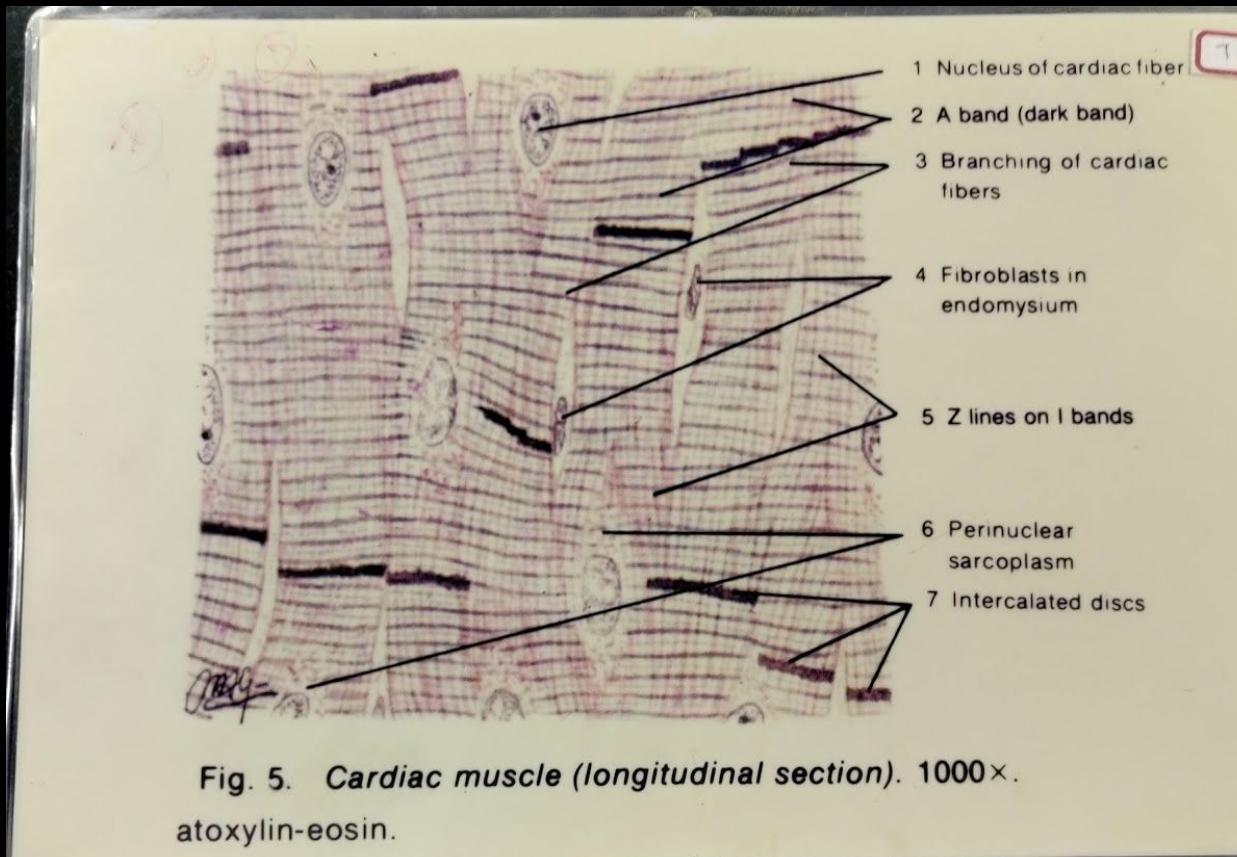

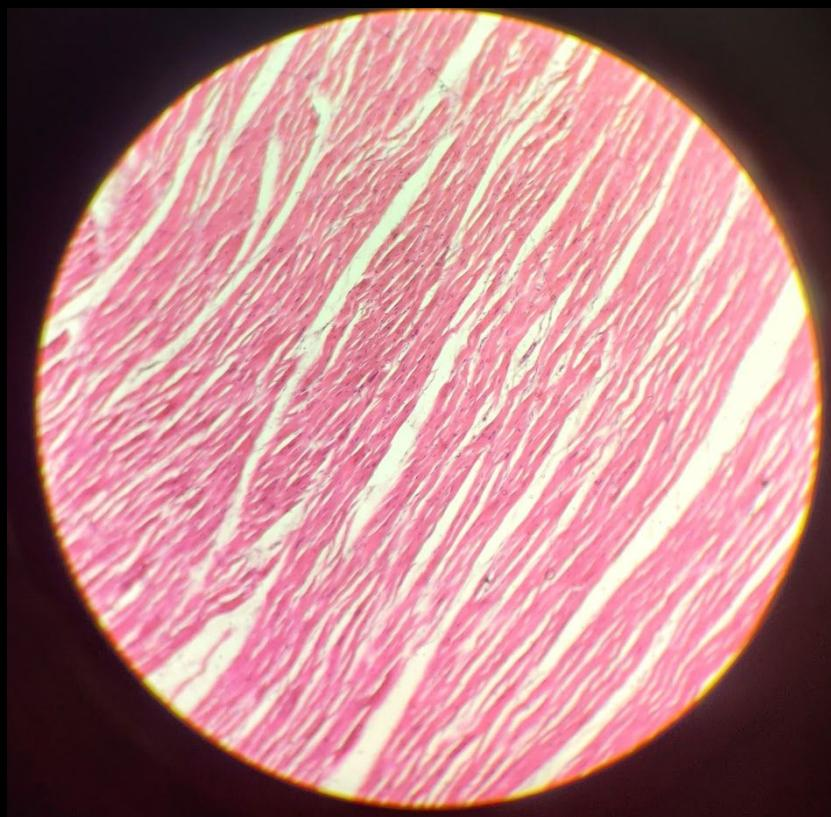

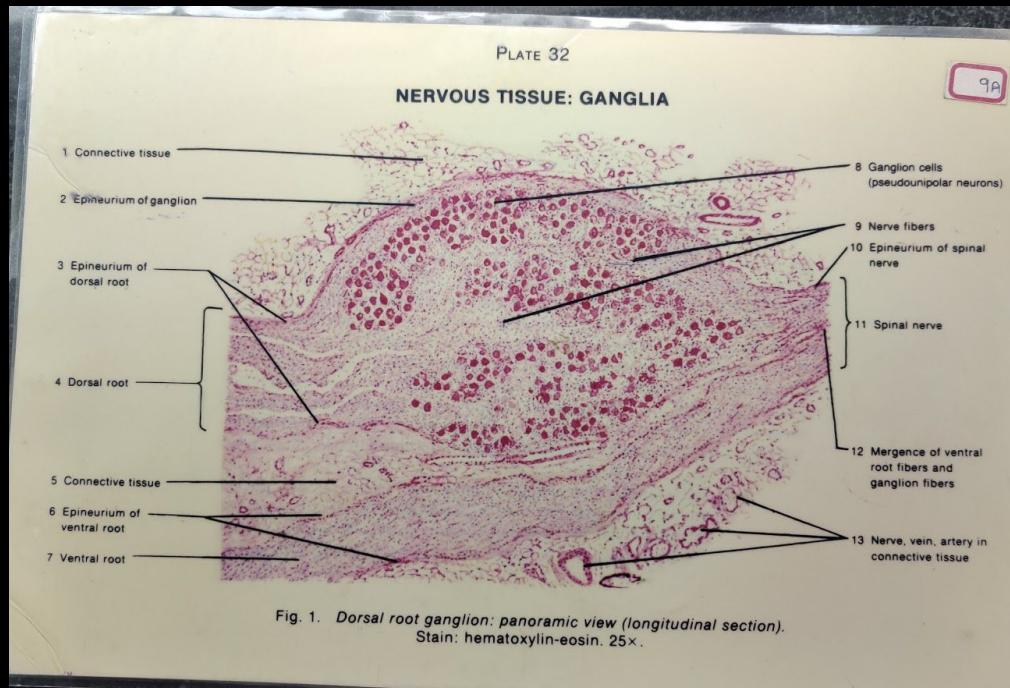

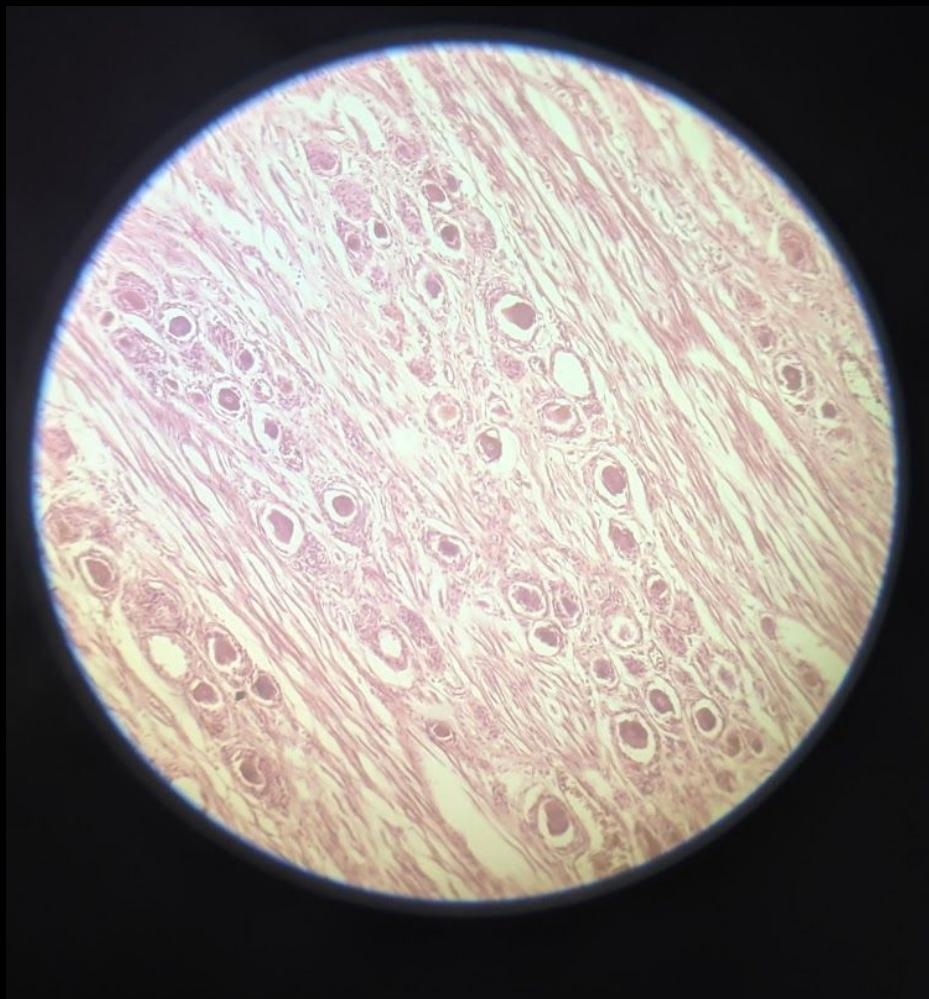

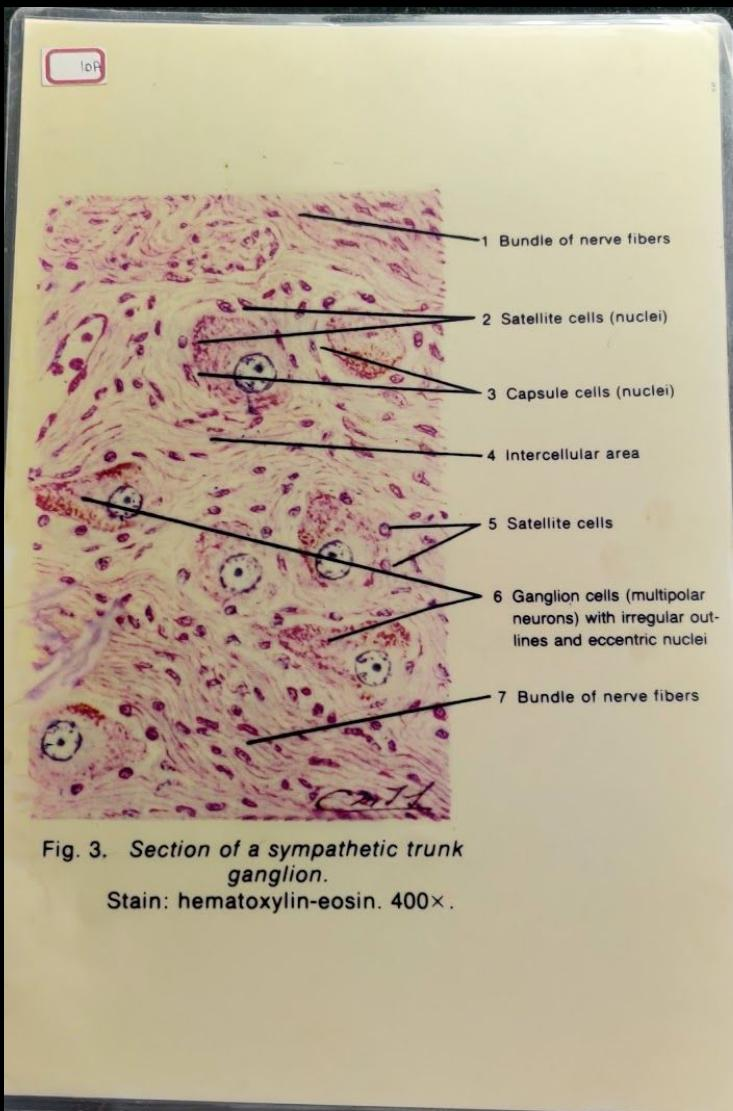

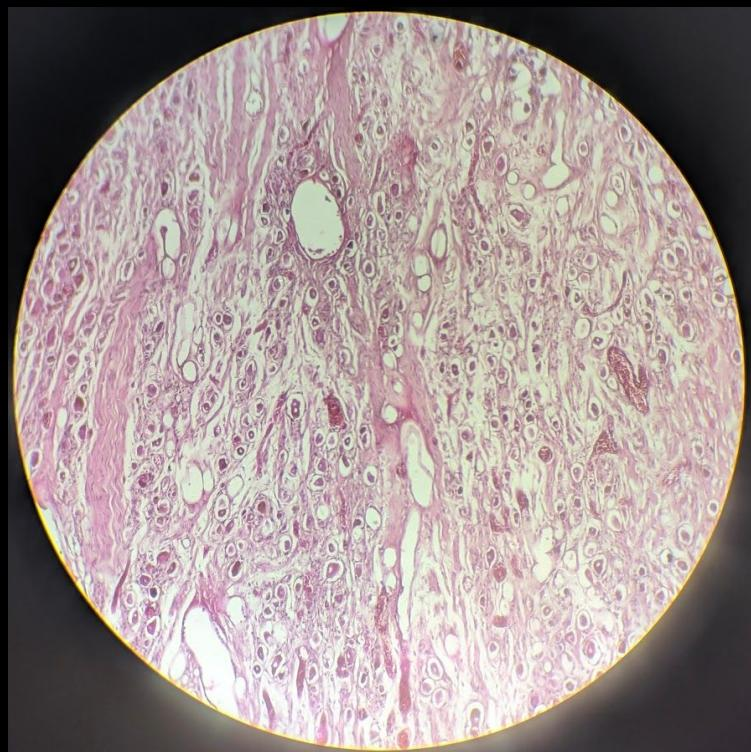

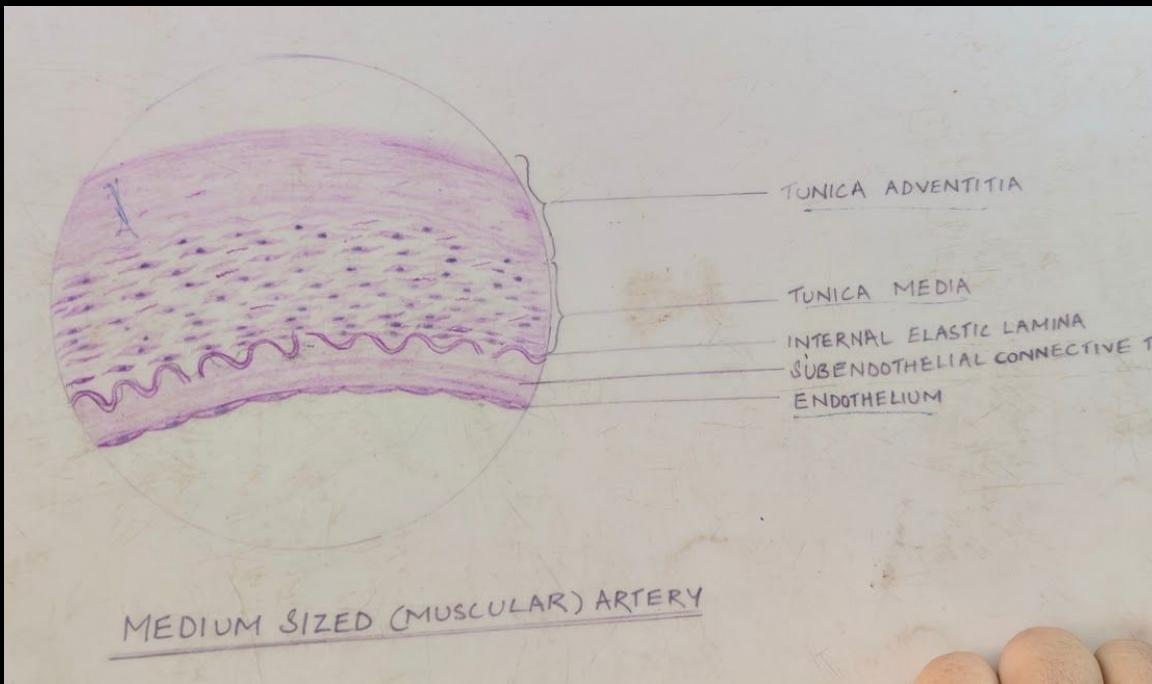

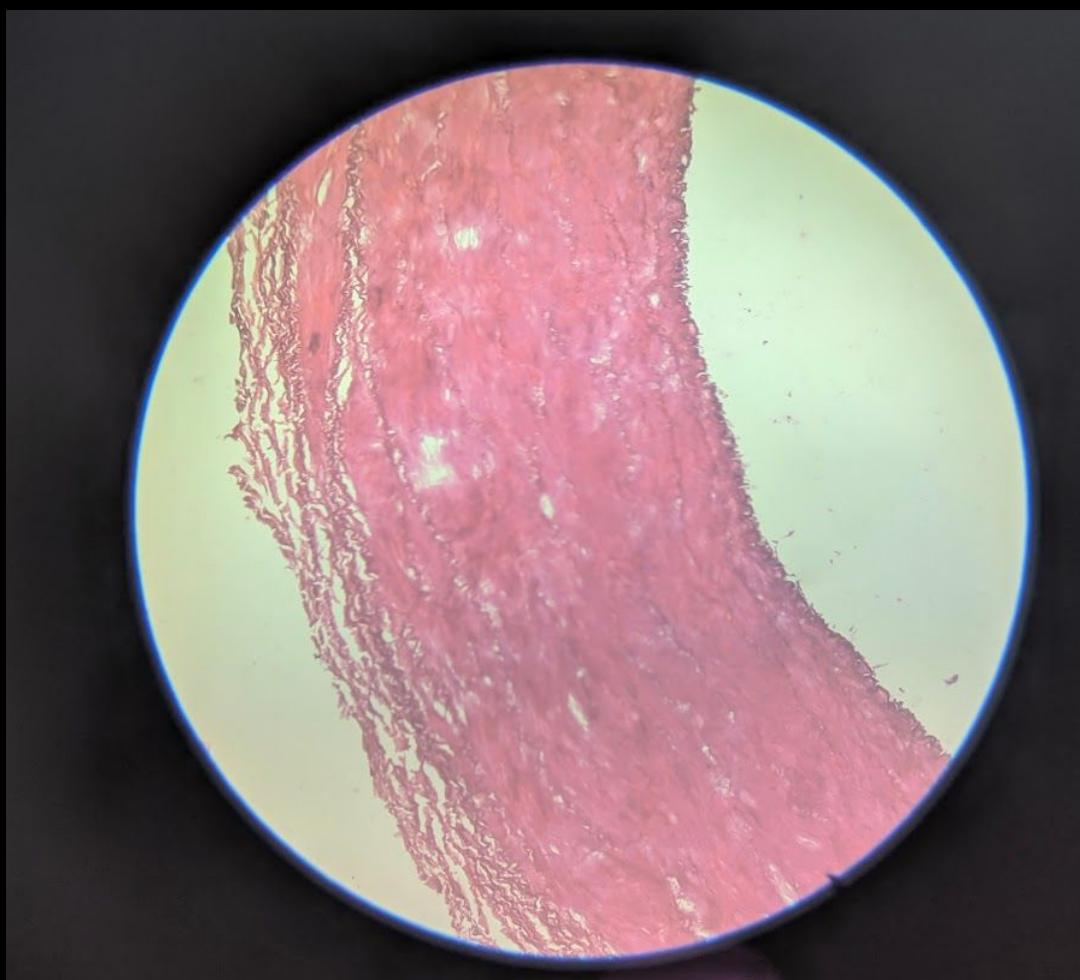

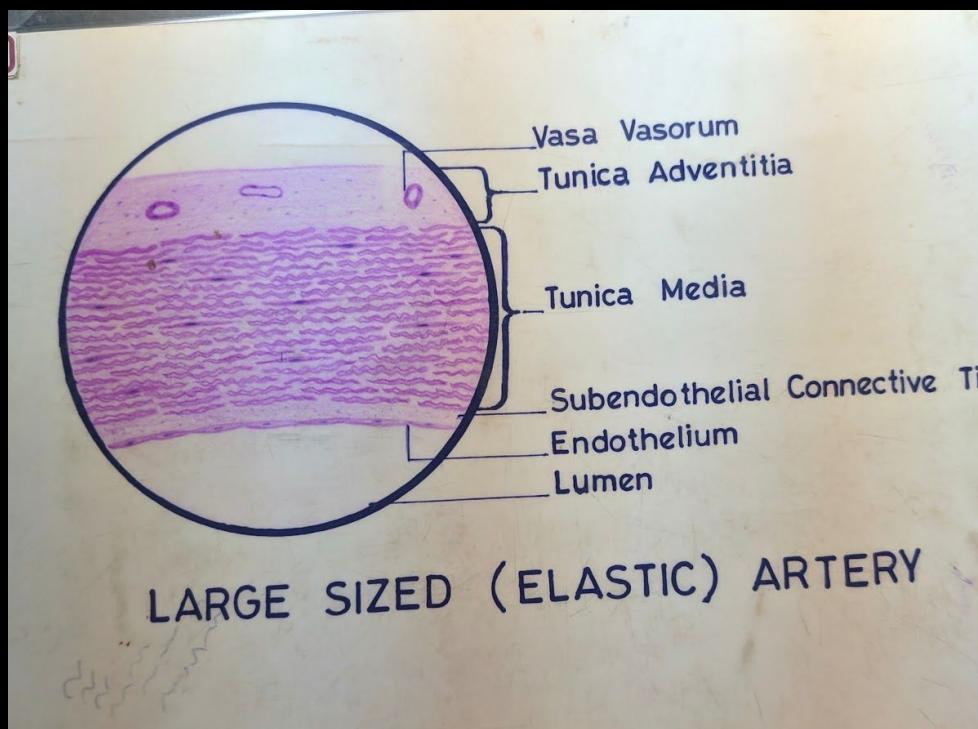

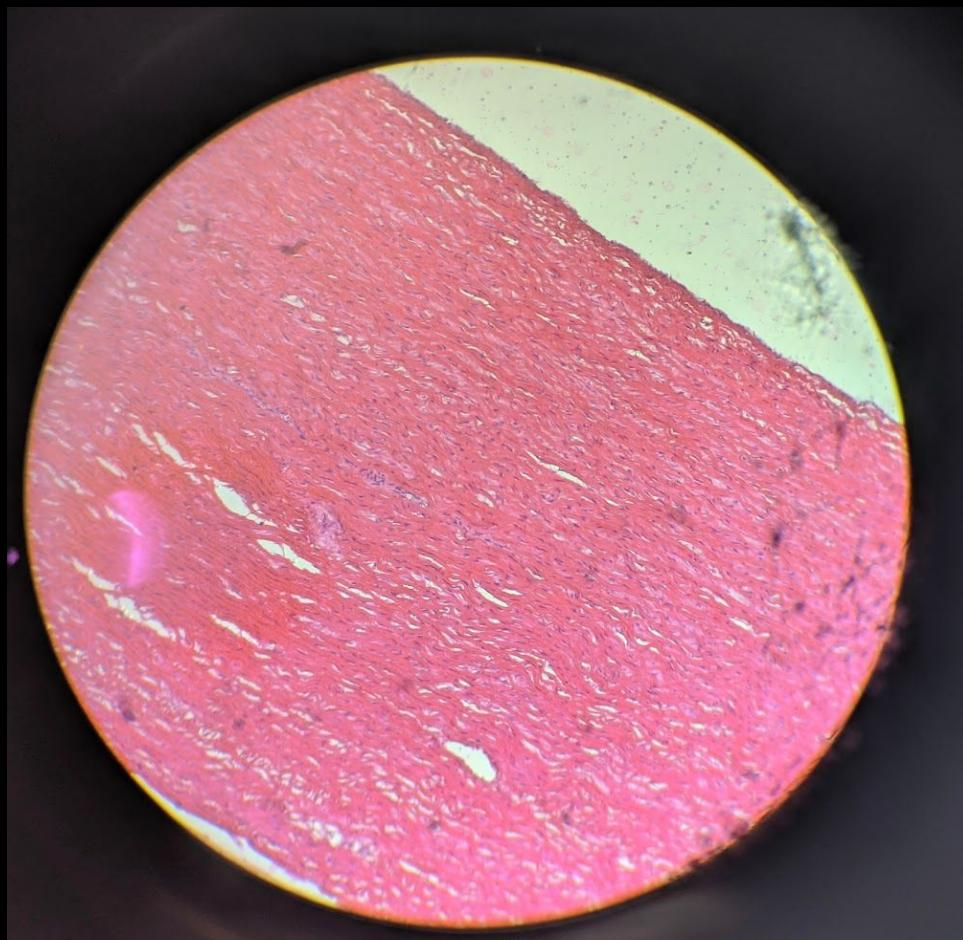

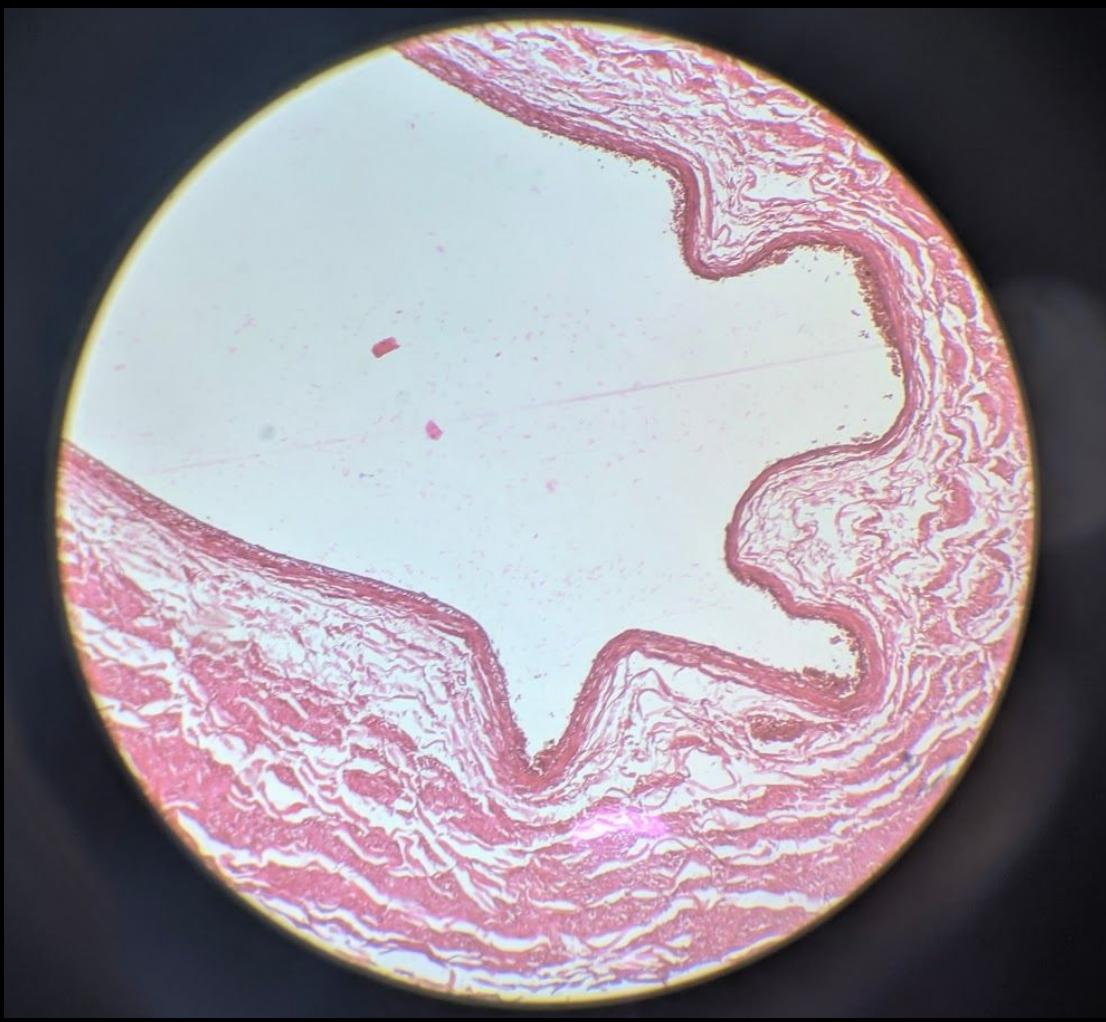

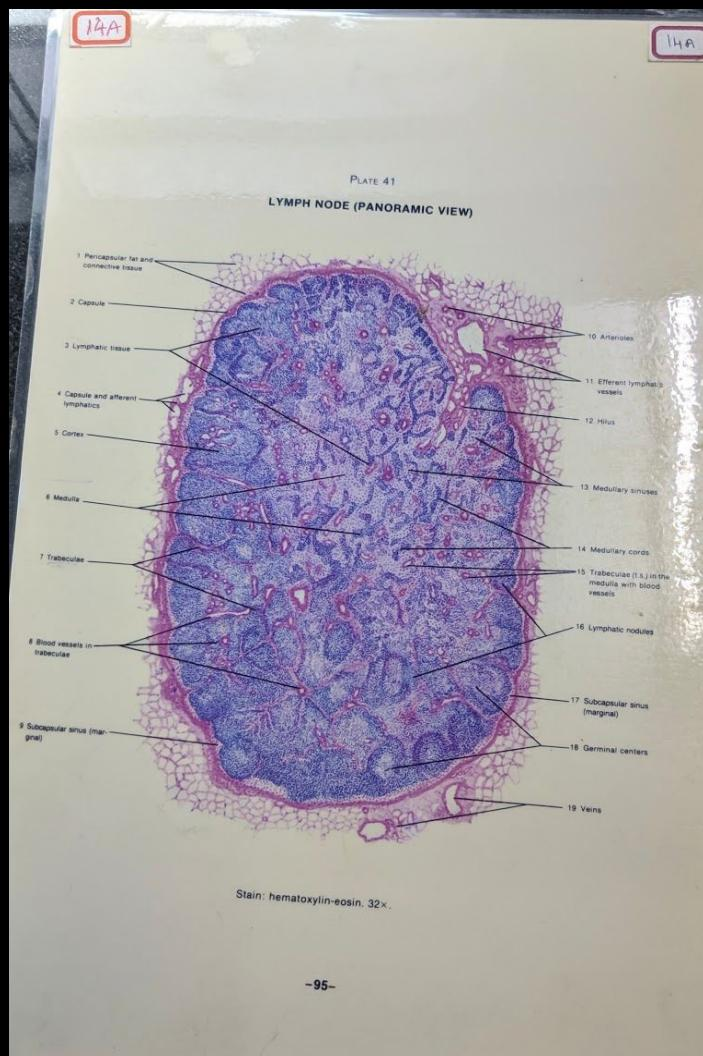

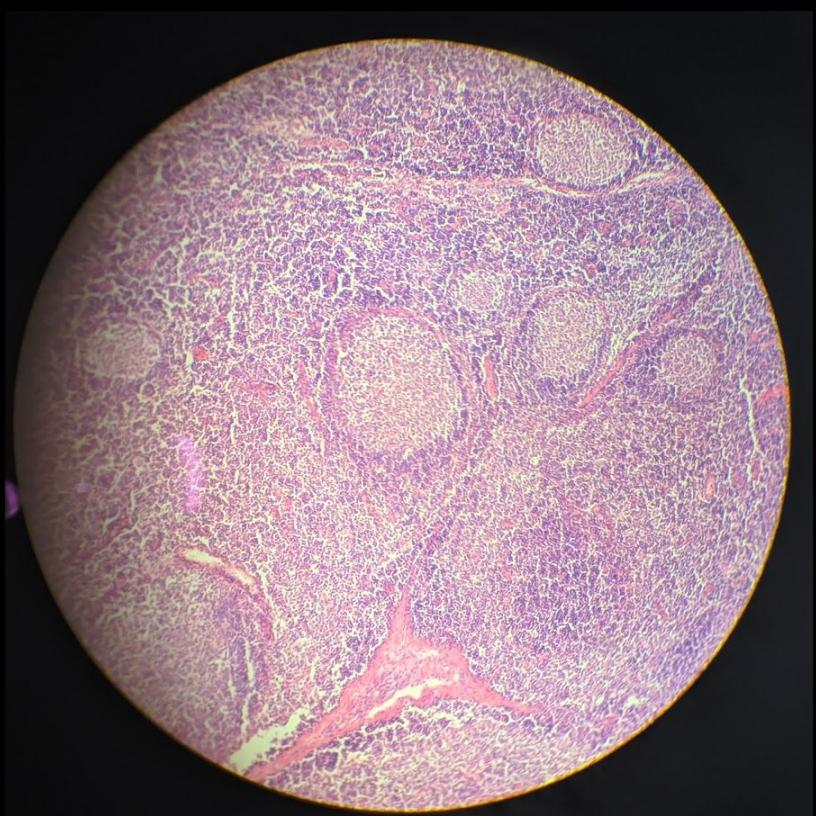

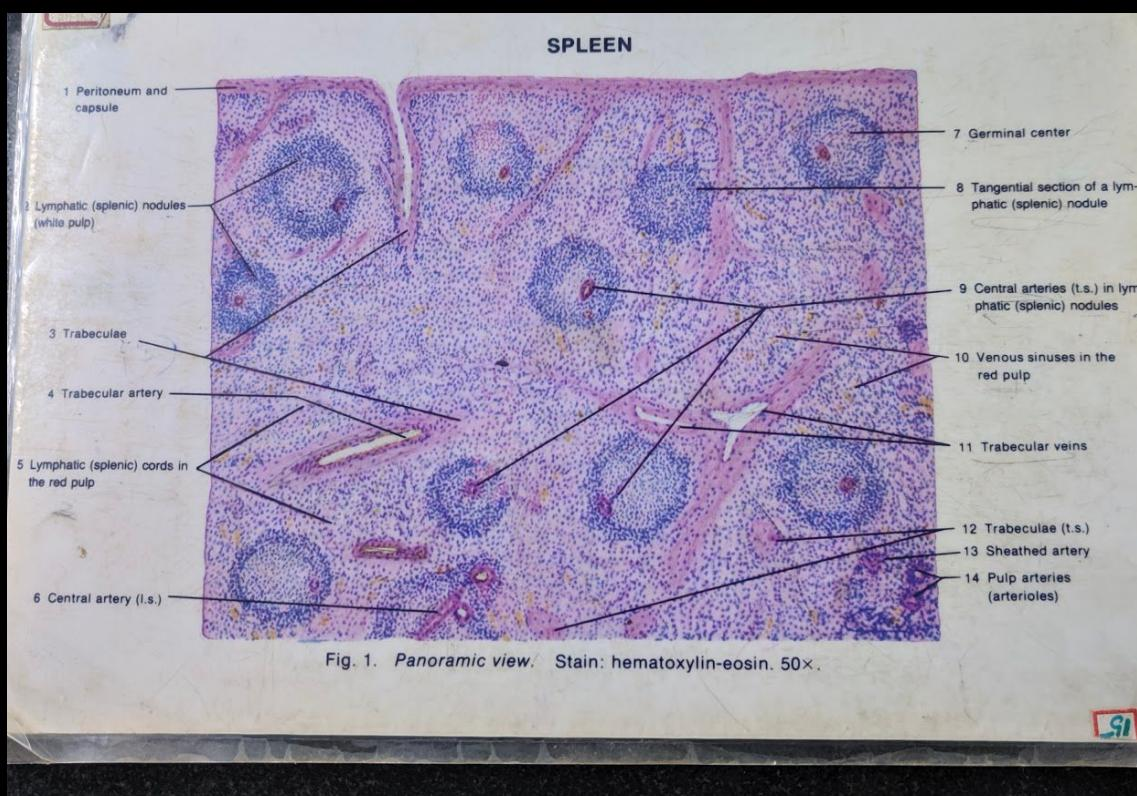

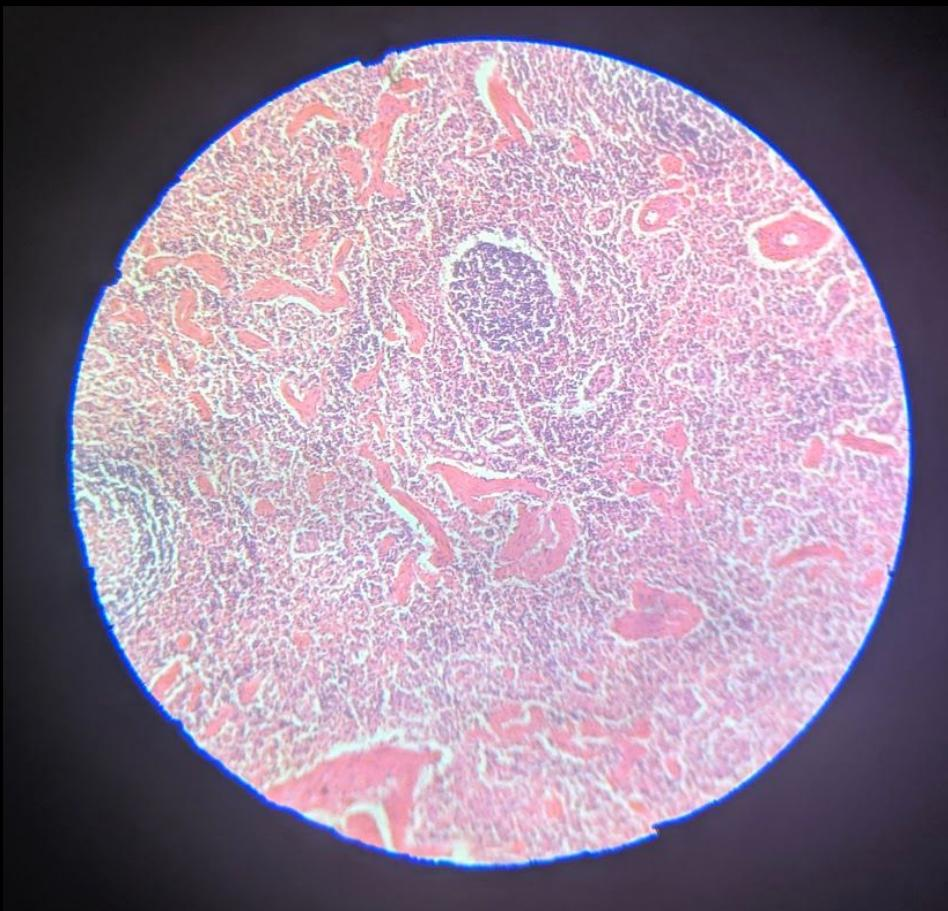

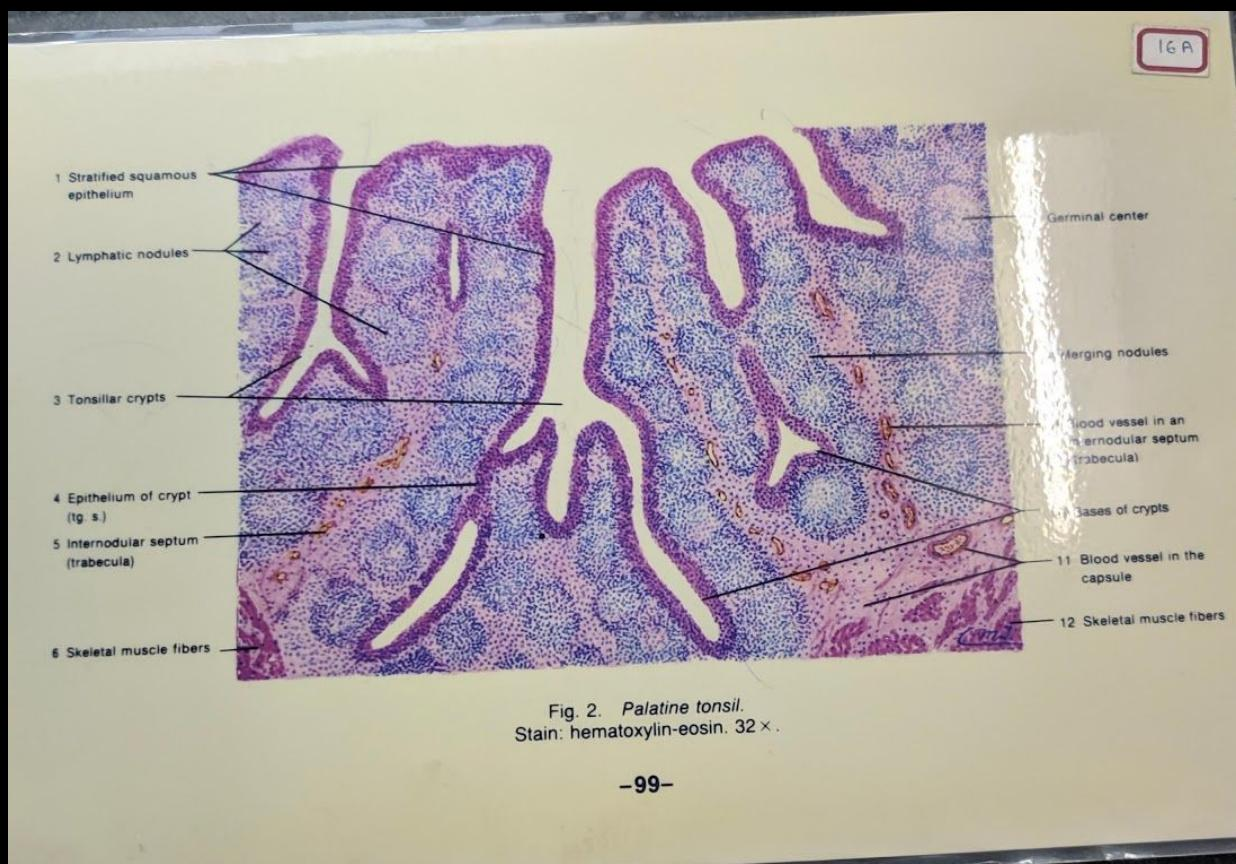

-99-

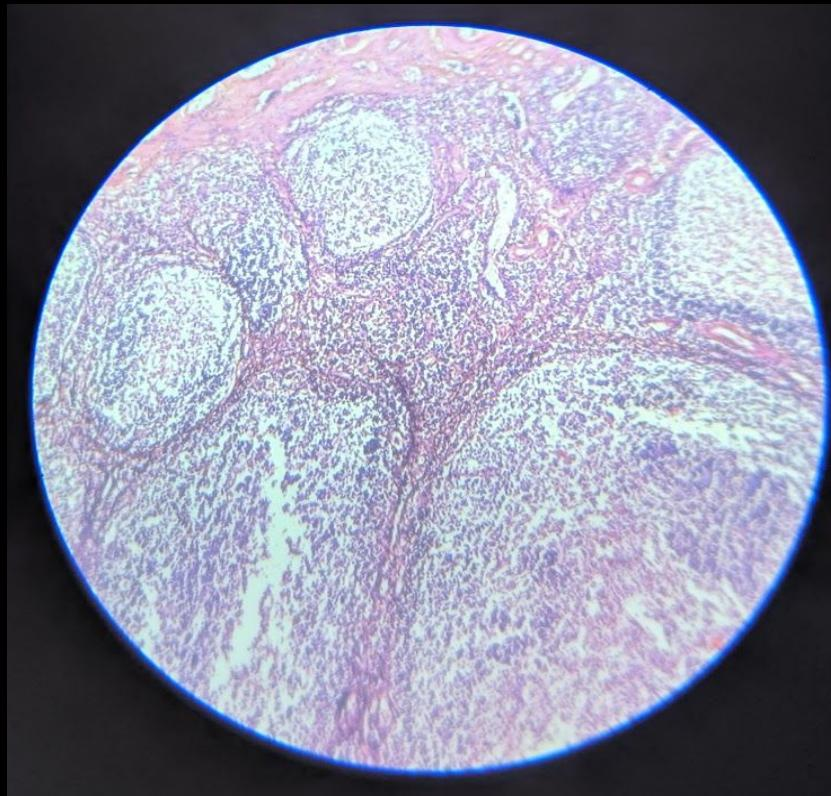

PLATE 44

THYMUS

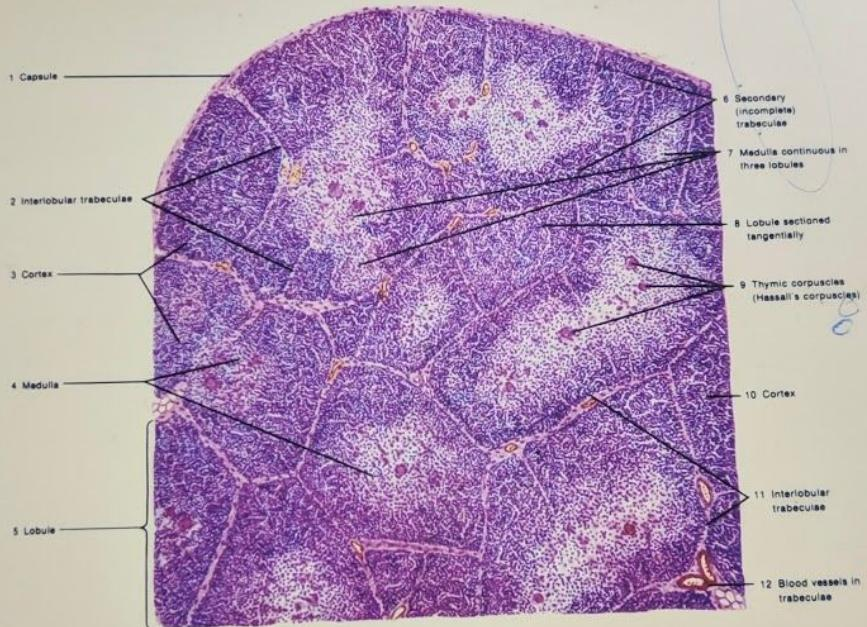

Fig. 1. Panoramic view.
Stain: hematoxylin-eosin. 40X.



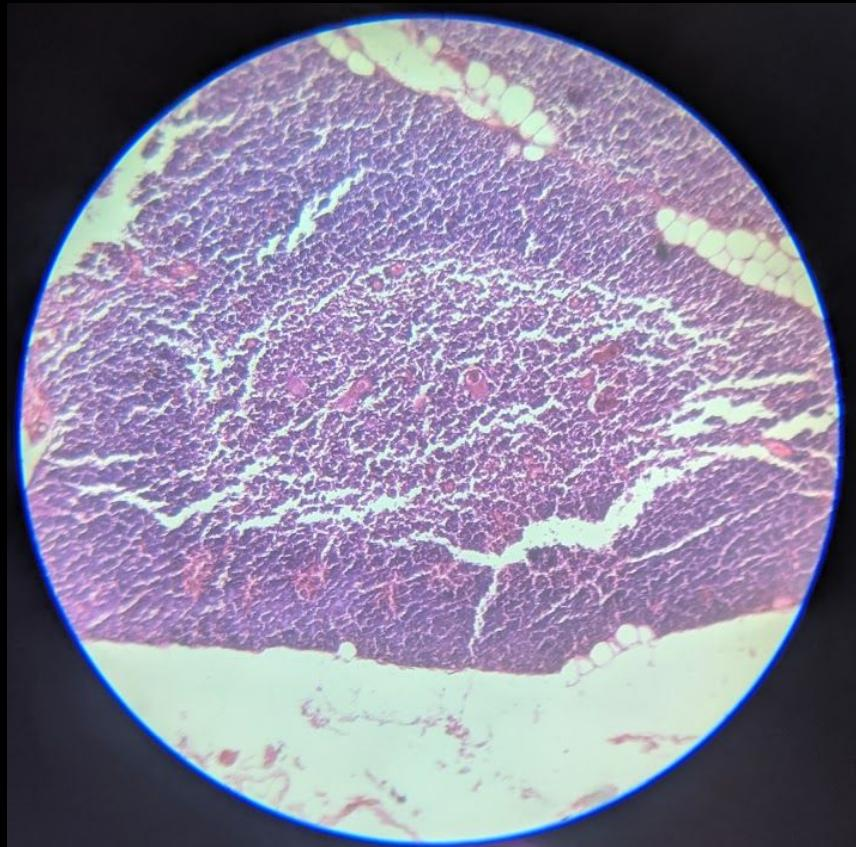

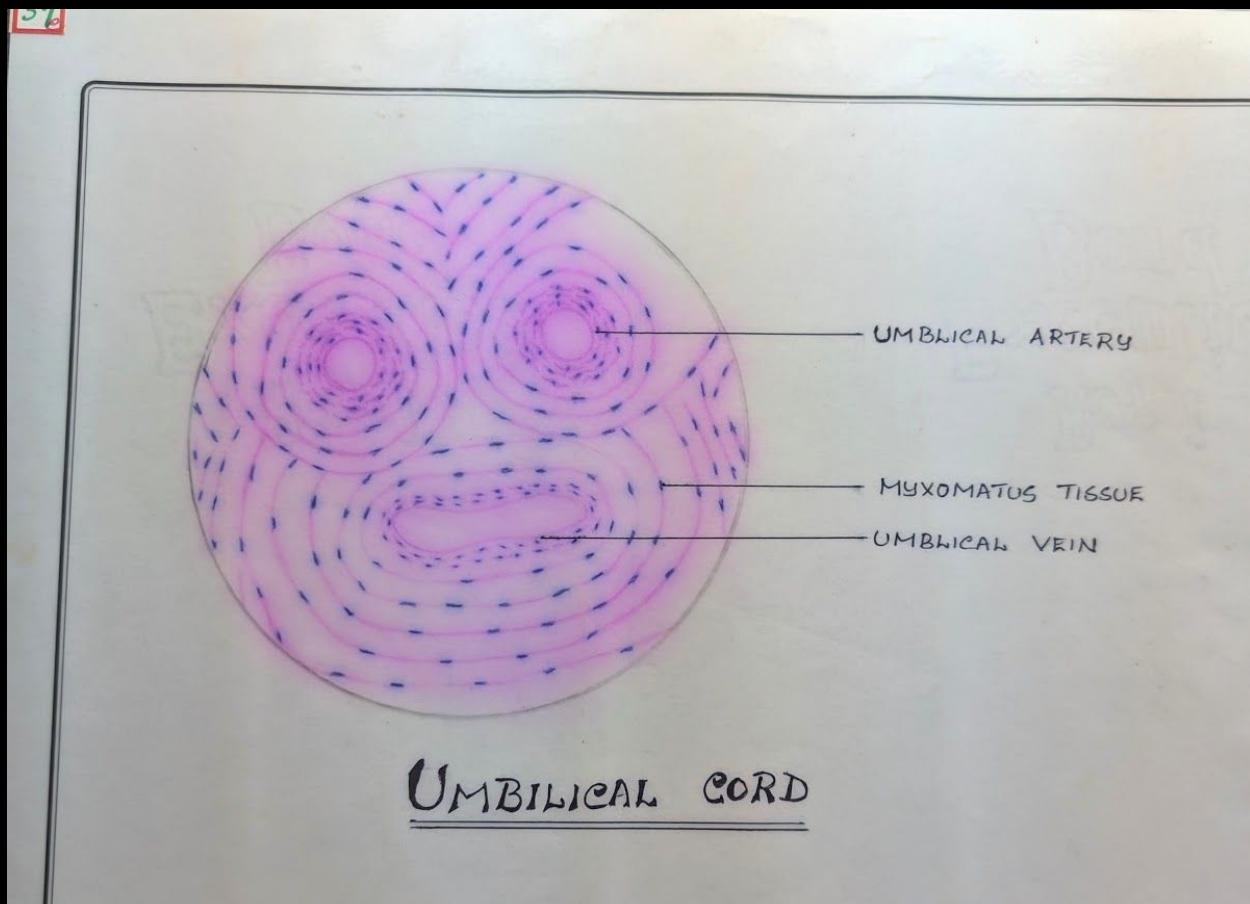

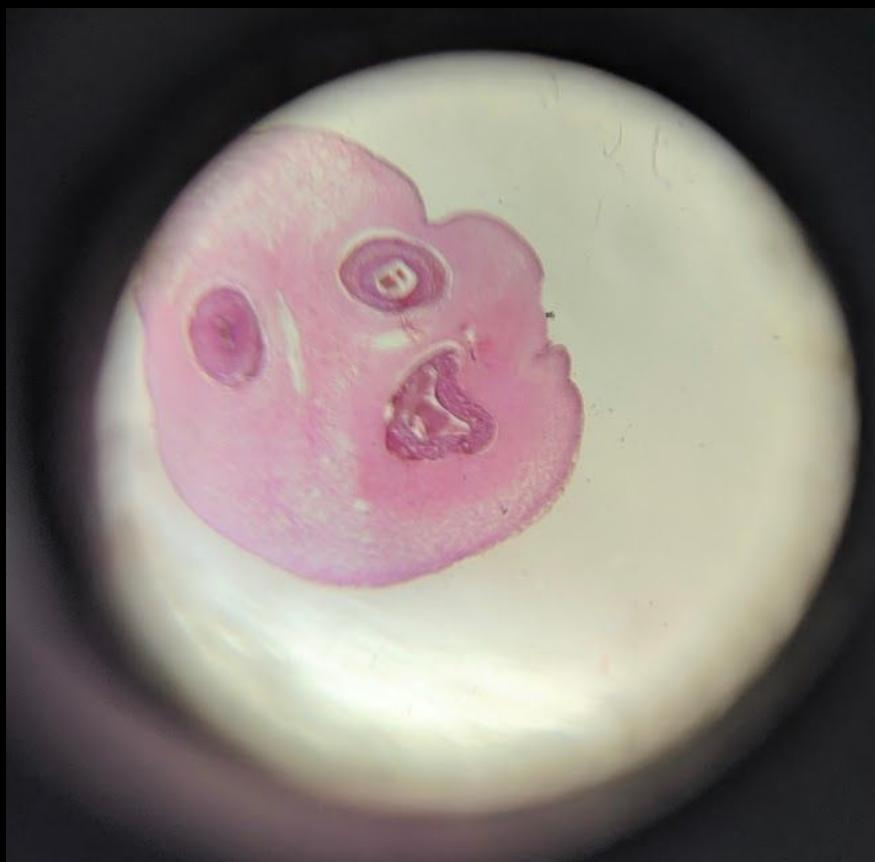

PLATE 112

PLACENTA



Fig. 1. Placenta: Five months' pregnancy (panoramic view).
Stain: hematoxylin-eosin. 10 \times .

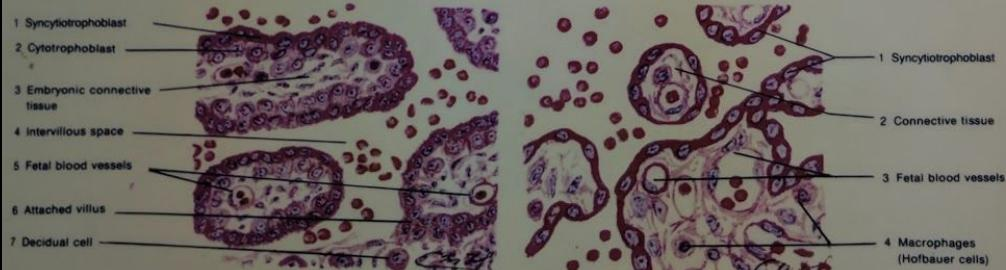

Fig. 2. Chorionic villi
(placenta at five months).
Stain: hematoxylin-eosin. 350 \times .
Fig. 3. Chorionic villi
(placenta at term).
Stain: hematoxylin-eosin. 350 \times .

