

Lung Disease Detection Report

Patient Name: Utkarsh Upase

Age: 17

Gender: male

Contact Number: 9797898722

Date: 2025-04-21 14:11:33

Detection Result: Lung Benign Tissue

Confidence Level: 100%

Detailed Findings:

- Normal lung parenchyma texture
- No suspicious nodules or masses detected
- Clear airway passages visible
- Healthy tissue patterns throughout the scan

Original Image:



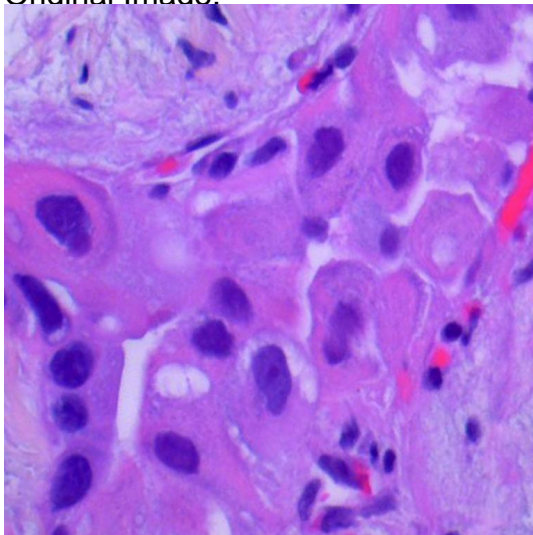

Annotated Image (Occlusion Sensitivity Map):

