

# Lung Disease Detection Report

Patient Name: None

Age: None

Gender: None

Contact Number: None

Date: 2025-04-05 10:08:35

Detection Result: Positive

Confidence Level: 60.69%

Detailed Findings:

- Consolidation present in lower lobes
- Air bronchograms visible
- Pleural effusion detected
- Possible bacterial pneumonia

Original Image:



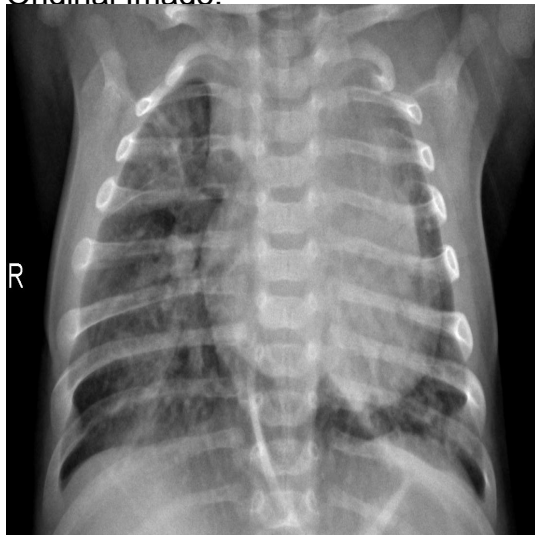

Annotated Image:

